

Original Article

F-18 fluorocholine positron emission tomography–computed tomography in initial staging and recurrence evaluation of prostate carcinoma: A prospective comparative study with diffusion-weighted magnetic resonance imaging and whole-body skeletal scintigraphy

ABSTRACT

Prostate cancer (PCa) is one of the major causes of death due to cancer in men. Conventional imaging modalities such as magnetic resonance imaging (MRI) provide locoregional status, but fall short in identifying distant metastasis. C-11 choline F-18 fluorocholine (F-18 FCH) has been shown to be useful in imaging of PCa. The present prospective study evaluates and compares the role of F-18 FCH positron emission tomography–computed tomography (PET-CT) with locoregional MRI and whole-body bone scintigraphy in PCa patients for initial staging and recurrence evaluation. This study included a total of 50 patients. Tc-99m skeletal scintigraphy, F-18 FCH PET-CT, and diffusion-weighted MRI of the pelvic region were performed within a span of 2–3 weeks of each other, in random order. For the primary site, core biopsy findings of the lesion were considered as gold standard. The kappa test was used to measure agreement between bone scintigraphy, F-18 FCH, and MRI. For comparing Tc-99m bone scintigraphy, F-18 FCH, and MRI, McNemar's test was applied. F-18 FCH PET-CT and MRI were able to detect primary lesion in all initial staging patients. The sensitivity and specificity of F-18 FCH PET-CT versus MRI were found to be 92.8% versus 89.2% and 100 versus 80%, respectively, for the recurrence at the primary site. A total of 55 bony lesions at distant sites were detected on F-18 FCH PET-CT in comparison to 43 bone lesions on whole-body bone scintigraphy. F-18 FCH PET/CT also detected additional lung lesions in 2 patients and abdominal lymph nodes in 12 patients. F-18 FCH PET-CT could detect primary lesions, local metastasis, bone metastasis, and distant metastasis in a single study and is also a useful modality in recurrence evaluation in PCa patients.

Keywords: F-18 fluorocholine, magnetic resonance imaging, positron emission tomography–computed tomography, prostate cancer, prostate-specific antigen, Tc-99m MDP bone scans

INTRODUCTION

Prostate cancer (PCa) is one of the most common and the second leading causes of death due to cancer in men. The incidence is highest in North America, Australia, Northern, and Western Europe and is rising due to the increase in longevity imparted by better therapeutics and standard of care.^[1] The age-adjusted incidence rate in the urban Indian population is about 6–8/100,000.^[2] Genetics and environment, including a fatty diet, appears to play role in PCa incidence.^[3] The risk doubles with a single affected relative and is even higher with multiple affected relatives.^[4] Though generally slow growing in nature, aggressive variation of PCa

RAKHEE VATSA, ROHIT KUMAR, JAYA SHUKLA, NIVEDITA RANA, SHELVIN KUMAR VADI, ANUPAM LAL¹, SHRAWAN KUMAR SINGH², BHAGWANT RAI MITTAL

Departments of Nuclear Medicine, ¹Radiodiagnosis and ²Urology, Post Graduate Institute of Medical Education and Research, Chandigarh, India

Address for correspondence: Dr. Bhagwant Rai Mittal, Department of Nuclear Medicine, Post Graduate Institute of Medical Education and Research, Chandigarh - 160 012, India. E-mail: brmittal@yahoo.com

Submitted: 10-Apr-2020, **Revised:** 30-Jul-2020

Accepted: 26-Sep-2020, **Published:** 12-Feb-2021

This is an open access journal, and articles are distributed under the terms of the Creative Commons Attribution-NonCommercial-ShareAlike 4.0 License, which allows others to remix, tweak, and build upon the work non-commercially, as long as appropriate credit is given and the new creations are licensed under the identical terms.

For reprints contact: WKHLRPMedknow_reprints@wolterskluwer.com

How to cite this article: Vatsa R, Kumar R, Shukla J, Rana N, Vadi SK, Lal A, *et al.* F-18 fluorocholine positron emission tomography–computed tomography in initial staging and recurrence evaluation of prostate carcinoma: A prospective comparative study with diffusion-weighted magnetic resonance imaging and whole-body skeletal scintigraphy. *World J Nucl Med* 2021;20:156-63.

Access this article online**Website:**

www.wjnm.org

DOI:

10.4103/wjnm.WJNM_46_20

Quick Response Code

cases have also been reported. Bones and lymph nodes are the major sites of metastases from PCa.

Serum prostate-specific antigen (PSA) is an established biochemical marker for early diagnosis as well as follow-up of PCa. Bone scintigraphy, computed tomography (CT), magnetic resonance imaging (MRI), ultrasound, and prostate bed biopsy are regularly adopted for localizing the primary tumor and diagnosing the recurrent and metastatic disease. However, conventional imaging modalities such as MRI, giving locoregional anatomical detail, still have inherent limitations in differentiating the postsurgical or radiotherapy (RT) changes from recurrence and fall short in identifying distant metastatic lesions which are common in these patients.

Hybrid functional and structural imaging modalities such as positron emission tomography (PET) have been increasingly used in the diagnosis and follow-up of PCa. F-18 fluorodeoxyglucose (F-18 FDG), being a glucose metabolism marker, has a limited role in PCa due to the relatively low metabolic rate of well differentiated prostate tumors.^[5,6] Alternative radiopharmaceuticals such as C-11 choline (C-11 CCH) and F-18 fluorocholine (F-18 FCH) have also been shown to be useful. Choline is a substrate for the phosphatidylcholine synthesis and a major phospholipid in the cell membranes. Cell membrane biosynthesis is rapid in tumor tissues, and the upregulation of choline kinase activity induced by malignancy results in higher uptake of C-11/F-18 FCH by tumor cells. PET-CT imaging using radiolabeled choline has emerged as a promising method for disease localization in PCa patients with biochemical relapse after primary treatment. The greatest advantage of this method is its capability of assessing the disease recurrence in multiple anatomical sites with higher accuracy than conventional imaging and F-18 FDG PET-CT imaging.^[7-9]

The short half-life of C-11 (20 min) generally precludes late imaging in which the tumor-to-blood ratio is considered optimal for detecting the recurrence. Due to the multifaceted chemistry and short half-life of C-11, the use of C-11 CCH is limited. On the other hand, F-18 FCH is more widely available with a stable biodistribution and a longer half-life (110 min). Moreover, delayed imaging can be performed in order to better differentiate physiological urinary excretion of radiotracer from recurrence. The *in vitro* uptake and phosphorylation of F-18 FCH are similar to those of C-11 CCH and superior to those of other radiopharmaceuticals.^[10] Though new Ga-68-based radiopharmaceuticals including Ga-68 PSMA-11, Ga-68 Bombesin, and Ga-68 RM2 have also been used for imaging of PCa, still F-18 FCH PET-CT is considered an important

diagnostic modality according to the NCCN guideline due to its longer half-life.

This prospective study aimed to evaluate the role of F-18 FCH in initial staging and recurrence evaluation in patients with PCa and to compare it with diffusion-weighted (DW) MRI for locoregional involvement and with whole-body bone scan for bone involvement.

MATERIALS AND METHODS

A total of 50 male patients with histopathologically proven adenocarcinoma of the prostate, having Gleason score ≥ 6 and PSA level >4 ng/mL (>0.04 ng/mL in case of radical prostatectomy earlier), were prospectively included in the study, irrespective of the treatment received earlier. Patients having *in situ* implants (contraindication for MRI) were not included in the study. The study was duly approved by the institutional ethics committee (Ref No: NK/1611/MD/10199-200, dated 3.09.14). Written informed consent was obtained from all the patients included in the study.

Imaging

All the 50 patients underwent whole-body Tc-99m methylene-diphosphonate (Tc-99m MDP) bone scintigraphy, F-18 FCH PET-CT, and DW MRI of the pelvic region within a span of 2-3 week of each other, in random order. No special patient preparation was required prior to Tc-99m MDP bone scan and F-18 FCH PET-CT imaging. F-18 FCH PET-CT whole-body images were acquired from vertex to mid-thigh, 45 min postintravenous (IV) injection of approximately 370 MBq of F-18 FCH, using a hybrid PET-CT scanner (Discovery 710, GE Healthcare Milwaukee, USA). Diagnostic CT was acquired first with oral and IV contrast followed by PET imaging (2 min/bed position). Data obtained from F-18 FCH PET-CT were reconstructed using ordered subset expectation maximization iterative reconstruction algorithm with attenuation correction. Transaxial, sagittal, and coronal images were generated after reconstruction and evaluated qualitatively for positive findings. The images were interpreted for the primary lesion, local involvement, pelvic lymph nodes, abdominal lymph nodes, pelvic bone metastasis, and distant metastasis (distant skeletal and lung metastasis) by two experienced nuclear medicine physicians individually. Whole-body bone scan (head to toe) was acquired 3 h postinjection of approximately 740 MBq of Tc-99m MDP on a dedicated dual-headed gamma camera (Infinia Hawkeye, GE Healthcare, Milwaukee, USA). Within 2 weeks (before or after) of the Tc-99m MDP and F-18 FCH PET-CT scans, DW MRI was performed and T2-weighted (TR, 4030 msonds; TE, 100 msonds, FOV, 200

mm; slice thickness, 3 mm) sequences were acquired on a 3T MRI scanner (GE 750 WR) after IV administration of a low-molecular weight gadolinium contrast (0.1 mmol/kg). The MRI of the pelvis was interpreted by a radiologist blinded to clinical and Tc-99m MDP/F-18 FCH PET-CT findings. The data were interpreted for the primary lesion, recurrence, pelvic lymph nodes, and pelvic bones involvement.

Data analysis

The uptake of F-18 FCH was assessed from a circular region of interest over the entire lesion/lesions and expressed as the maximum standardized uptake value (SUVmax). The data thus obtained were compared with the MRI data in terms of the primary lesion and locoregional lymph nodes and pelvic bone involvement. The bone involvement was also compared with Tc-99m MDP bone scan. Involvement of any extra bony lesion was also ruled out. The data were assessed using the number of extra lesions found in either scan.

Statistical analysis

The statistical analysis was carried out using the Statistical Package for the Social Sciences, version 22.0 for Windows (SPSS Inc., Chicago, IL, USA). Descriptive statistics such as mean and range were used to describe demographics and clinical profile of all patients. For the primary site lesion core biopsy findings were considered as gold standard. Pelvic MRI was compared to the regional F-18 FCH PET-CT findings and Tc-99m MDP bone scan of the pelvic region. The whole-body F-18 FCH PET-CT scan was compared to the whole-body bone scan for any extra lesion found in any of them. Agreement between MRI, FCH, and bone scintigraphy was measured using the kappa test. McNemar's test was applied for comparing MRI, FCH PET-CT, and Tc-99m MDP bone scan. Sensitivity and specificity of F-18 FCH PET-CT and MRI were determined by comparing with histopathology results.

RESULTS

A total of 50 patients with mean age 66.8 ± 6.8 years were enrolled in the study, out of which 17 patients were for initial staging, and 33 patients were for recurrence evaluation (posttreatment with either of hormonal therapy/RT/chemotherapy/orchidectomy/prostatectomy alone or in combination). The mean value of PSA level was 43 ng/ml, ranging from 0.08 to 947 ng/ml. The demographic and clinical characteristics are shown in Table 1.

Comparison of regional fluorocholine positron emission tomography-computed tomography and pelvic magnetic resonance imaging for primary detection/recurrence at primary site evaluation

All the 17 patients studied for initial staging were observed to be positive for primary disease on both F-18 FCH PET-CT

and pelvic MRI. The mean SUVmax of the primary lesion was found to be 5.8 (range 2.1–11.2). The sensitivity of 100% was observed on both F-18 FCH PET-CT and pelvic MRI to detect primary lesion. Since there was no negative patient on both modalities, specificity could not be determined. However, MRI showed a better anatomical assessment of the primary lesion in the prostate gland with respect to local extent of the lesion, capsular involvement, seminal vesicles, and neurovascular involvement in comparison to F-18 FCH PET-CT scan.

In patients with suspected local recurrence, 26/33 versus 25/33 were found to be positive on F-18 FCH and pelvic MRI, respectively [Table 2]. Of these 26 patients with local recurrence on F-18 FCH PET-CT, 10 patients had prostatectomy, 4 patients had taken RT, 3 patients had orchidectomy, 6 patients were on hormonal therapy, and 3 patients had combination therapy (hormonal, RT,

Table 1: Demographics and clinical characteristics of all patients

Characteristics	Initial staging	Restaging
Number of patients (n=50)	17	33
Age (years)		
Mean	67.6	66.3
Range	55-75	51-77
PSA level at the time of MRI/PET/bone scan (ng/ml)		
Mean	16.9	57
Range	4.48-67.7	0.08-947.64
Gleason score at the time of MRI/PET/bone scan		
Median	8	7
Range	6-10	6-9
SUVmax of primary lesion		
Mean	5.8	6.3
Range	2.1-11.2	1.2-16.9

PSA: Prostate-specific antigen, MRI: Magnetic resonance imaging, PET: Positron emission tomography, SUVmax: Maximum standardized uptake value

Table 2: Comparison of F-18 fluorocholine positron emission tomography-computed tomography and diffusion-weighted magnetic resonance imaging with histopathology in patients for initial staging and recurrent disease at primary site

Test	F-18 FCH PET/CT and DW-MRI			
	Initial Staging (n=17)		Recurrence (n=33)	
	PET/CT	DW-MRI	PET/CT	DW-MRI
Positive	17	17	26	26
Negative	0	0	07	7
True positive	17	17	26	25
False positive	0	0	0	1
True negative	0	0	05	4
False negative	0	0	02	3
Sensitivity (%)	100	100	92.85	89.28
Specificity (%)	NA	NA	100	80

FCH: Fluorocholine, DW-MRI: Diffusion-weighted magnetic resonance imaging, PET/CT: Positron emission tomography-computed tomography, NA: Not available

chemotherapy). The mean SUVmax of the suspected lesion was found to be 6.3 (range 1.2–16.9). The sensitivity and specificity were 92.8% versus 89.2% and 100 versus 80% for F-18 FCH PET/CT and MRI, respectively. The positive predictive value (PPV) for recurrent disease in the F-18 FCH PET-CT was found to be 100%, while in pelvic MRI PPV was 96%.

Comparison of pelvic magnetic resonance imaging and regional fluorocholine positron emission tomography-computed tomography for pelvic lymph node metastasis

MRI and F-18 FCH PET-CT were able to detect metastatic pelvic LN in 17 versus 25 patients, respectively. Of these patients, 2 versus 7 patients were for initial staging and 15 versus 18 were with recurrent disease, on MRI and F-18 FCH PET-CT, respectively. The subcentimetric lymph nodes which were not detected on MRI showed increased tracer uptake in F-18 FCH PET-CT scan [Figures 1 and 2]. Good agreement was noticed between these two modalities with kappa value being 0.680. The mean SUVmax of the pelvic LN positive on MRI scan was 5.9 ± 2.5 (range 2.0–9.5), while the mean SUVmax of the LN negative on pelvic MRI was 5.1 ± 2.4 (range 2.2–10). Significant statistical difference ($P = 0.008$) was observed on McNemar’s comparison test in the detection of pelvic LN on F-18 FCH PET-CT and MRI.

In addition, abdominal lymph node metastasis was observed in 12/50 (24%) patients on the whole-body F-18 FCH PET-CT scan. Lung nodules suggesting metastasis were also found in 2/50 (4%) patients. The histopathological examination of these lung nodules came out to be adenocarcinoma metastasis. Table 3 shows the comparative findings and results between three imaging modalities.

Table 3: Comparative evaluation of various lesions in magnetic resonance imaging, F-18 fluorocholine positron emission tomography-computed tomography, and Tc-99m methylene-diphosphonate bone scan

Site of involvement	Number of patients (number of lesions)	
	Initial staging	Recurrence
Pelvic lymph nodes		
MRI	2	15
F-18 FCH PET/CT	7	18
Pelvic bone metastasis		
MRI	1	8
Tc-99m MDP	1	9
F-18 FCH PET/CT	2	9
Other sites of bone metastasis		
Tc-99m MDP	2 (8)	10 (34)
F-18 FCH PET/CT	2 (9)	11 (46)
Additional sites on F-18 FCH		
Abdominal lymph node	2	10
Lung lesion	0	2

FCH: Fluorocholine, MRI: Magnetic resonance imaging, PET/CT: Positron emission tomography-computed tomography, MDP: Methylene-diphosphonate

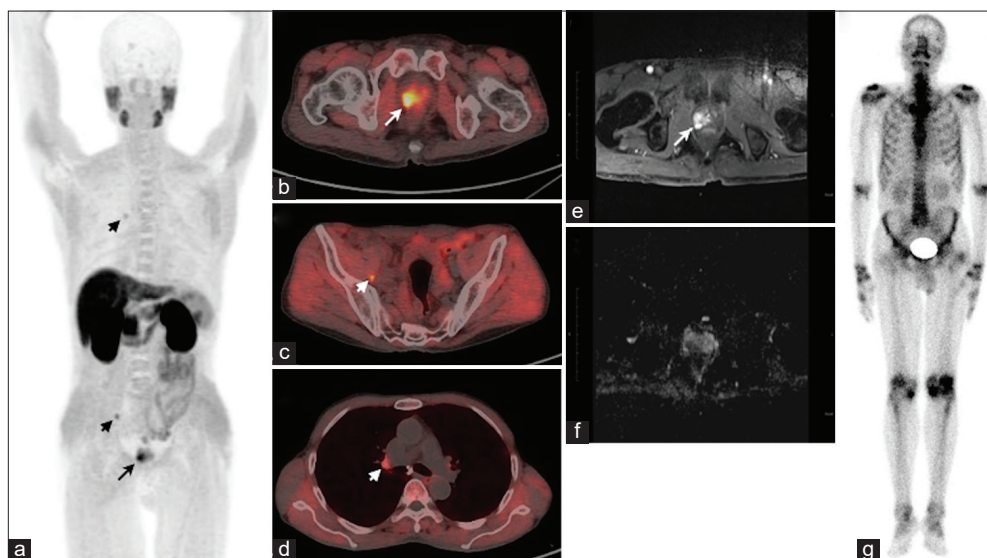

Figure 1: Whole-body F-18 fluorocholine positron emission tomography-computed tomography (a-d), regional magnetic resonance imaging (e and f), and bone scan (g) for initial staging of a 64-year-old man with prostate-specific antigen of 8.16 ng/ml. Maximum intensity projection image (a) shows foci of abnormal uptake in thoracic and pelvic regions. The corresponding fused transaxial positron emission tomography-computed tomography image (b) shows intense radiotracer uptake (maximum standardized uptake value 11.2) in the nodular lesion in right peripheral zone of prostate gland. Moderate F-18 fluorocholine is also noted in right internal iliac and hilar lymph nodes (c and d respectively). CE-magnetic resonance imaging image (e) shows early enhancement focus in the right peripheral zone and diffusion restriction in the same region on DWI-magnetic resonance imaging image (f). Tc-99m methylene-diphosphonate whole-body bone scan (g) does not show any metastasis. The mild focal uptake on MIP image on the right side of the head near midline corresponded to choroid plexus in transaxial images and is physiological uptake. Radical prostatectomy specimen on histological evaluation showed adenocarcinoma in the right lobe while left lobe was free of tumor

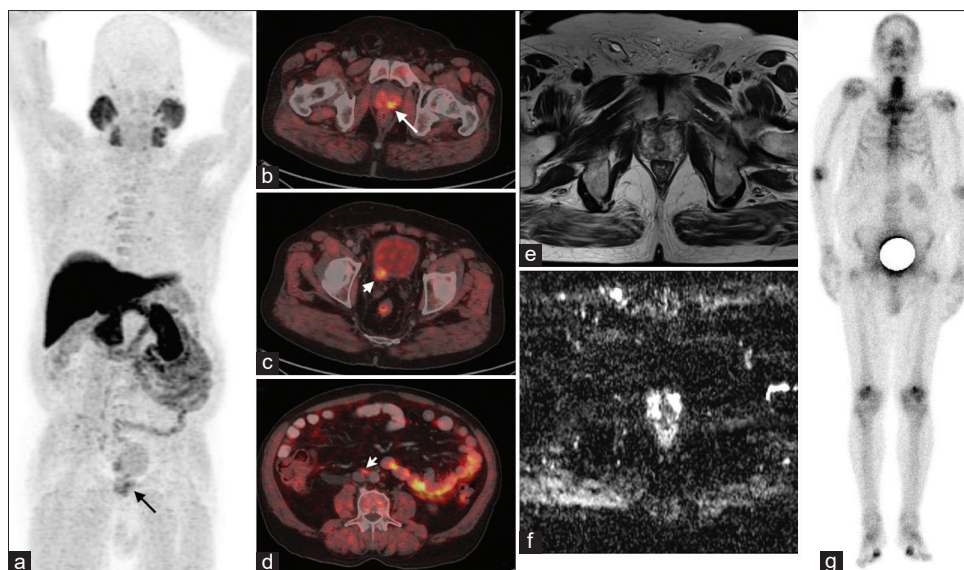

Figure 2: Whole-body F-18 fluorocholine positron emission tomography–computed tomography (a-d), regional magnetic resonance imaging (e and f) and bone scan (g) imaging done for recurrence evaluation, in a 75 years old man on hormonal therapy with rising prostate-specific antigen (30.23 ng/mL). Abnormal radiotracer uptake is seen in abdominal and pelvic regions on MIP image (a) which on fused transaxial positron emission tomography–computed tomography (b) localizes to a lesion in the left peripheral zone at the base of prostate gland (maximum standardized uptake value 7.3) at 5'O position. Intense tracer uptake (maximum standardized uptake value 6.1) is observed in right posterolateral wall of urinary bladder (c). Moderate F-18 fluorocholine uptake is also noted in subcentimetric aortocaval (maximum standardized uptake value 4.2) lymph nodes (d). The mild bilateral uptake in thorax is in hilar lymph nodes and is likely inflammatory in nature. T2-weighted magnetic resonance imaging image (e) show hypointense area in peripheral zone of prostate gland from 4 O' to 8 O' position, which on DWI-magnetic resonance imaging image (f) show mild diffusion restriction. No definite evidence of skeletal evidence was noted in whole-body Tc-99 m methylene-diphosphonate bone scan image (g)

Comparison of pelvic magnetic resonance imaging and pelvic fluorocholine positron emission tomography–computed tomography for bone involvement

A total of 9/50 patients (8 patients with recurrent disease) were found to have pelvic bone metastases on MRI, while F-18 FCH PET-CT was positive for pelvic bone metastases in 11/50 patients (9 with recurrent disease); good agreement was found between these two modalities (kappa value 0.875). The mean SUVmax of the bony lesions which were positive on MRI scan was 9.9 ± 3.7 (range 5.2–15.2). The mean SUVmax of the skeletal lesions which were negative on pelvic MRI was 6.4 ± 2.1 (range 3.4–9.3). Comparison of pelvic skeletal metastasis on MRI and F-18 FCH PET-CT using McNemar's test showed no statistical difference ($P = 0.5$, nonsignificant) between the two modalities for pelvic bone involvement.

Both, Tc-99m MDP bone scan and regional MRI showed concordant lesions for pelvic bone metastasis in 1/17 patients for initial staging versus 8/33 patients in recurrent disease, respectively.

Comparison whole-body Tc-99 m methylene-diphosphonate bone scan and F-18 fluorocholine positron emission tomography–computed tomography for skeletal involvement

Pelvic bone lesions were identified in 10/50 (9 with recurrent disease) versus 11/50 (9 with recurrent disease) patients in

Tc-99m MDP bone scan and F-18 FCH PET-CT, respectively. A representative image is depicted in Figure 3.

Metastasis at other bone sites was detected in 2/17 patients with primary disease on both bone scan and FCH PET-CT. However, 12/33 versus 13/33 patients with recurrence were found to be positive on Tc-99m MDP and F-18 FCH imaging, respectively. Good agreement was observed between these two modalities (kappa value 0.947). The mean SUVmax of the skeletal lesions was 8.4 ± 4.01 (range, 3.2–15.2). A total of 8 concordant lesions were detected in initial staging patients in both modalities. However, one additional lesion was detected on F-18 FCH PET-CT. In case of patients with recurrent disease, 34 concordant lesions were observed in both modalities. F-18 FCH PET-CT was able to detect 12 additional metastatic lesions as compared to bone scan. Furthermore, in 3/33 patients, widespread skeletal metastasis was observed in both imaging modalities. McNemar's test showed no statistical significance difference between two modalities for distant skeletal metastasis ($P = 1.00$, nonsignificant).

DISCUSSION

PCa is the second most common malignancy affecting men in old age. Serum PSA is a screening method for early diagnosis as well as follow-up. Pelvic MRI is the standard

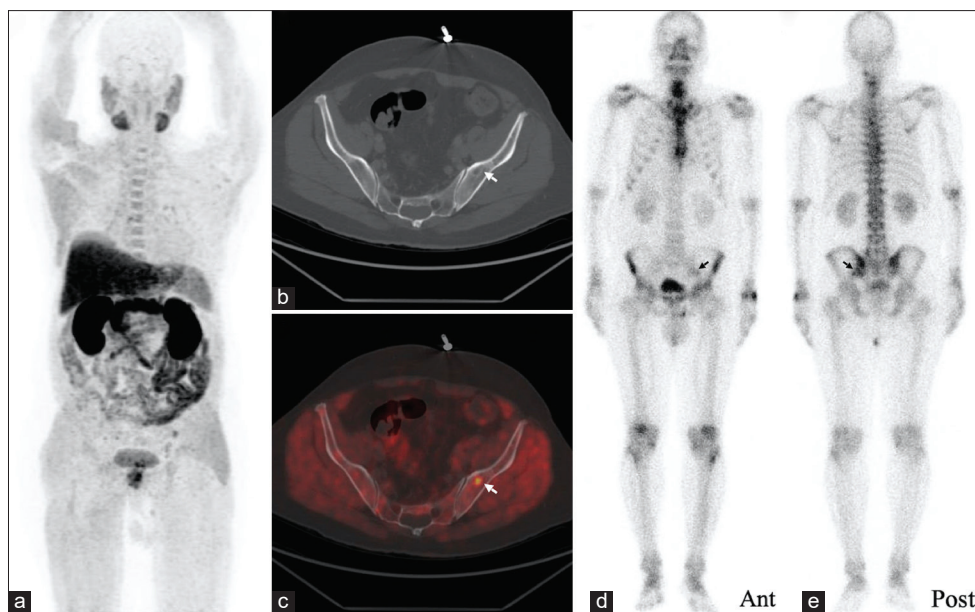

Figure 3: A 58 years old man on hormonal therapy with rising prostate-specific antigen (21.5 ng/mL) underwent whole-body F-18 fluorocholine positron emission tomography-computed tomography (a-c) and Tc-99 m methylene-diphosphonate bone scan (d and e) for recurrence evaluation. Abnormal uptake on the MIP image (a) localizes to tracer avid lesion in left iliac (maximum standardized uptake value 9.3) on transaxial fused computed tomography (b) and positron emission tomography-computed tomography (c) images. Tc-99 m methylene-diphosphonate bone scan (d and e) shows mild focal uptake just lateral to the inferior part of the left sacroiliac joint (arrow), on both anterior and posterior images is likely to be metastatic in nature. Single-photon emission computed tomography/computed tomography for this region was also planned but could not be performed

of care to look for the local extent of the primary tumor, seminal vesicle involvement, neurovascular involvement, and local lymph node metastasis. Tc-99 m MDP whole-body bone scan is also performed to detect bony metastases in advanced PCa. Tumor recurrence is usually evaluated by PSA as its elevation precedes the detectable clinical recurrence. LN staging is crucial for optimal management in patients with PCa. Multiparametric MRI has been described in many studies to be superior to both the modalities in the exact localization of the primary lesion within the prostate gland. Turkbey *et al.* showed that multiparametric MRI improves the performance for detection of primary, local infiltration, and seminal vesicle involvement.^[11]

The diagnosis of a malignant focus in prostate gland is usually done with TRUS-guided biopsy in patients with elevated PSA level. Falsenegative biopsies are common, leading to multiple sittings. Hence, a noninvasive modality which localizes the primary site for taking biopsy is very helpful in limiting the need for multiple biopsies and reducing the false-negative results. The proximity of the urinary bladder and low metabolic activity of PCa makes F-18 FDG PET-CT a disparaging imaging modality for staging or recurrence evaluation of PCa.^[12] The excreted radiotracer in the urinary bladder may mask the primary lesion and local extent of the lesion. Due to these drawbacks of F-18 FDG PET-CT for imaging PCa, other tracers such as C-11 CCH, F-18 FCH, Ga-68 PSMA, and many more are being used.

F-18 FCH PET-CT is very helpful in determining the extent of the primary lesion and the multiplicity of the lesion inside the prostate gland.^[13] The reported sensitivity and specificity for detecting the primary lesion ranges from 64% to 100% and 47%–90%, respectively.^[14–16] In the present study, the sensitivity and specificity for detecting the lesion at primary site in recurrent disease using F-18 FCH PET-CT have been found to be 92.8% and 100%, respectively, which is in good agreement with the literature. A study by Treglia *et al.* revealed superiority of Ga-68 PSMA over F-18 FCH in patients with biochemical recurrent PCa lesions with PSA levels ≤ 1 ng/ml. However, same trend was not observed in patients with PSA levels > 1 ng/ml.^[17]

For lymph node metastasis, the sensitivity of MRI has been reported to be 80%–90%.^[18] However, MRI is not very useful in detecting the subcentimetric lymph nodes having metastatic activity. The reported sensitivity and specificity of F-18 FCH PET-CT imaging is more than 90%.^[19,20] Similar results were observed in our study, F-18 FCH detected 16% more pelvic LN compared to MRI.

Whole-body bone scan with Tc-99 m MDP is still the most common examination for evaluating bone metastases in patients with very high risk, high risk, and unfavorable intermediate risk if lesion is T2 and PSA > 1 ng/ml.^[21] F-18 FCH PET-CT has better sensitivity and specificity because of high spatial resolution and higher target-to-background ratios

of the PET-CT. However, a recent meta-analysis by Zhou *et al.* suggested overall superiority of Ga-68 PSMA over F-18 FCH and Tc-99 m bone scan in the detection of bone lesions in PCa.^[22] In the present study, F-18 FCH PET-CT was observed to detect 16 additional metastatic lesions at distant sites (other than pelvic bone) as compared to Tc-99 m MDP bone scan indicating its superiority over conventional bone scan. Beauregard *et al.* in a similar study of 16 patients reported a higher sensitivity for F-18 FCH PET-CT than conventional imaging modalities (100 vs. 67%) for the detection of bone metastases.^[19]

F-18 FCH PET-CT has been also employed to assess for local recurrence or metastases in PCa in the setting of biochemical recurrence with sensitivities from 42 to 96%.^[23-25] Conventional imaging such as CT, MRI, and the bone scan has different limitations and a low-to-moderate sensitivity.^[24] A recent multicenter comparison study suggested high detection rates of extra prostate fossa lesions with both F-18 FCH and Ga-68 PSMA in patients with rising PSA post radical prostatectomy with negative/equivocal MRI.^[25] In this study, additional abdominal lymph nodes and lung lesions were detected in 24% and 4% of patients, respectively, in F-18 FCH PET-CT. However, no additional improvement in lesion/LN detection was observed in patients with biochemical recurrent PCa, when whole-body MRI was performed along with F-18 FCH/Ga-68 PSMA.^[26] Chondrogiannis *et al.* reported a higher positive detection rate for F-18 FCH PET-CT for restaging.^[27] A meta-analysis by Evangelista *et al.* (study including 19 studies with a total of 1555 patients) for the role of F-18 FCH PET-CT for restaging in PCa recurrence reported a sensitivity of 85.6% and specificity of 92.6%.^[28] Veas *et al.* showed the usefulness of F-18 FCH PET-CT in the evaluation of recurrence in a small population ($n = 22$) of PCa patients who were referred for adjuvant therapy with PSA levels <1 ng/ml with a rate of 55%.^[29] Our result data also showed the supremacy of F-18 FCH PET-CT scan over MRI and Tc-99 m bone scan in detecting pelvic lymph nodes, pelvic bone, and distant metastasis.

CONCLUSION

F-18 FCH PET-CT is a useful modality in recurrence evaluation and initial staging of PCa patients. Another advantage of PET-CT is that in a single study, we can detect primary lesions for TRUS guided biopsy, local metastasis, bone metastasis, and distant metastasis like lung and brain. Although Ga-68 PSMA PET/CT has become the favored modality for imaging PCa, F-18 FCH may be useful at places with in-house cyclotron facility but nonavailability of Ge-68/Ga-68 generators.

Declaration of patient consent

The authors certify that they have obtained all appropriate

patient consent forms. In the form the patient(s) has/have given his/her/their consent for his/her/their images and other clinical information to be reported in the journal. The patients understand that their names and initials will not be published and due efforts will be made to conceal their identity, but anonymity cannot be guaranteed.

Financial support and sponsorship

Nil.

Conflicts of interest

There are no conflicts of interest.

REFERENCES

- Jemal A, Bray F, Center MM, Ferlay J, Ward E, Forman D. Global cancer statistics. *CA Cancer J Clin* 2011;61:69-90.
- Parkin DM, Bray F, Ferlay J, Pisani P. Global cancer statistics, 2002. *CA Cancer J Clin* 2005;55:74-108.
- Bostwick DG, Burke HB, Djakiew D, Euling S, Ho SM, Landolph J, *et al.* Human prostate cancer risk factors. *Cancer* 2004;101:2371-490.
- Bratt O. Hereditary prostate cancer: Clinical aspects. *J Urol* 2002;168:906-13.
- Hofer C, Laubenbacher C, Block T, Breul J, Hartung R, Schwaiger M. Fluorine-18-fluorodeoxyglucose positron emission tomography is useless for the detection of local recurrence after radical prostatectomy. *Eur Urol* 1999;36:31-5.
- Liu JJ, Zafar MB, Lai YH, Segall GM, Terris MK. Fluorodeoxyglucose positron emission tomography studies in diagnosis and staging of clinically organ-confined prostate cancer. *Urology* 2001;57:108-11.
- Rinnab L, Blumstein NM, Mottaghy FM, Hautmann RE, Küfer R, Hohl K, *et al.* 11C-choline positron-emission tomography/computed tomography and transrectal ultrasonography for staging localized prostate cancer. *BJU Int* 2007;99:1421-6.
- Krause BJ, Souvatzoglou M, Tuncel M, Herrmann K, Buck AK, Praus C, *et al.* The detection rate of [11C] choline-PET/CT depends on the serum PSA-value in patients with biochemical recurrence of prostate cancer. *Eur J Nucl Med Mol Imaging* 2008;35:18-23.
- Reske SN, Blumstein NM, Glatting G. [11C] choline PET/CT imaging in occult local relapse of prostate cancer after radical prostatectomy. *Eur J Nucl Med Mol Imaging* 2008;35:9-17.
- Jadvar H. Prostate cancer: PET with 18F-FDG, 18F-or 11C-acetate, and 18F-or 11C-choline. *J Nucl Med* 2011;52:81-9.
- Turkbey B, Xu S, Kruecker J, Locklin J, Pang Y, Bernardo M, *et al.* Documenting the location of prostate biopsies with image fusion. *BJU Int* 2011;107:53-7.
- Morris MJ, Akhurst T, Osman I, Nunez R, Macapinlac H, Siedlecki K, *et al.* Fluorinated deoxyglucose positron emission tomography imaging in progressive metastatic prostate cancer. *Urology* 2002;59:913-8.
- Kwee SA, DeGrado T. Prostate biopsy guided by 18F-fluorocholine PET in men with persistently elevated PSA levels. *Eur J Nucl Med Mol Imaging* 2008;35:1567-9.
- Husarik DB, Miralbell R, Dubs M, John H, Giger OT, Gelet A, *et al.* Evaluation of [(18) F]-choline PET/CT for staging and restaging of prostate cancer. *Eur J Nucl Med Mol Imaging* 2008;35:253-63.
- Kwee SA, Coel MN, Lim J, Ko JP. Prostate cancer localization with 18fluorine fluorocholine positron emission tomography. *J Urol* 2005;173:252-5.
- Igerc I, Kohlfürst S, Gallowitsch HJ, Matschnig S, Kresnik E, Gomez-Segovia I, *et al.* The value of 18F-choline PET/CT in patients with elevated PSA-level and negative prostate needle biopsy

- for localisation of prostate cancer. *Eur J Nucl Med Mol Imaging* 2008;35:976-83.
17. Treglia G, Pereira Mestre R, Ferrari M, Bosetti DG, Pascale M, Oikonomou E, *et al.* Radiolabelled choline versus PSMA PET/CT in prostate cancer restaging: A meta-analysis. *Am J Nucl Med Mol Imaging* 2019;9:127-39.
 18. Hövels AM, Heesakkers RA, Adang EM, Jager GJ, Strum S, Hoogveen YL, *et al.* The diagnostic accuracy of CT and MRI in the staging of pelvic lymph nodes in patients with prostate cancer: A meta-analysis. *Clin Radiol* 2008;63:387-95.
 19. Beaugard JM, Williams SG, Degrado TR, Roselt P, Hicks RJ. Pilot comparison of F-fluorocholine and F-fluorodeoxyglucose PET/CT with conventional imaging in prostate cancer. *J Med Imaging Radiat Oncol* 2010;54:325-32.
 20. Poulsen MH, Bouchelouche K, Gerke O, Petersen H, Svolgaard B, Marcussen N, *et al.* [18F]-fluorocholine positron-emission/computed tomography for lymph node staging of patients with prostate cancer: Preliminary results of a prospective study. *BJU Int* 2010;106:639-43.
 21. Mohler JL, Antonarakis ES, Armstrong AJ, D'Amico AV, Davis BJ, Dorff T, *et al.* Prostate cancer, version 2.2019, NCCN Clinical Practice Guidelines in Oncology. *J Natl Compr Canc Netw* 2019;17:479-505.
 22. Zhou J, Gou Z, Wu R, Yuan Y, Yu G, Zhao Y. Comparison of PSMA-PET/CT, choline-PET/CT, NaF-PET/CT, MRI, and bone scintigraphy in the diagnosis of bone metastases in patients with prostate cancer: A systematic review and meta-analysis. *Skeletal Radiol* 2019;48:1915-24.
 23. Kwee SA, Coel MN, Lim J. Detection of recurrent prostate cancer with 18F-fluorocholine PET/CT in relation to PSA level at the time of imaging. *Ann Nucl Med* 2012;26:501-7.
 24. Chouciri TK, Dreicer R, Paciorek A, Carroll PR, Konety B. A model that predicts the probability of positive imaging in prostate cancer cases with biochemical failure after initial definitive local therapy. *J Urol* 2008;179:906-10.
 25. Emmett L, Metser U, Bauman G, Hicks RJ, Weickhardt A, Davis ID, *et al.* A prospective, multi-site, international comparison of F-18 fluoro-methyl-choline, multi-parametric magnetic resonance and Ga-68 HBED-CC (PSMA-11) in men with high-risk features and biochemical failure after radical prostatectomy: Clinical performance and patient outcomes. *J Nucl Med* 2019;60:794-800.
 26. Metser U, Chua S, Ho B, Punwani S, Johnston E, Pouliot F, *et al.* The contribution of multiparametric pelvic and whole-body MRI to interpretation of 18F-fluoromethylcholine or 68Ga-HBED-CC PSMA-11 PET/CT in patients with biochemical failure after radical prostatectomy. *J Nucl Med* 2019;60:1253-8.
 27. Chondrogiannis S, Marzola MC, Ferretti A, Maffione AM, Rampin L, Grassetto G, *et al.* Role of (1)(8) F-choline PET/CT in suspicion of relapse following definitive radiotherapy for prostate cancer. *Eur J Nucl Med Mol I* 2013;40:1356-64.
 28. Evangelista L, Guttilla A, Zattoni F, Muzzio PC, Zattoni F. Utility of choline positron emission tomography/computed tomography for lymph node involvement identification in intermediate-to high-risk prostate cancer: A systematic literature review and meta-analysis. *Eur Urol* 2013;63:1040-8.
 29. Veas H, Buchegger F, Albrecht S, Khan H, Husarik D, Zaidi H, *et al.* 18F-choline and/or 11C-acetate positron emission tomography: Detection of residual or progressive subclinical disease at very low prostate-specific antigen values (<1 ng/mL) after radical prostatectomy. *BJU Int* 2007;99:1415-20.