

Multiple Thoracic Spinal Lesions Causing Spinal Cord Compression Secondary to Multiple Myeloma in a Patient with Synchronously Diagnosed Renal Cell Carcinoma: Value of Lesional Biopsy!

Sir,

A 68-year-old woman with history of hypertension and hyperlipidemia presented with progressively worsening upper back pain for 4 weeks. She denied any history of fall or trauma. Her physical examination revealed full strength and normal sensation but was notable for increased patellar reflex and positive bilateral Babinski's signs. Computed tomography (CT) of the thoracic spine revealed multiple lytic lesions throughout the thoracic spine including compression fracture at T4 and destruction of the right T7 vertebral body and pedicle [Figure 1]. Magnetic resonance imaging of the thoracic spine again demonstrated the T4 pathological compression fracture and a large, enhancing T7 lesion causing severe spinal canal stenosis with spinal cord compression and obliteration of the right T7–T8 neural foramen. Systemic work-up with CT of the chest, abdomen, and pelvis revealed a solitary 4.7 cm × 4.6 cm × 5.0 cm heterogeneous mass in the upper pole of the left kidney [Figure 1]. The patient subsequently underwent biopsy of the renal mass which demonstrated the presence of renal cell carcinoma (RCC). Based on the results of biopsy from the extraspinal lesion, the spinal lesions were considered to be metastasis from renal primary and she underwent thoracic transpedicular decompression and instrumented fusion. However, the final histopathology from the spinal tumor revealed the presence of multiple myeloma. The patient received standard external beam radiotherapy to the spine and was doing well at her 3-month follow-up.

CT-guided biopsy of a spinal lesion is often recommended as the initial step involvement in management of isolated spinal neoplasms as the treatment often depends on the pathology of the lesion and may range from radiation alone versus *en bloc* resection.^[1] Nevertheless, in patients with known systemic malignancy and synchronously diagnosed spinal lesions, especially if multiple, a diagnosis of spinal metastasis from the systemic cancer is often entertained and treated accordingly. If the interval between development of spinal lesion and initial diagnosis of systemic tumor is long, it is recommended to biopsy the spinal lesion because of higher possibility of it being a different pathology and considering the fact that CT-guided percutaneous biopsy is minimally invasive, safe, and very effective in providing a pathological diagnosis.^[2] The recent understanding of tumor biology and increasing role of stereotactic radiosurgery has altered the treatment paradigm for spinal metastasis allowing treatment of a number of spinal tumors with radiation alone which were once considered radio-



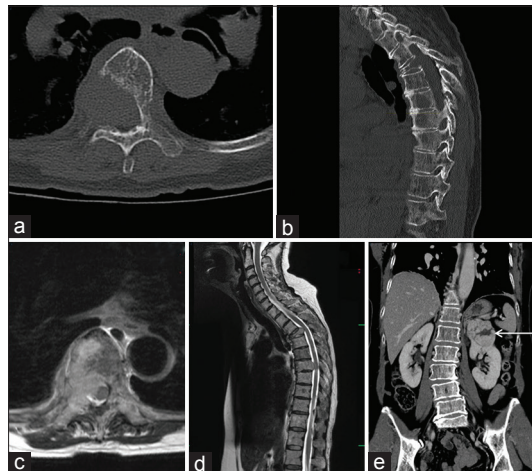

Figure 1: Axial (a) and sagittal (b) reconstruction of computed tomography of the thoracic spine demonstrating destruction of the right T7 vertebral body and pedicle (a) and a T4 compression fracture along with multiple lytic lesions in the thoracic spine (b). Axial T2-weighted magnetic resonance imaging (c) revealing a large, T7 lesion causing severe spinal canal stenosis with spinal cord compression and obliteration of the right T7–T8 neural foramen; sagittal T2-weighted magnetic resonance imaging (d) demonstrating the T4 pathological compression fracture and resultant kyphotic deformity; computed tomography of the chest, abdomen, and pelvis (e) demonstrating a solitary 4.7 cm × 4.6 cm × 5.0 cm heterogeneous mass in the upper pole of the left kidney (white arrow)

resistant.^[3] Henceforth, the importance of obtaining a tissue diagnosis cannot be overemphasized. The patient described here highlights this as there can be simultaneous occurrence of dual pathologies and attributing the spinal lesion as a metastasis based on the presence of a systemic tumor can lead to incorrect diagnosis and treatment. Preoperative diagnosis of multiple myeloma (MM) in the present case could have led to alteration of treatment approach in the case described as MM is exquisitely sensitive to radiation and avoidance of a major spinal surgery with its associated complications.^[3] Even if surgery is performed in patients with radiosensitive tumors, the overall aggressiveness of it is different as compared to radio-resistant pathologies.^[3] In this case, the patient was found to have a new left renal mass along with multiple lytic spinal lesions. Biopsy of the renal mass revealed RCC and the spinal tumors were also diagnosed as RCC metastasis, and obtaining a tissue diagnosis of the vertebral lesions was considered redundant. The patient underwent corpectomy and resection of both the spinal metastases and multilevel instrumentation and stabilization as the lesions were not amenable to radiation treatment due to the presence of high-grade spinal cord compression and radio-resistant pathology which finally was proven to be MM on histopathological

examination.^[3] This case highlights the importance of tissue diagnosis of the spinal lesions even in patients with coexistent synchronously diagnosed systemic cancer.

Financial support and sponsorship

Nil.

Conflicts of interest

Dr. O’Toole is a Consultant for Federal Drug Administration, Globus Medical, Pioneer Surgical & Next Spine and has received royalties from Globus Medical, Pioneer Surgical. None of the other authors have any financial help or conflicts of interest in relation to the subject in discussion.

**Manish Kumar Kasliwal, Lee A. Tan¹,
John E. O’Toole²**

University Hospitals Cleveland Medical Center, ¹Department of Neurosurgery, Case Western Reserve University, Cleveland, OH, ²Department of Neurosurgery, Rush University Medical Center, Chicago, IL, USA

Address for correspondence: Dr. Manish Kumar Kasliwal, Department of Neurosurgery, 11100, Euclid Avenue, Mailstop, HAN 5042, Cleveland, OH 44106, USA.
E-mail: manish.kasliwal@uhhospitals.org

References

1. Lis E, Bilsky MH, Pisinski L, Boland P, Healey JH, O’malley B,

et al. Percutaneous CT-guided biopsy of osseous lesion of the spine in patients with known or suspected malignancy. AJNR Am J Neuroradiol 2004;25:1583-8.

2. Rimondi E, Staals EL, Errani C, Bianchi G, Casadei R, Alberghini M, *et al.* Percutaneous CT-guided biopsy of the spine: Results of 430 biopsies. Eur Spine J 2008;17:975-81.
3. Moussazadeh N, Laufer I, Yamada Y, Bilsky MH. Separation surgery for spinal metastases: Effect of spinal radiosurgery on surgical treatment goals. Cancer Control 2014;21:168-74.

This is an open access journal, and articles are distributed under the terms of the Creative Commons Attribution-NonCommercial-ShareAlike 4.0 License, which allows others to remix, tweak, and build upon the work non-commercially, as long as appropriate credit is given and the new creations are licensed under the identical terms.

Access this article online	
Quick Response Code: 	Website: www.asianjns.org
	DOI: 10.4103/ajns.AJNS_253_16

How to cite this article: Kasliwal MK, Tan LA, O’Toole JE. Multiple thoracic spinal lesions causing spinal cord compression secondary to multiple myeloma in a patient with synchronously diagnosed renal cell carcinoma: Value of lesional biopsy!. Asian J Neurosurg 2018;13:949-50.

© 2018 Asian Journal of Neurosurgery | Published by Wolters Kluwer - Medknow