

## ORIGINAL ARTICLE

# Spinal dysraphism: A challenge continued to be faced by neurosurgeons in developing countries

Amit Agrawal, Sunil Sampley<sup>1</sup>

Department of Neurosurgery, Narayana Medical College Hospital, Chinthareddypalem, Nellore, Andhra Pradesh, <sup>1</sup>Department of Surgery, MM Institute of Medical Sciences and Research, Mullana, Ambala, India

## ABSTRACT

**Objectives:** The incidence of spinal dysraphism has significantly decreased over the last few decades, all over the world; however, still the incidence is much higher in developing countries with poor socioeconomic status.

**Materials and Methods:** The present study includes all patients managed for spinal dysraphism over a period of one year (January 2011-December 2011). Details including demographics, antenatal care history, site and type of lesion, neurological examination, imaging finding, associated congenital anomalies, management offered, and outcome were recorded.

**Results:** A total of 27 children were operated for spinal dysraphism during the study period (17 males and 11 females). Median age was 120 days (age range, 1 day to 6 years). Mothers of 15 children did not seek any regular antenatal checkup and only 13 mothers received folic acid supplementation during pregnancy. Fourteen children were delivered at home and 13 were at hospital. The most common site was lumbosacral region (67.8%). Seven patients had rupture of the sac at the time of presentation, one child had local infection, and four patients had hydrocephalus (requiring shunt before surgical repair). Two patients developed hydrocephalus at follow up, needing shunt surgery. The mean hospital stay was 7 days (range, 5 days to 31 days; median, 10 days).

**Conclusion:** Spinal dysraphism is still a major public health problem in developing countries. Management of patients with spinal dysraphism is complex and needs close coordination between pediatrician, neurologist, neurosurgeon, and rehabilitation experts. A large number of factors influence the outcome.

**Key words:** Meningocele, myelomeningocele, spinal dysraphism

## Introduction

Neural tube defects are among the most common congenital malformations and a major cause of health problems in surviving children, especially in developing countries.<sup>[1-7]</sup> Neural tube defects affect 0.6 per 1,000 live births in the United States (approximately 4,000 NTD-complicated pregnancies annually)<sup>[8]</sup> and 0.5-2 per 1,000 pregnancies worldwide.<sup>[3]</sup> Although the incidence of spinal dysraphism has significantly decreased

over the last few decades, all over the world; however, still the incidence is much higher in developing countries with poor socioeconomic status. Myelomeningocele derives from a failure of the neural tube<sup>[9]</sup> and it is the most common dysraphic malformation and the estimated incidence ranges from about 1-3/1,000 live births<sup>[10]</sup> to approximately 1 in 1,200 to 1,400 births.<sup>[11]</sup> The social and economic impact of this disease is not well documented; however, up to 75% of adult survivors may be dependent on parents or other providers.<sup>[12]</sup>

## Materials and Methods

The present study includes all patients managed for spinal dysraphism over a period of one year (January 2011-December 2011). Clinical details of the patients including demographics, antenatal care history, site and type of lesion, neurological examination, imaging finding, associated congenital anomalies, management offered, and outcome were recorded. All patients were offered surgical excision and repair of the lesion. Ventriculoperitoneal shunt was performed when there was significant hydrocephalus.

### Access this article online

#### Quick Response Code:



#### Website:

www.asianjns.org

#### DOI:

10.4103/1793-5482.136713

### Address for correspondence:

Dr. Amit Agrawal, Department of Neurosurgery, Narayana Medical College Hospital, Chinthareddypalem, Nellore - 524 003, Andhra Pradesh, India. E-mail- dramitagrawal@gmail.com

## Results

A total of 27 patients were operated for spinal dysraphism during one-year period. There were 17 males and 11 females. Median age was 120 days (age range, 1 day to 6 years). Fifteen mothers did not seek regular antenatal checkup and similar number did not receive folic acid supplementation during pregnancy. Fourteen patients underwent home delivery and 13 patients underwent hospital delivery. The most common site was lumbosacral region (67.8%) [Figure 1]. Seven patients had rupture at the time of presentation, one child had local infection, and four patients had hydrocephalus (requiring shunt before surgical repair) [Figure 2]. The mean hospital stay was 7 days (range, 5 days to 31 days; median, 10 days). Five of 7 patients who had rupture of the meningocele sac developed meningitis and succumbed to it [Figure 3]. There was no improvement in neurological function in any of the patients. Fourteen patients remained the same after surgery and 10 patients deteriorated in neurological functions. Of these 10 patients, four patients improved to preoperative neurological status at three-month follow-up. Remaining children were doing well at follow-up with variable amount of neurological deficits.

## Discussion

Neural tube defects can occur anywhere along the neuroaxis from the developing brain to the sacrum.<sup>[13,14]</sup> These can be divided into two main groups affecting cranial (anencephaly and encephalocele) or spinal structures (spina bifida).<sup>[7,13,15]</sup> The incidence of these lesions has significantly decreased all over the world, particularly in developed countries; however, this is not the case in resource-poor developing countries.<sup>[7,16,17]</sup> Neural tube defects are etiologically heterogeneous<sup>[2,18,19]</sup> and the epidemiology of neural tube defects is complex.<sup>[13]</sup> Many risk factors associated with increased risk for neural tube defects have been identified, including folic acid deficiency,<sup>[13]</sup> older or very young mothers,<sup>[13]</sup> modestly increased risk in primiparous,<sup>[11]</sup> previous spontaneous abortions,<sup>[20]</sup> short intervals between pregnancies,<sup>[21]</sup> multiple gestations,<sup>[22-25]</sup> maternal obesity and elevated body mass index,<sup>[26-28]</sup> maternal diabetes,<sup>[20]</sup> lower socioeconomic status,<sup>[13]</sup> tea use in the period before and during the first trimester,<sup>[29]</sup> zinc deficiency, lead, and high levels of organic matter<sup>[30-33]</sup> and drugs (including anti-epileptic medications).<sup>[13]</sup>

Intrauterine diagnosis of neural tube defects involving spine and spinal cord can be made with ultrasound, or suspected by positive screening for maternal serum alpha-fetoprotein. After birth, an obvious lesion or swelling can be seen on the back with a variable amount of the neurological deficits, with or without associated hydrocephalus.<sup>[7]</sup> Management of the children with minimal deficits where there is no involvement of neural structures can be straightforward surgical excision and repair.<sup>[7,16]</sup> The issue whether to manage or not when the child can be grossly handicapped due to neural structures

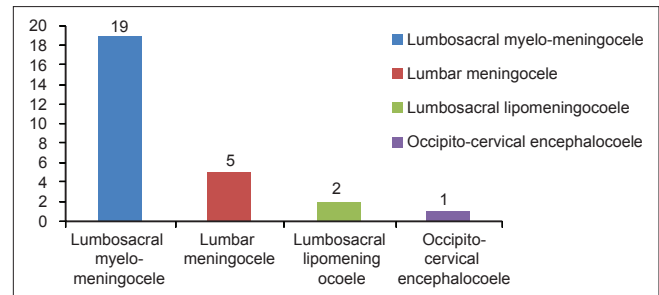

Figure 1: Site of lesion

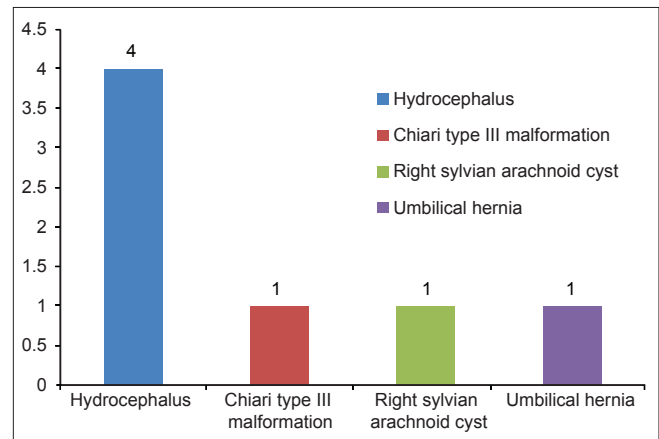

Figure 2: Associated lesions



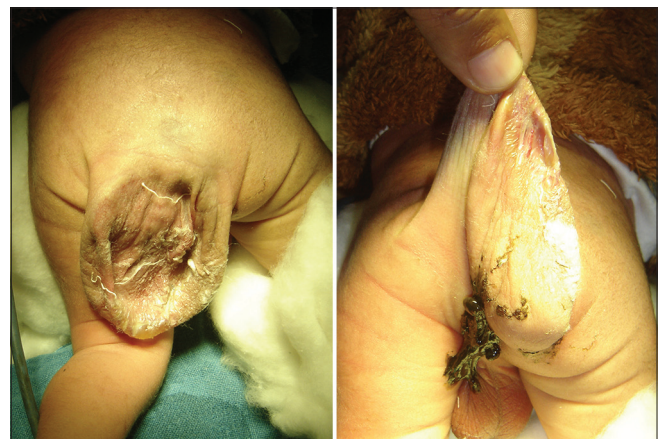

Figure 3: Clinical photograph showing ruptured meningocele sac that was repaired

involvement is greatly debated.<sup>[6,7,16,17,34-38]</sup> Most of the children who survive will have multiple system involvement, severe handicap, and a limited life expectancy.<sup>[3]</sup> Most of the untreated survivors with severe disease were severely or very severely handicapped, or to be in a 'vegetative' state.<sup>[39]</sup> In another study, it was estimated that only one in seven untreated infants would reach school age and only one in 70 would be fit to attend a normal school.<sup>[40]</sup> A policy of nonintervention results in early death of the most severely affected children.<sup>[38]</sup> It has been eloquently and sincerely recommended that life must be saved at all costs and that, however grossly malformed the infant.<sup>[41,42]</sup>

Management of patients with neural tube defects, particularly spinal dysraphism, is complex, and large number of factors influences the outcome.<sup>[7]</sup> The presence of hydrocephalus is an important and independent prognostic factor for cognitive function and insertion of ventriculoperitoneal shunt before the repair of lesion in the same sitting not only can avoid CSF leak and pseudo-meningocele formation, but also reduces the cost of treatment.<sup>[7]</sup> There are many limitations of the present study that need to be addressed, including lack of details regarding objective absence of folic acid deficiency, correlation with maternal age and parity, previous spontaneous abortions, maternal obesity, maternal diabetes, and lower socioeconomic status.

## Conclusion

Spinal dysraphism occurs frequently and represents a significant public health problem in developing countries.<sup>[43]</sup> Although it is compatible with survival, most cases have moderate to severe disabilities, and may be associated with mental retardation.<sup>[15]</sup> Folic acid supplementation during pregnancy has been shown to reduce the incidence and recurrence of many congenital defects including NTDs.<sup>[13,15,33,44-48]</sup> Management of patients with spinal dysraphism is complex and needs close coordination between pediatrician, neurologist, neurosurgeon, and rehabilitation experts. A large number of factors influence the outcome.

## References

1. Suwanwela C. Geographical distribution of fronto-ethmoidal encephalomeningocele. *Br J Prev Soc Med* 1972;26:193-8.
2. Myrianthopoulos NC, Melnick M, Opitz JM, Reynolds JF. Studies in neural tube defects I. Epidemiologic and etiologic aspects. *Am J Med Genet* 2005;26:783-96.
3. Greene ND, Stanier P, Copp AJ. Genetics of human neural tube defects. *Hum Mol Genet* 2009;18:R113-29.
4. Thomas JA, Markovac J, Ganong WF. Anencephaly and other neural tube defects. *Front Neuroendocrinol* 1994;15:197-201.
5. Hunter A. Brain and spinal cord. *Oxford Monogr Med Genet* 2006;52:715.
6. Nash DFE. Meningomyelocele. *Proc R Soc Med* 1963;56:506.
7. Mahapatra A. Spinal dysraphism controversies: AIIMS experiences and contribution. *Indian J Neurosurg* 2012;1:4-8.
8. Nakano KK. Anencephaly: A review. *Dev Med Child Neurol* 1973;15:383-400.
9. Gardner W. Myelomeningocele, the result of rupture of the embryonic neural tube. *Cleve Clin Q* 1960;27:88-100.
10. De Jong T, Boemers T, Schouten A, van Gool J, de Maat-Bleeker F, Bruijnzeel-Koomen C. Peroperative anaphylactic reactions due to latex allergy. *Ned Tijdschr Geneesk* 1993;137:1934-6.
11. Elwood JM, Little J, Elwood JH. Epidemiology and control of neural tube defects. New York: Oxford University Press; 1992.
12. Netto JM, Bastos AN, Figueiredo AA, Pérez LM. Spinal dysraphism: A neurosurgical review for the urologist. *Rev Urol* 2009;11:71-81.
13. Frey L, Hauser WA. Epidemiology of neural tube defects. *Epilepsia* 2003;44:4-13.
14. Pang D. Split cord malformation: Part II: Clinical syndrome. *Neurosurgery* 1992;31:481-500.
15. Toriello HV. Folic acid and neural tube defects. *Genet Med* 2005;7:283-4.
16. Mahapatra AK, Gupta DK. Split cord malformations: A clinical study of 254 patients and a proposal for a new clinical-imaging classification. *J Neurosurg* 2005;103:531-6.
17. Kasliwal MK, Mahapatra AK. Surgery for spinal cord lipomas. *Indian J Pediatr* 2007;74:357-62.
18. Golden JA, Chernoff GF. Intermittent pattern of neural tube closure in two strains of mice. *Teratology* 2005;47:73-80.
19. Van Allen MI, Kalousek DK, Chernoff GF, Juriloff D, Harris M, McGillivray BC, et al. Evidence for multi-site closure of the neural tube in humans. *Am J Med Genet* 2005;47:723-43.
20. Canfield M, Annegers J, Brender J, Cooper S, Greenberg F. Hispanic Origin and Neural Tube Defects in Houston/Harris County, Texas II. Risk Factors. *Am J Epidemiol* 1996;143:12-24.
21. Todoroff K, Shaw GM. Prior spontaneous abortion, prior elective termination, interpregnancy interval, and risk of neural tube defects. *Am J Epidemiol* 2000;151:505-11.
22. Windham GC, Sever LE. Neural tube defects among twin births. *Am J Hum Genet* 1982;34:988-98.
23. Windham G, Bjerkedal T. Malformations in twins and their siblings, Norway, 1967-79. *Acta Genet Med Gemellol (Roma)* 1984;33:87-95.
24. Garabedian BH, Fraser FC. A familial association between twinning and upper-neural tube defects. *Am J Hum Genet* 1994;55:1050-3.
25. Källén B, Cocchi G, Knudsen LB, Castilla EE, Robert E, Daltveit AK, et al. International study of sex ratio and twinning of neural tube defects. *Teratology* 2005;50:322-31.
26. Watkins ML, Scanlon KS, Mulinare J, Khoury MJ. Is maternal obesity a risk factor for anencephaly and spina bifida? *Epidemiology* 1996;7:507-512.
27. Shaw GM, Velie EM, Schaffer D. Risk of neural tube defect-affected pregnancies among obese women. *JAMA* 1996;51:518-9.
28. Hendricks KA, Nuno OM, Suarez L, Larsen R. Effects of hyperinsulinemia and obesity on risk of neural tube defects among Mexican Americans. *Epidemiology* 2001;12:630-5.
29. Correa A, Stolley A, Liu Y. Prenatal tea consumption and risks of anencephaly and spina bifida. *Ann Epidemiol* 2000;10:476-7.
30. Parkinson CE, Tan Jey, Gal I. Vitamin A concentration in amniotic fluid and maternal serum related to neural-tube defects. *BJOG* 1982;89:935-9.
31. Bound JP, Harvey PW, Francis BJ, Awwad F, Gatrell AC. Involvement of deprivation and environmental lead in neural tube defects: A matched case-control study. *Arch Dis Child* 1997;76:107-12.
32. Shaw GM, Todoroff K, Schaffer DM, Selvin S. Periconceptional nutrient intake and risk for neural tube defect-affected pregnancies. *Epidemiology* 1999;10:711-6.
33. Hwang BF, Magnus P, Jaakkola JJ. Risk of specific birth defects in relation to chlorination and the amount of natural organic matter in the water supply. *Am J Epidemiol* 2002;156:374-82.
34. Kasliwal M, Dwarakanath S, Mahapatra A. Cervical meningomyelocele-an institutional experience. *Childs Nerv Syst* 2007;23:1291-3.
35. Agrawal D, Suri A, Mahapatra A, Sharma M. Intramedullary neuroenteric cyst presenting as infantile paraplegia: A case and review. *Pediatr Neurosurg* 2002;37:93-6.
36. Satyarthee G, Mahapatra A. Presacral neuroenteric cyst in an infant. *Pediatr Neurosurg* 2003;39:222-4.
37. Doran PA, Guthkelch A. Studies in spina bifida cystica. I. General survey and reassessment of the problem. *J Neurol Neurosurg Psychiatry* 1961;24:331-45.
38. Stark GD, Drummond M. Results of selective early operation in myelomeningocele. *Arch Dis Child* 1973;48:676-83.
39. Laurence K, Tew B. Natural History of Spina Bifida Cystica and Cranium Bifidum Cysticum Major Central Nervous System Malformations in South Wales, Part IV. *Arch Dis Child* 1971;46:127-38.
40. Natural History of Spina Bifida. *Lancet* 1969;294:34-5.
41. Zachary R. Ethical and social aspects of treatment of spina bifida. *Lancet* 1968;2:274.
42. Nash DF. The Impact of Total Care with Special Reference to Myelodysplasia. *Dev Med Child Neurol* 1970;12:1-11.
43. Finnell RH, Gould A, Spiegelstein O. Pathobiology and genetics of neural tube defects. *Epilepsia* 2003;44:14-23.
44. Prevention of neural tube defects: Results of the Medical Research Council Vitamin Study. MRC Vitamin Study Research Group. *Lancet* 1991;338:131-7.
45. Czeizel AE, Dudas I. Prevention of the first occurrence of neural-tube

- defects by periconceptional vitamin supplementation. *N Engl J Med* 1992;327:1832-5.
46. Czeizel AE, Dobó M, Vargha P. Hungarian cohort-controlled trial of periconceptional multivitamin supplementation shows a reduction in certain congenital abnormalities. *Birth Defects Res A Clin Mol Teratol* 2004;70:853-61.
47. Centers for Disease Control and Prevention (CDC). Folate status in women of childbearing age, by race/ethnicity—United States, 1999-2000. *MMWR Morb Mortal Wkly Rep* 2002;51:808-10.
48. Suarez L, Hendricks KA, Cooper SP, Sweeney AM, Hardy RJ, Larsen RD. Neural tube defects among Mexican Americans living on the US-Mexico border: Effects of folic acid and dietary folate. *Am J Epidemiol* 2000;152:1017-23.

**How to cite this article:** Agrawal A, Sampley S. Spinal dysraphism: A challenge continued to be faced by neurosurgeons in developing countries. *Asian J Neurosurg* 2014;9:68-71.

**Source of Support:** Nil, **Conflict of Interest:** None declared.

#### Announcement

##### Android App



Download  
**Android  
application**

FREE

A free application to browse and search the journal's content is now available for Android based mobiles and devices. The application provides "Table of Contents" of the latest issues, which are stored on the device for future offline browsing. Internet connection is required to access the back issues and search facility. The application is compatible with all the versions of Android. The application can be downloaded from <https://market.android.com/details?id=comm.app.medknow>. For suggestions and comments do write back to us.