

### Balloon Dilation of the Papilla Via a Forward-Viewing Endoscope: an Aid to Therapeutic Endoscopic Retrograde Cholangiopancreatography in Patients with Billroth-II Gastrectomy

Therapeutic endoscopic retrograde cholangiopancreatography (ERCP) in the presence of a Billroth II (B-II) partial gastrectomy is often difficult. We describe here a role for balloon dilation of the papilla in this context.

An 84-year-old man, who had previously undergone B-II gastrectomy, and had obstructive jaundice and common bile duct dilation on ultrasonography, was referred for ERCP. Having visualized the papilla and achieved selective cannulation of the common bile duct via a forward-viewing gastroscop (Olympus Q20), we showed the presence of a single, large, mobile stone. However, we could not cut the sphincter with a "B-II-type" 2.3-mm papillotome, despite apparently correct placement, within safe diathermy settings. We repeated cannulation via a gastroscop with a therapeutic channel (Olympus IT), passed a 10-mm biliary balloon catheter (Olbert catheter system, Meadox-Surgimed, Stenlose, Denmark) over a 0.035-inch guide wire, and dilated the biliary sphincter (Figure 1). This did not allow stone extraction; and we intended to dilate the sphincter further and perform mechanical lithotripsy, but could not, because of patient restlessness and planned a further procedure. After the initial procedure, he had abdominal pain (maximum serum amylase 1566 U/l), which settled without complication within 48 hours with conservative management. A repeat ERCP showed that the stone had passed spontaneously, and no further intervention was needed.



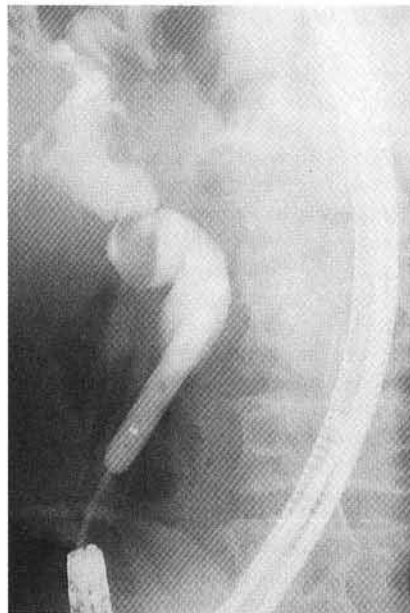

**Figure 1:** A balloon catheter being used to dilate the papilla via a forward-viewing gastroscop.

Balloon dilation of the papilla is a safe, effective technique that reduces the need for sphincterotomy in the management of bile duct stones (1,2). A theoretical advantage is that it may preserve long-term sphincter function in young patients. Despite the availability of dedicated sigmoid loop sphincterotomes, therapeutic ERCP in the B-II setting remains technically difficult and often hazardous, although success has been reported with stent-guided needle-knife sphincterotomy (3). Via the forward-viewing endoscope, balloon dilation (with mechanical lithotripsy if needed) offers obvious advantages over sphincterotomy in the B-II context, which we have not seen described before, and which deserve further study.

*W. Dickey, S. Jacob, K. G. Porter*

Dept. of Medicine, Queen's University of Belfast, Northern  
Ireland, United Kingdom

Dept. of Gastroenterology, Belfast City Hospital, Northern Ireland,  
United Kingdom

#### References

1. MacMathuna P, White P, Clarke E, Lennon J, Crowe J. Endoscopic sphincteroplasty: a novel and safe alternative to papillotomy in the management of bile duct stones. *Gut* 1994; 35: 127-9.
2. Bergman JJGHM, Rauws EAJ, Tytgat GNJ, Huibregtse K. A prospective randomized trial comparing endoscopic sphincterotomy with endoscopic balloon dilation for removal of common bile duct stones: initial report. *Gastrointest Endosc* 1994; 40 (suppl): P99.
3. Meenan J, van Dullemen H, Tytgat GN, Huibregtse K. Endoprosthesis-guided needle-knife biliary sphincterotomy is efficient in cases of Billroth II gastrectomy. *Gastrointest Endosc* 1994; 40 (suppl): P29.

#### Corresponding Author

W. Dickey, M. D.

Dept. of Medicine

Institute of Clinical Science

Grosvenor Road

Belfast BT12 6BJ

United Kingdom

Fax: +44-1504-61 12 18