



# A Study on the Spectrum of Imaging Findings of Post-ERCP-Specific Complications: A Retrospective Descriptive Study

Ruchira Mukherji<sup>1</sup> Manoj Gopinath<sup>1</sup>

<sup>1</sup>Department of Radiodiagnosis & Imaging, Army Hospital Research & Referral, Delhi Cantonment, New Delhi, India

Indian J Radiol Imaging 2024;34:422–434.

Address for correspondence Ruchira Mukherji, MD, Department of Radiodiagnosis & Imaging, Army Hospital Research & Referral, Dhaura Kuan 110010, Delhi Cantonment, New Delhi, India (e-mail: mukherji.ruchira@gmail.com).

## Abstract

**Aim** The aim of this study was to examine the imaging manifestations of post-endoscopic retrograde cholangiopancreatography (ERCP) specific complications by computed tomography to aid in its early and successful diagnosis and timely intervention.

**Method** Forty-one cases of imaging having post-ERCP were complications were retrospectively collected and the spectrum of complications and their key imaging features and methods to improve their detection were analyzed.

**Result** The most common complication detected in computed tomography (CT) post-ERCP was the presence of intra-abdominal collections seen in 21 patients (51.2%). Pancreatitis was seen in 20 of 41 patients (48.7%), while bowel perforation was present in 9 patients (21%). Pleural effusion was present in 8 patients (19.5%), liver abscess in 6 patients (14.6%), cholangitis in 4 patients (9.7%), gallbladder perforation in 4 patients (9.7%), displaced common bile duct stent in 3 patients (7.3%), possibility of main pancreatic duct cannulation in 2 patients (4.8%), vascular injury resulting in right hepatic artery pseudoaneurysm in 1 patient (2.4%), thrombosis of portal vein or its branches in 2 patients (4.8%), superior mesenteric vein thrombosis in 1 patient (2.4%), right hepatic vein thrombosis in 1 patient (2.4%), pulmonary thromboembolism in 2 patients (4.8%), duodenal inflammation in 1 patient (2.4%), bowel ileus in 4 patients (9.6%), and bowel obstruction in 1 patient (2.4%).

**Conclusion** Complications after ERCP can cause significant morbidity and mortality if not diagnosed early and treated appropriately. Familiarity with normal findings post-ERCP and knowledge of the imaging appearance of these complications are vital in the early management of these conditions.

## Keywords

- ▶ Imaging
- ▶ post-ERCP complication
- ▶ retrospective study

## Introduction

Endoscopic retrograde cholangiopancreatography (ERCP) is expansively used to manage several disorders of the biliary

pancreatic system. However, currently there are no data regarding the number of procedures performed or the current rate of complication associated with them in our country. It is estimated that over 411,409 ERCPs were performed

article published online  
February 23, 2024

DOI <https://doi.org/10.1055/s-0044-1779585>.  
ISSN 0971-3026.

© 2024. Indian Radiological Association. All rights reserved.  
This is an open access article published by Thieme under the terms of the Creative Commons Attribution-NonDerivative-NonCommercial-License, permitting copying and reproduction so long as the original work is given appropriate credit. Contents may not be used for commercial purposes, or adapted, remixed, transformed or built upon. (<https://creativecommons.org/licenses/by-nc-nd/4.0/>)  
Thieme Medical and Scientific Publishers Pvt. Ltd., A-12, 2nd Floor, Sector 2, Noida-201301 UP, India

from 2002 to 2013 in the United States.<sup>1</sup> The growing list of ERCP indications includes obstructive jaundice, pancreatic or biliary ductal system pathology, its treatment or tissue sampling, any pancreatitis of unknown cause, biliary stenting for strictures and leakage, endoscopic drainage of pancreatic pseudocysts, and balloon dilation of the duodenal papilla and ductal strictures.<sup>2</sup>

A systematic survey of 21 prospective clinical studies between 1977 and 2006 involving 16,885 subjects reported an overall post-ERCP complication rate of 6.85% with a 0.33% mortality.<sup>3</sup> Acute pancreatitis is the most common complication encountered post-procedure with an incidence rate of 3 to 10%.<sup>4</sup> Other complications include hemorrhage (0.3–2.0%), duodenal perforation (DP; 0.08–0.6%), and cholangitis (0.5–3%).

Uncommon complications such as air embolism, pneumothorax, splenic injury, and bowel perforation have also been recognized.<sup>5–8</sup> Mortality is unusual (0.3–1%) and is mostly associated with surgical procedures.

The utilization trends of ERCP show that the number of procedures performed for therapeutic indications will see a rise.<sup>9</sup> There is an urgent need to recognize and appropriately manage potential complications to reduce morbidity and mortality associated with this procedure. Imaging is indispensable in the early diagnosis of these complications, and it is vital that the radiologist is familiar with the imaging findings and further management implications of these conditions.

While occasional case reports and short case series exist on this subject, there is paucity of literature specifically reviewing the imaging findings of these complications from our country. We thus conducted a retrospective study of the post-ERCP complications to bring out the imaging spectrum of these complications.

## Materials and Methods

The descriptive study was carried out at the department of radiology at a tertiary care referral center. A retrospective analysis of 5 years (2018–2022) of cases of post-ERCP complications diagnosed at our hospital was performed. A search engine of medical terms was used, and a database of all positive cases in the department of the hospital was made. The radiological reports containing both the words “post-ERCP” and a term from a collated list of complications compiled after review of literature such as “pancreatitis” were searched to identify potential cases. After a careful review by two radiologists, 41 patients were identified as post-ERCP cases with complications (exclusively procedure related) according to their clinical and radiological records. Patients with prior complications like bowel obstruction, prior history of pancreatitis, bleeding diathesis, prothrombotic tendencies, or those caused by trauma were excluded from this series because the positive findings were not exclusive to the procedure. All the patients who underwent an ERCP prior to imaging were included in this study.

All the cases were imaged on a 256-slice multidetector scanner (Philips brilliance ICT Philips Medical Systems,

Eindhoven, Netherlands) using a standardized institutional protocol comprising basal noncontrast images and after an intravenous bolus injection of a nonionic iodinated contrast agent (300 mg of iodine/mL with a dose of 1 mL/kg body-weight at a rate of 3–4 mL/s) using different phases depending on the cases. A portal phase with a fixed delay of 70 seconds was obtained in all the patients. Arterial bolus-tracking techniques were performed or added according to clinical suspicion. Nonenhanced computed tomography (CT) was used in identifying hyperattenuating fresh blood or hematoma. Late arterial phase between 25 and 35 seconds was used to demonstrate any vascular injuries defined as active contrast extravasation. In 33 patients, positive oral nonionic water-soluble contrast agent (300 mg of iodine/mL) was given as follows: 30 mL in 1,000 mL of water. In eight patients, no oral contrast could be given due to poor clinical condition of the patient. All the CT scan images were retrospectively evaluated by two radiologists, one with 5 years and another with 15 years of experience in consensus.

## Results

The mean age of the patients was 50.8 years (range: 04–79 years); 26 patients (63.4%) were females and 15 patients (36.5%) were males. The clinical features and results of CT findings are summarized in **Table 1**.

### Clinical Features

Of the 41 patients, abdominal pain was the most common symptom, which was observed in 34 patients (82.9%). The second most common symptom was sudden-onset jaundice, which was seen in eight patients (19.5%). Other common clinical signs observed included abdominal distention, fever, and tachycardia in 7 patients each (17%), dyspnea in 6 patients (14.6%), hypotension in 3 patients (7.3%), bleeding in 2 patients (4.8%), and clinical features of acute respiratory distress syndrome (ARDS) in 1 patient (2.4%).

### Radiological Findings

**Collections:** The most common complication detected in CT post-ERCP was presence of intra-abdominal collections, seen in 21 patients (51.2%). The collections were mostly commonly seen in association with pancreatitis. The most common location of these collections was peripancreatic, which was seen in 13 patients (31.7%). The rest were pericholecystic in three patients (7.3%), perihepatic in three patients (7.3%), and peritoneal in two patients (4.8%). All the collections were hypodense having a density varying from 8 to 32 Hounsfield Units (HU). In one case, there was increase of HU in subsequent phases of study suggestive of contrast extravasation (24–46). However, no point source of contrast extravasation could be identified.

**Pancreatitis:** The next most common complication detected by imaging was pancreatitis, which was seen in 20 of 41 patients (48.7%). The most common type of pancreatitis among these patients was acute interstitial edematous

**Table 1** Clinical and radiological findings of patients included in the study

Case no.	Age/sex	Presentation	CT finding
1	46/F	Abdominal pain	Pancreatitis modified CTSI 6/10, ileus, thrombus in the RHV, collection in head of the pancreas
2	38/M	Abdominal pain	Pancreatitis: modified CTSI 4/10
3	22/F	Abdominal pain, breathlessness, tachycardia	Pancreatitis: modified CTSI 8/10, pulmonary thromboembolism, sealed GB perforation
4	30/F	Abdominal pain, fever, tachycardia	D2 perforation, MPD injury, multiple intrabdominal collections
5	62/F	Jaundice	Displaced ERCP stent
6	69/F	Abdominal pain, abdominal distention	D2 perforation, small bowel obstruction
7	41/F	Jaundice, abdominal pain	GB perforation
8	51/M	Abdominal pain, fever	Pancreatitis: CTSI 8/10, liver abscess
9	67/F	Abdominal pain	Liver abscess, intrabdominal collection
10	79/M	Jaundice, fever, abdominal pain	Cholangitis, thrombus in RPV
11	66/M	Abdominal pain, fever, ARDS	Pancreatitis: CTSI 8/10, air foci in collection
12	48/F	Jaundice	Duodenitis
13	58/F	Abdominal pain	Sealed GB perforation
14	66/M	Abdominal pain	Pancreatitis: CTSI 6/10
15	51/M	Fever, tachycardia, Abdominal pain, distention	Pancreatitis: CTSI 10/10, liver abscess, intra-abdominal collection
16	66/M	Abdominal pain, abdominal distention	Acute pancreatitis: CTSI 6/10
17	60/F	Abdominal pain, breathlessness, fever	Consolidation and pleural effusion bilateral, ileus
18	66/M	Abdominal pain, abdominal distention	Acute pancreatitis: CTSI 4/10
19	47/F	Abdominal pain, abdominal distention, fever	Multiple cholangitic abscesses, subcapsular collection, thrombus in MPV, RPV, and LPV
20	53/F	Jaundice	Acute cholangitis
21	54/F	Abdominal pain, tachycardia	Hepatic abscesses with possible pleural communication
22	75/M	Hypotension, bleeding	Displaced CBD stent, acute pancreatitis: CTSI 4/10
23	60/M	Jaundice	Acute cholangitis, acute pancreatitis: CTSI 6/10
24	76/F	Abdominal pain	Acute pancreatitis 2/10
25	65/F	Abdominal pain	Duodenal perforation
26	51/F	Abdominal pain, abdominal distention	Bowel perforation, thrombus SMV
27	61/M	Abdominal pain	Acute pancreatitis CTSI 4/10
28	50/F	Fever, abdominal pain	Acute pancreatitis: CTSI 8/10, contained duodenal perforation, acute cholangitis, cholangitic abscesses
29	25/F	Abdominal pain	Acute pancreatitis: CTSI 4/10
30	62/F	Abdominal pain	Groove pancreatitis: CTSI 6/10
31	65/F	Abdominal pain	Acute pancreatitis: CTSI 4/10
32	32/F	Dyspnea, tachycardia	PTE

**Table 1** (Continued)

Case no.	Age/sex	Presentation	CT finding
33	42/F	Abdominal pain, vomiting	Duodenal perforation
34	33/F	Jaundice	Displaced stent
35	25/F	Hypotension, abdominal pain	Sealed duodenal perforation
36	37/F	Abdominal pain	Colonic perforation
37	37/F	Abdominal pain	Acute pancreatitis: CTSI 6/10
38	49/F	Abdominal pain	Acute pancreatitis: CTSI 8/10
39	35/M	Abdominal pain, jaundice	GB perforation
40	4/M	Suspicion of perforation during procedure	Gross intraperitoneal, retroperitoneal and subcutaneous air—perforation
41	72/M	Hypotension, fall in Hb	Pseudoaneurysm in RHA

Abbreviations: ARDS, acute respiratory distress syndrome; CBD, common bile duct; CTSI, computed tomography severity index; ERCP, endoscopic retrograde cholangiopancreatography; GB, gallbladder; LPV, left portal vein; MPD, main pancreatic duct; PTE, pulmonary thromboembolism; RHA, right hepatic artery; RHV, right hepatic vein; RPV, right portal vein; SMV, superior mesenteric vein.

pancreatitis (IEP), seen in 13 patients (31.7%). The average modified computed tomography severity index (M-CTSI) score in these subsets of patients was 4.7. Acute necrotizing pancreatitis (NP) was seen in seven patients (17%). The average M-CTSI score was 8.

**Bowel perforation:** The radiological impression of perforation was given in nine patients. The most common finding was that of paraduodenal collection, which was seen in eight patients, followed by free or loculated air loculi in either paraduodenal, peritoneal, or retroperitoneal location. Active contrast extravasation was not seen in any patient. Only one patient showed a paraduodenal collection, which increased in HU on subsequent phases of study. Duodenal site perforation was the most likely impression given in eight patients.

**Pleural effusion:** It was present in eight patients (19.5%). It was bilateral in 50% of the patients and right sided in three patients.

**Infections:** Liver abscess was detected in six patients (14.6%). The segments involved varied involving both lobes of the liver including the caudate lobe and segments 2, 3, and 6 to 8. The most common associated imaging finding seen in all cases was intrahepatic biliary dilatation. Cholangitis was present in four patients (9.7%).

**Procedure related:** Gallbladder (GB) perforation was present four patients (9.7%), displaced common bile duct (CBD) stent was seen in three patients (7.3%), and possibility of main pancreatic duct (MPD) cannulation was given in two patients. Vascular injury resulting in right hepatic artery pseudoaneurysm was seen in one patient (2.4%).

**Others:** Thrombosis of the portal vein or its branches was seen in two patients (4.8%), superior mesenteric vein thrombosis was seen in one patient (2.4%), and right hepatic vein thrombosis was seen in one patient (2.4%). Pulmonary thromboembolism was present in 2 patients (4.8%), duodenal inflammation in one patient (2.4%),

bowel ileus in 4 patients (9.6%), and bowel obstruction in 1 patient (2.4%).

## Discussion

### General Concept: Clinical Indications for Imaging, Role of CT, and Normal Imaging Findings Post-ERCP

A combination of symptoms, clinical signs, intraoperative procedural findings, and laboratory results often states the requirement for imaging. A difficult or precut sphincterotomy, multiple cannulation attempts, suspected DP during stenting, abrupt onset of post-procedural abdominal pain, abdominal distension, fever, unexplained and persisting tachycardia, significant hypotension, elevated leukocyte count, raised acute phase reactants, increase in serum lipase or amylase, and decreasing hemoglobin are some of the factors that form the clinical indications for imaging.<sup>10</sup> In the acute setting, contrast-enhanced CT (CECT) is the imaging modality of choice for evaluation of complications in the post-ERCP setting.<sup>11</sup> At our center, we recommend a multiphase CT protocol that includes a nonenhanced scan followed by scans in the late arterial (25–30 seconds) and portal venous phases (60–70 seconds) scans after ingestion of oral contrast. Nonenhanced CT is useful for identification of stent locations and visualization of hyperattenuating collections of fresh blood. The late arterial phase reveals any vascular injuries in the form of active contrast extravasation and pseudoaneurysms. Extravasation of oral contrast from the bowel lumen is helpful in identifying the site of DP.

Some of the normal imaging findings post-ERCP includes the presence of intra- and extrahepatic pneumobilia, as shown in ►**Fig. 1**, which should not be confused for any pathology. Pneumobilia may even persist for months in case of sphincterotomy or stent placement. Retained contrast in the biliary system may be seen on imaging immediately following ERCP having a characteristic striated appearance,<sup>12</sup>



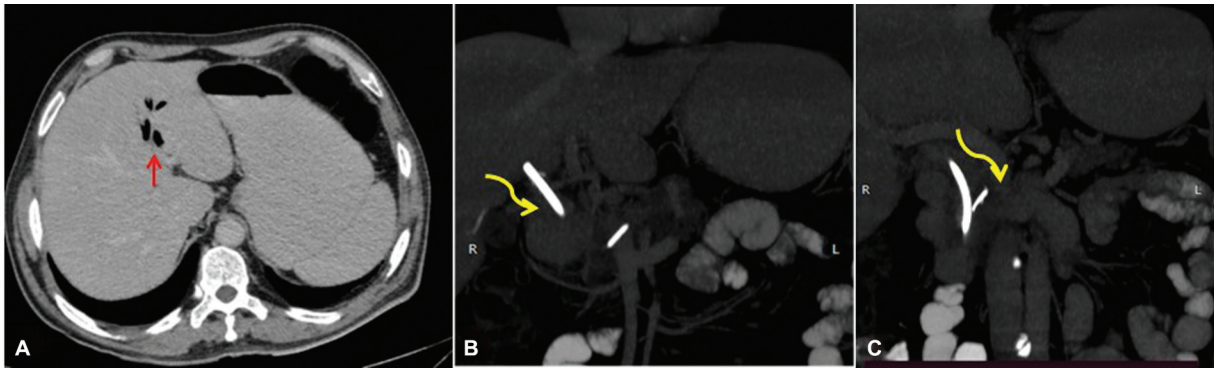

**Fig. 1** A 25-year-old male patient 1 day after endoscopic retrograde cholangiopancreatography (ERCP). (A) Noncontrast computed tomography (NCCT) axial image showing pneumobilia (*arrow*) and (B) contrast-enhanced computed tomography (CECT) and (C) maximum intensity projection (MIP) images show stents in the bile duct and the main pancreatic duct (MPD; *curved arrow*). Normal appearance post-ERCP.

as shown in ►**Fig. 1**. Post-ERCP acute duodenitis may be visible as edematous wall thickening and is a reversible condition.

### Pancreatitis

Patients usually present within a few hours with severe epigastric pain, often radiating to the back, nausea, and mild fever with raised pancreatic enzyme levels.<sup>13</sup> Pancreatitis is diagnosed if two of the following three criteria are present: epigastric pain consistent with acute pancreatitis, raised serum amylase or lipase levels more than three times the normal limit, and (or) typical imaging findings.<sup>14</sup> The incidence of PEP (post-ERCP pancreatitis) ranges from 3 to 10% in several studies.<sup>4,11,15</sup> In our study, the percentage of patients among those sent for imaging and who were diagnosed to have PEP based on imaging findings was 48.7.

Revised Atlanta classification does not recommend early imaging in acute pancreatitis; in cases of PEP, imaging (<24–48 hours) may be necessary to exclude other complications having similar manifestations (especially DP).<sup>15</sup> The type of PEP may be IEP or NP. Due to early imaging, most patients have subtle findings. In IEP, the pancreas is bulky and homogeneously enhanced with peripancreatic fat stranding and fluid collections (►**Fig. 2**).<sup>16</sup> In NP, there is necrosis of the

pancreatic parenchyma or peripancreatic tissue, which is seen as a hypoenhancing area. They may form nonencapsulated liquefied areas (acute necrotic collections), which may later (usually after 4 weeks) become organized and encapsulated to form walled-off necrosis (►**Fig. 3**). Early scans, done in the setting of PEP, can underestimate the severity of pancreatitis and often underdiagnose necrosis.<sup>17</sup> Hence, a repeat CT is often required at a later time frame.

M-CTSI may be used to grade the severity of acute pancreatitis.<sup>18</sup> In a large single-center study conducted by Woods et al, PEP was graded as mild ( $\leq 2$  points) in 53.6%, moderate (4–6 points) in 42.8%, and severe ( $\geq 8$  points) in 3.6% of cases.<sup>19</sup> In our study, 65% of the cases were of acute IEP and the rest were NP. The severity of PEP was graded as mild ( $\leq 2$  points) in 5%, moderate (4–6 points) in 65%, and severe ( $\geq 8$  points) in 30% of cases. This difference may be explained as probably only moderate to severe cases are usually sent for imaging. All mild cases who self-recover may not undergo any imaging.

### Bowel Perforation

Bowel perforation is rare, with an incidence of approximately 0.08 to 0.6%, but it is one of the most fatal complications with a mortality rate of 9 to 18%.<sup>20</sup> Stapfer et al<sup>7</sup> created a



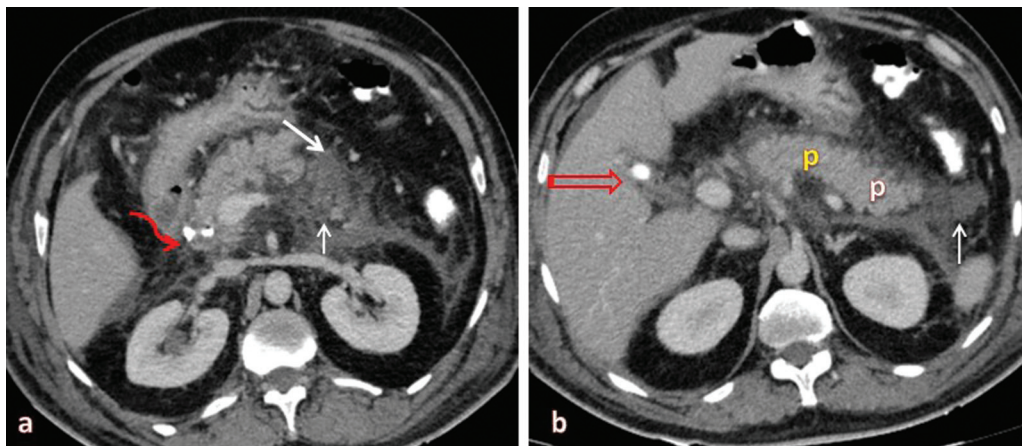

**Fig. 2** A 66-year-old male patient presenting with epigastric pain 1 day after endoscopic retrograde cholangiopancreatography (ERCP). (a,b) Contrast-enhanced computed tomography (CECT) axial images show bulky pancreas (p) with fat stranding and fluid in the peripancreatic regions (*straight white arrows*). The stent is seen in the bile duct (*curved arrow*) and a calculus in the gallbladder (*hollow arrow*).



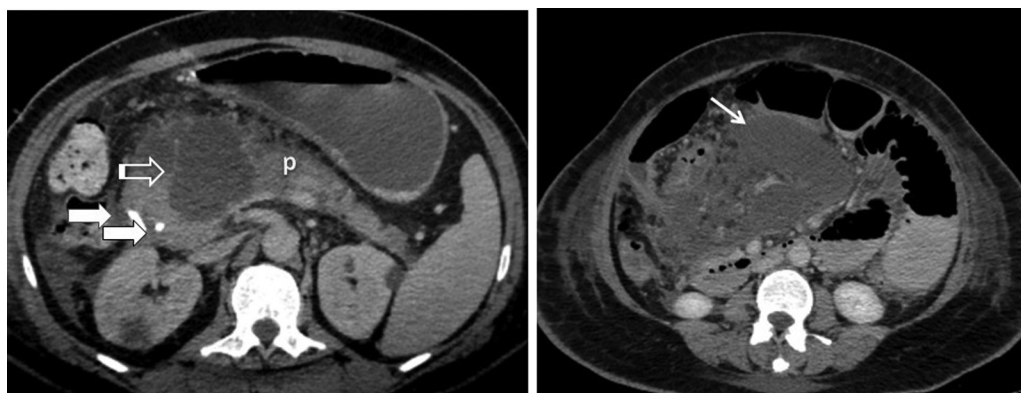

**Fig. 3** A 66-year-old male patient presenting with diffuse abdominal pain and fever 3 days after endoscopic retrograde cholangiopancreatography (ERCP). Axial contrast-enhanced computed tomography (CT) scan shows focal necrosis (*hollow white arrow*) of the pancreas (p) with inflammation in the peripancreatic region and fluid collections in the mesentery (*straight white arrow*). The stent seen in the bile duct and the duodenum (*thick white arrows*).

classification system for DPs to predict the need for surgery, based on mechanism, anatomical location, and descending order of severity. Type I perforations include duodenoscope-induced perforations of the medial or lateral duodenal wall. Type II perforations were those seen in the periampullary region of the D2 segment duodenal wall by sphincterotomy or papillotomy of the bile duct or pancreas. Type III perforation involves injury to the bile or pancreatic ducts. Type IV perforation is a minor retroperitoneal insignificant perforation due to excessive endoscopic insufflations only indicated by the presence of retroperitoneal air.<sup>7</sup> Risk factors include repeated dilatation of CBD, stricture dilatation, sphincter of Oddi dysfunction, presence of paraduodenal diverticula, and previous surgery.<sup>10</sup> DP after ERCP often mimics PEP, and delayed diagnosis can be fatal. Therefore, a lower threshold for imaging is required.

CT scan with a water-soluble oral contrast agent has the highest sensitivity to assess the presence of perforation.<sup>21</sup> The presence of extraluminal air is a hallmark of imaging of DP. Air may be present in the duodenal wall, retroperitoneum, or intraperitoneal compartment (**Fig. 4**). Air may be present normally for 24 hours post-procedure due to insufflation or accidental direction of the catheter tip into the submucosa of the duodenum.<sup>7</sup> The imaging findings should be interpreted with the clinical features of the case in mind. In type II DP, free air usually collects behind the head of the pancreas and duodenum. It may also be found around the inferior vena cava and in the right perinephric and anterior pararenal space (**Fig. 5**). Rarely, air may spread around the portal vein and splanchnic vessels, sometimes across the midline and into the posterior mediastinum. Volume of air detected has no correlation with patient outcome nor does it indicate the need for surgery as it depends upon the amount insufflated during the procedure.<sup>22,23</sup>

The second most sensitive imaging finding for perforation was fluid collections adjacent to bowel loops. Delayed imaging of these collections may show progressive increase in HU values even if the actual site of perforation could not be identified on scans (**Fig. 6**). A large perforation may result in the formation of intra- or retroperitoneal collections that

are often bilious and may be infected (**Fig. 7**). The most specific but least sensitive imaging sign is oral extraluminal contrast extravasation, and it was not seen in any of our positive cases. This is probably because small perforations usually seal off by themselves.

## Infections

### Cholangitis

Cholangitis is seen in 0.5 to 3% of patients following ERCP.<sup>24,25</sup> Classic clinical presentation includes fever, jaundice, and abdominal pain (Charcot's triad).<sup>11</sup> In the presence of systemic sepsis, additional symptoms of hypotension and altered mental status (Reynold's pentad) may develop. The primary role of imaging in a case of clinically suspected cholangitis is to identify the etiology. Ultrasound is the first modality useful for identifying intrahepatic biliary dilatation and biliary abscesses. Subsequent CT or magnetic resonance (MR) imaging may demonstrate nonspecific findings such as thickened enhancing bile duct walls (**Fig. 8**), enlarged hyperenhancing bulging papilla, and periportal T2 hyperintensity and (or) diffusion restriction in addition to biliary dilatation.<sup>26,27</sup> Liver parenchyma may show inhomogeneous enhancement or (and) parenchymal cholangitic abscesses (**Fig. 9**).

### Cholecystitis

Acute cholecystitis is thought to occur due to the contamination of the GB by contaminated iodinated contrast in the setting of obstruction of the cystic duct or GB dyskinesia.<sup>11</sup> A recent study by Cao et al<sup>28</sup> found a previous history of acute pancreatitis or chronic cholecystitis, metallic stent placement into the biliary duct, and an elevated leucocyte counts before ERCP as added risk factors.

Clinical presentation may be similar to cholangitis, and imaging is necessary to make the correct diagnosis. Cross-sectional imaging may show a distended GB with thickened wall showing abnormal wall enhancement and pericholecystic fluid.<sup>29</sup> Nontreated advanced cases may lead to GB perforation (**Fig. 10**).



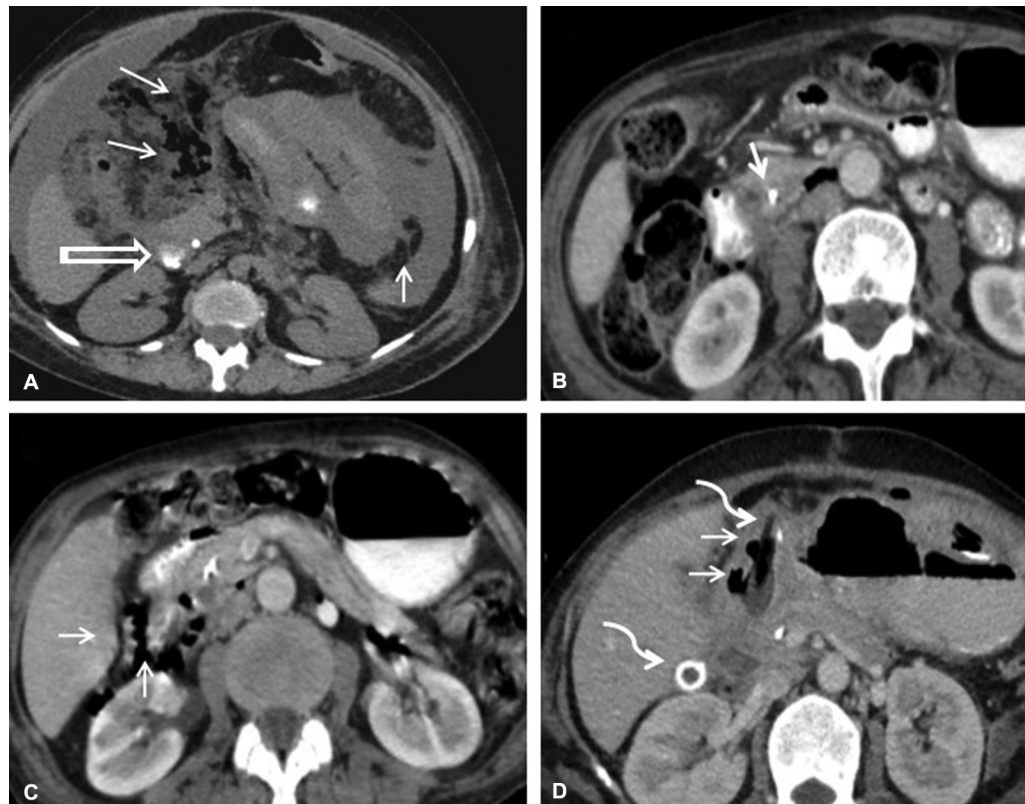

**Fig. 4** (A) Axial noncontrast computed tomography (CT) scan of a 65-year-old female patient post endoscopic retrograde cholangiopancreatography (ERCP) shows multiple air loculi in the mesentery with fat stranding and fluid collections (*straight white arrows*). Common bile duct (CBD) stent is seen in situ with oral contrast in the duodenum (*hollow white arrow*). (B,C) Axial contrast CT scan of a 51-year-old woman presenting with abdominal pain during ERCP shows air in the retroperitoneum, around the right kidney, and the inferior vena cava (*straight white arrows*). (D) Axial contrast-enhanced CT (CECT) image of a 22-year-old man post-ERCP shows air in the duodenal wall (*straight white arrow*). Duodenostomy tube in situ (*curved white arrows*).

#### Duodenscope Related

The most common infections seen post-ERCP procedure are those related to duodenscope due to inadequate sterilization especially of its unique elevator mechanism that helps orient its accessories in the endoscopic field of view, dam-

aged parts, and presence of contaminated automated endoscope reprocessor (AER).

Other infections include hepatic abscesses and pseudocyst or Walled Off Necrosis (WON) infection (→ **Fig. 11**) seen as hypoattenuating collections with peripheral wall enhancement.



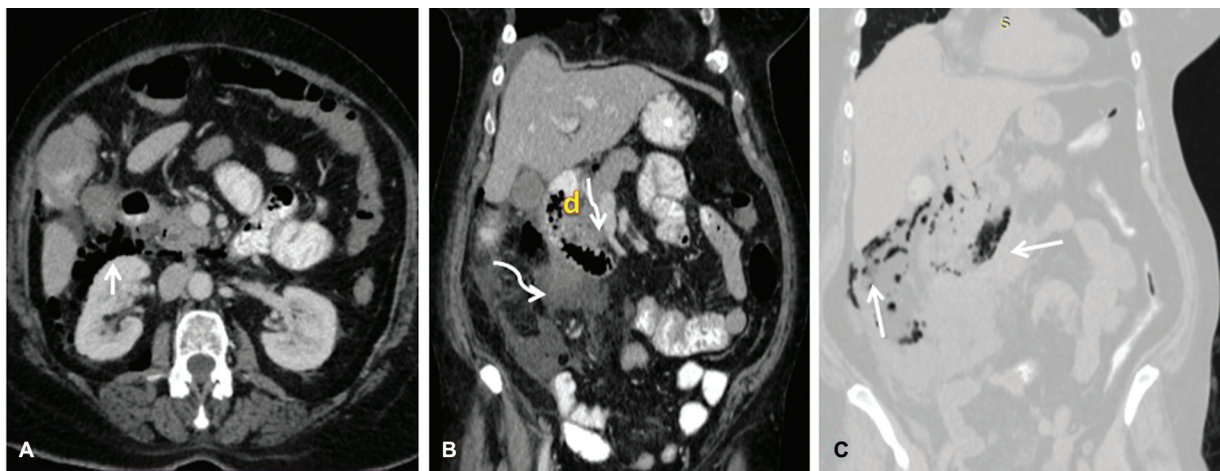

**Fig. 5** A 51-year-old female patient presenting with pain in the epigastrium 1 day after endoscopic retrograde cholangiopancreatography (ERCP). (A) Axial and (B) coronal contrast-enhanced computed tomography (CECT) images in the soft-tissue window and (C) coronal CT lung window image show extensive pneumo-retroperitoneum (*straight white arrows*) and fluid collection (*curved white arrow*) around the D2 and D3 segments of the duodenum. (D) Type II perforation.



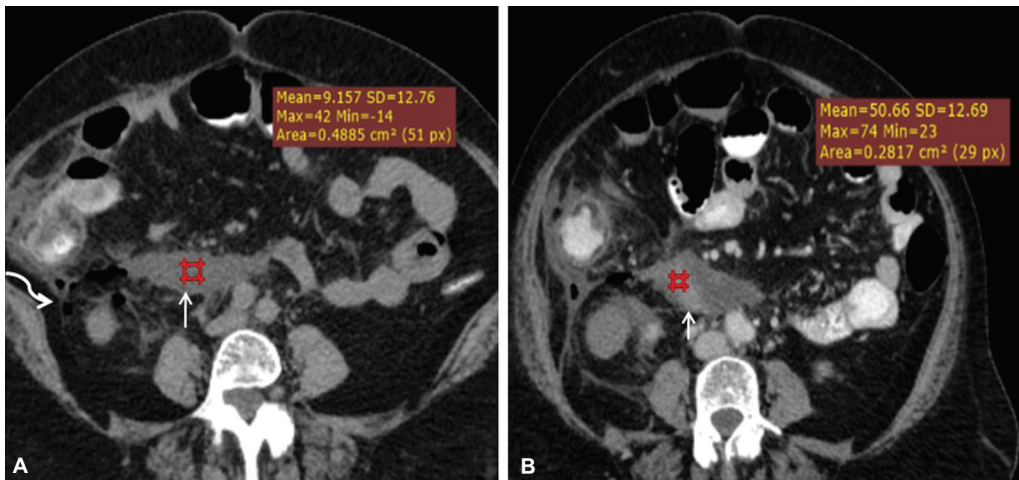

**Fig. 6** A 69-year-old female patient presenting with epigastric pain and abdominal distention 1 day after endoscopic retrograde cholangiopancreatography (ERCP). (A) Noncontrast computed tomography (NCCT) and (B) contrast-enhanced computed tomography (CECT) axial images with oral contrast illustrate an ill-defined dependent collection (*straight white arrows*) inferior to the D2/D3 segments of the duodenum, which shows an increase in Hounsfield unit (HU) in subsequent images with layered hyperdense contents within it suggestive of leaked contrast subsequent to perforation; however, the exact site of perforation is not delineated. Pneumo-retroperitoneum in the anterior pararenal space (*curved white arrow*).

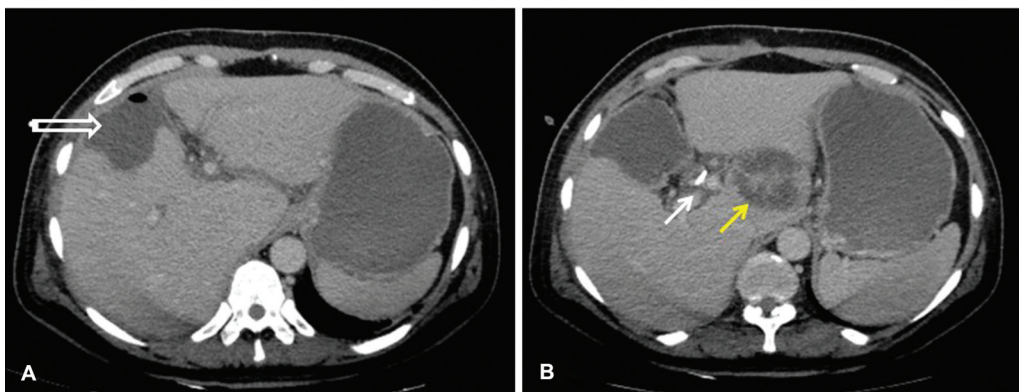

**Fig. 7** A 51-year-old male patient presenting with abdominal pain and fever. (A,B) Axial contrast-enhanced computed tomography (CECT) images showing subhepatic collection with air (*hollow white arrow*), suggesting biloma. Stent noted in the bile duct (*white arrow*). *Straight yellow arrow* indicates caudate lobe hepatic abscess.

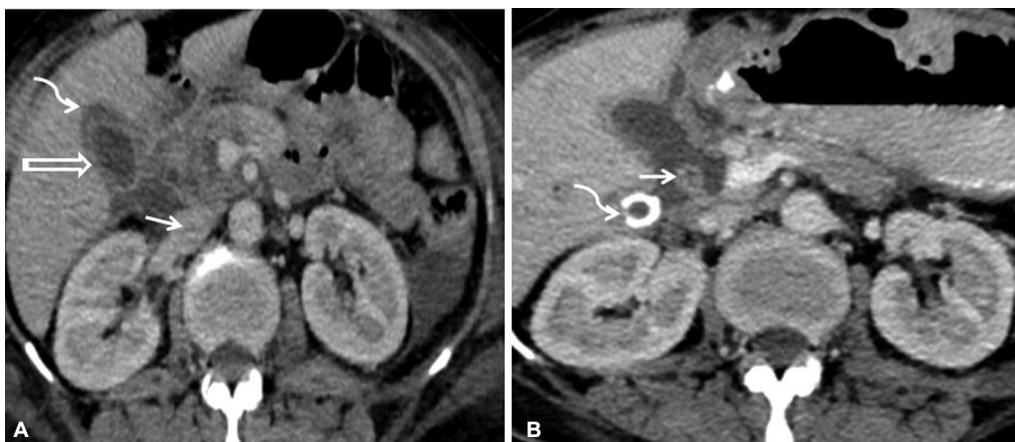

**Fig. 8** A 60-year-old male patient presenting with obstructive jaundice 2 days after endoscopic retrograde cholangiopancreatography (ERCP). (A,B) Contrast-enhanced computed tomography (CECT) axial images show thickened and enhancing bile duct walls (*straight white arrows*). Pericholecystic fluid (*hollow white arrow*) and surgical drain (*curved white arrow*) were also seen.

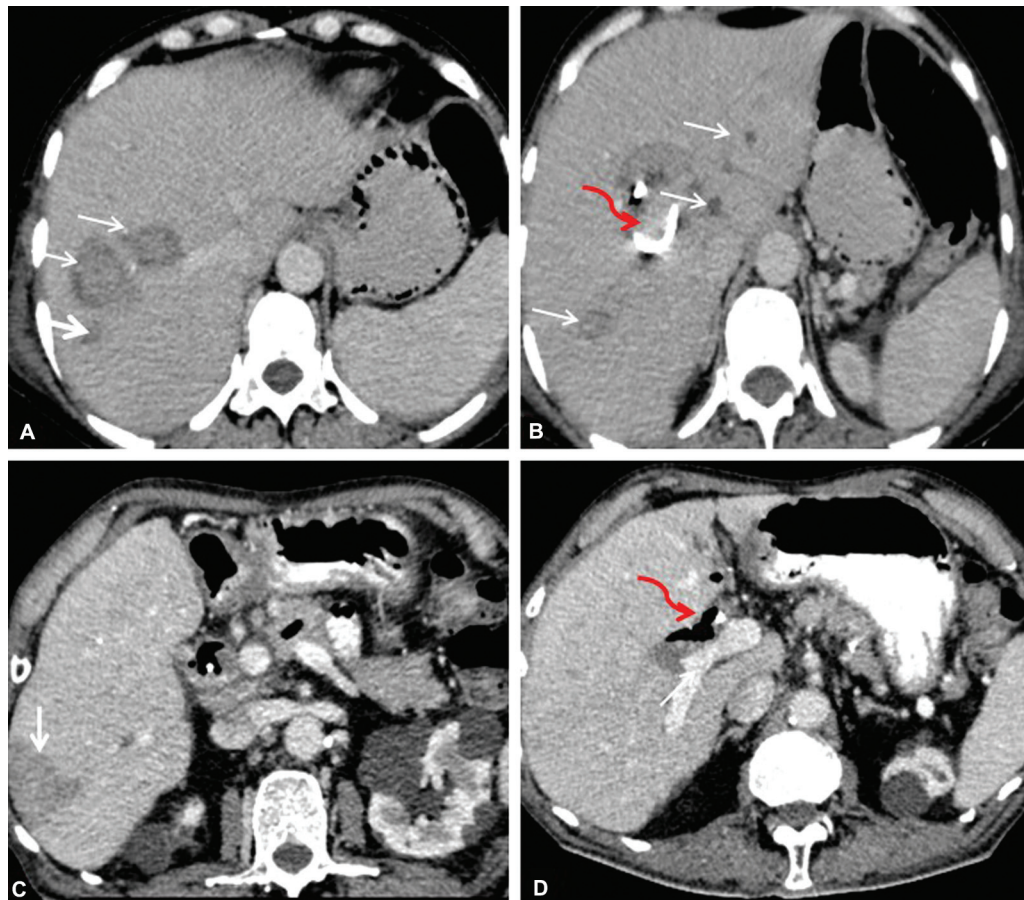

**Fig. 9** A 46-year-old female patient presenting with history of persistent fever post endoscopic retrograde cholangiopancreatography (ERCP) stenting. (A–C) Contrast-enhanced computed tomography (CECT) axial images show a few lesions scattered in the liver with hyperdense contents in close vicinity of the biliary radicles. Few lesions also appear hypodense and wedge shaped (*straight white arrows*). Stent noted in the bile duct (*curved red arrow*). (D) CECT image (axial) of the same patient showing eccentric filling defect in the anterior branch of the right portal vein (*straight white arrow*) with pneumobilia (*curved red arrow*).



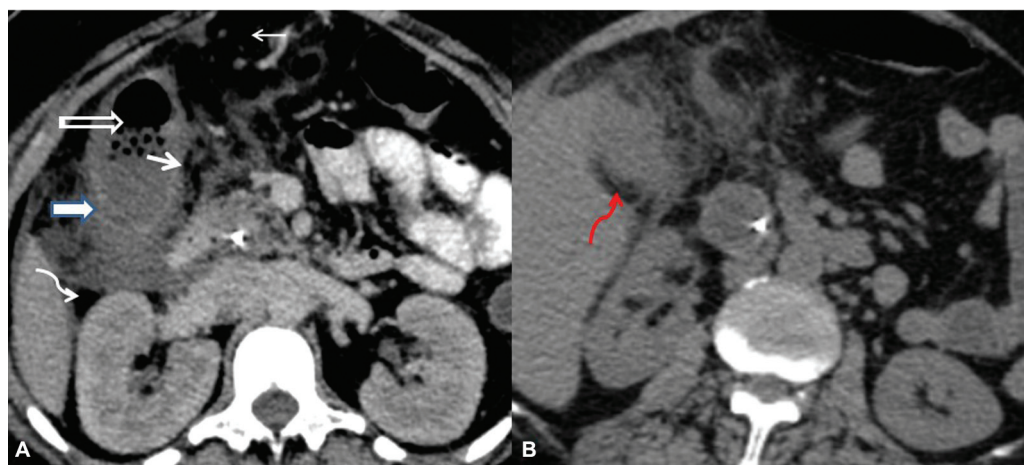

**Fig. 10** (A,B) Axial contrast-enhanced computed tomography (CECT) scan of a 41-year-old female patient presenting with pain in the right hypochondrium, 3 days after stenting, shows diffuse wall thickening of the gallbladder (*straight white arrow*) with discontinuity of wall (*thick white arrow*), air in the gallbladder lumen (*hollow white arrow*) with air–fluid level and pericholecystic and perihepatic fat stranding and fluid collections (*curved red arrows*) suggesting emphysematous acute cholecystitis with perforation.



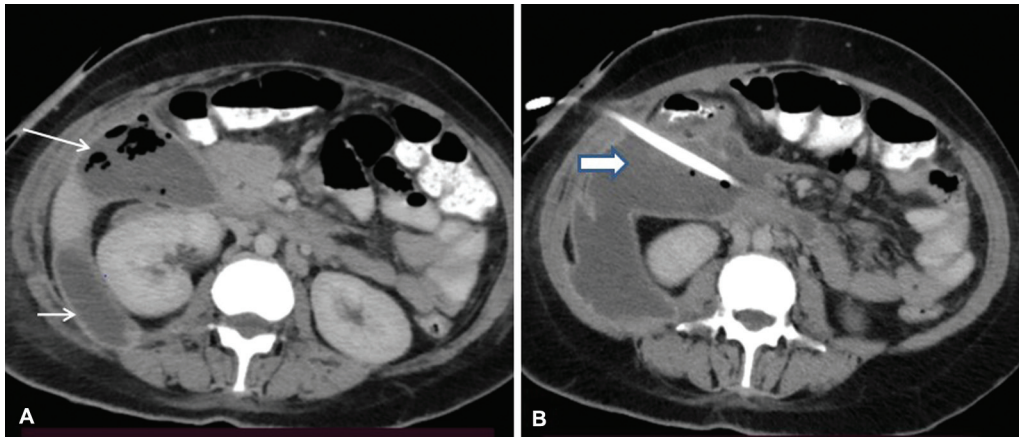

**Fig. 11** A 51-year-old male patient presenting with fever and abdominal distention after endoscopic retrograde cholangiopancreatography (ERCP). (A) Axial contrast-enhanced computed tomography (CECT) image shows two peripherally enhancing collections in the right anterior pararenal space and right perinephric space with air within suggesting infected walled of necrosis (*straight white arrows*). (B) Pigtail drain is noted in the collection post-intervention (*thick white arrow*).



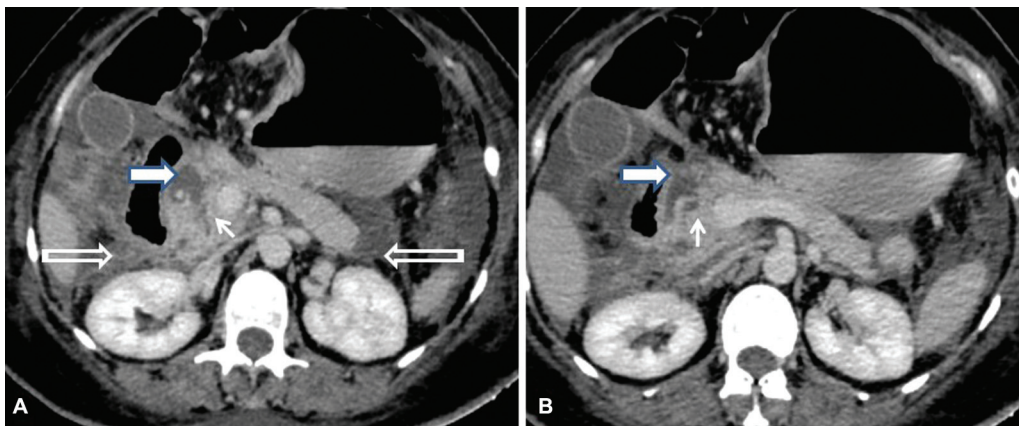

**Fig. 12** A 46-year-old female patient presenting with suspicion of the main pancreatic duct (MPD) injury and post endoscopic retrograde cholangiopancreatography (ERCP) pancreatitis 1 day after ERCP. (A,B) Contrast-enhanced computed tomography (CECT) images showing ill-defined collection in the head of the pancreas (*thick white arrow*) communicating with MPD (*thin straight white arrow*) that shows proximal dilatation and irregularity and abrupt cutoff with fat stranding and fluid in the peripancreatic regions (*hollow white arrows*).

### Stent-Related Complications

Acute complications due to stent placement are relatively infrequent and include pancreatitis, hemorrhage, stent misplacement, and injury to the MPD or CBD.<sup>30</sup> Injury to MPD (► **Fig. 12**) or CBD may result in irregularity or discontinuity of the duct and periductal collections that may or may not show obvious communication with the duct. Small injuries without evidence of peritonitis on imaging are managed conservatively followed by endoscopic removal of stent. In the presence of peritonitis or large fluid collection, surgical or interventional management is advised.<sup>31</sup>

Stent obstruction, fracture, migration, and collapse are chronic complications. Stent obstruction is most common. Obstructed stents are seen in about 6% of cases, which are evident by the absence of pneumobilia in the biliary tree in addition to biliary dilatation.<sup>32</sup> Migration is the most common especially with plastic stents. Migration may be proximal or distal, commonly into the small intestine (► **Fig. 13**).<sup>33</sup>

### Hemorrhage

Hemorrhage is an unusual complication taking place after ERCP, with an incidence of 0.3 to 2%.<sup>34</sup> It typically follows a sphincterotomy; other causes comprise dilatation of stricture, biopsy, and ablative therapy.<sup>35</sup> On imaging, dilated intra-biliary channels with intraluminal hyperdense contents or with a duodenal wall mural hematoma may be seen. A dense subcapsular collection or hemoperitoneum may be seen due to rupture of the liver capsule vessels or biliary tree during guidewire manipulation or balloon dilatation. Biliary stents may erode adjacent blood vessels. Arterial phase CT scans in such cases may show active contrast extravasation or pseudoaneurysms adjacent to the stent requiring vascular embolization (► **Fig. 14**). The most common arterial or venous territories involved in these cases are anterior and posterior pancreaticoduodenal vessels.<sup>36</sup> Hepatic artery and its branches may also be involved adjacent to the stent as seen in our case series.

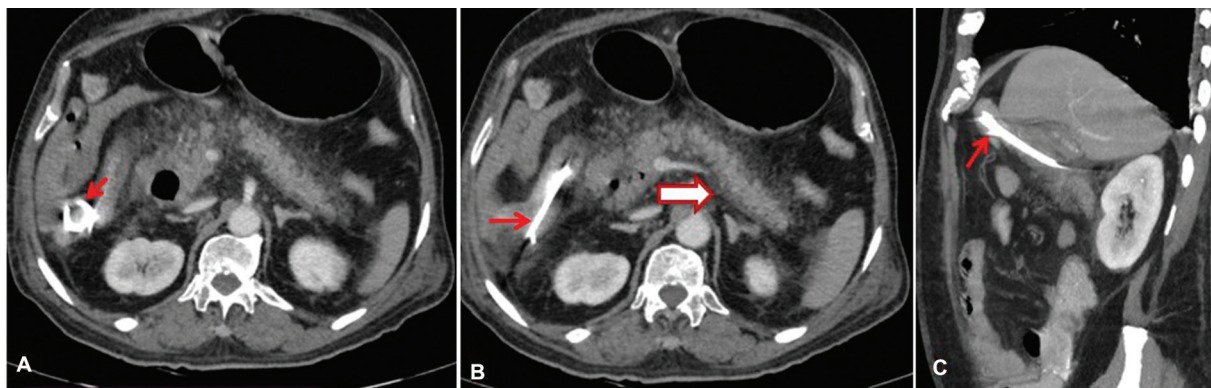

**Fig. 13** A 75-year-old male patient presenting with bleeding post endoscopic retrograde cholangiopancreatography (ERCP). (A,B) Axial contrast-enhanced computed tomography (CECT) and (C) sagittal images (C) show displaced common bile duct (CBD) stent in the right upper quadrant within jejunal loops (straight arrows). Fat stranding is seen in the peripancreatic region (thick arrow).

### Other Complications

ERCP has also been associated with pneumothorax, ileus, air embolism, and pancreatic or biliary fistulas after the procedure.<sup>10</sup> Accidental cannulation of the portal vein or stenting and subsequent thrombosis is another reported complica-

tion.<sup>37</sup> Rarely, splenic injury has been reported due to traction applied while passing the endoscope through the stomach's greater curvature.<sup>38</sup> Complications arising from accessories used during ERCP such as impacted retrieval basket around a large calculus have also been reported.<sup>39</sup>



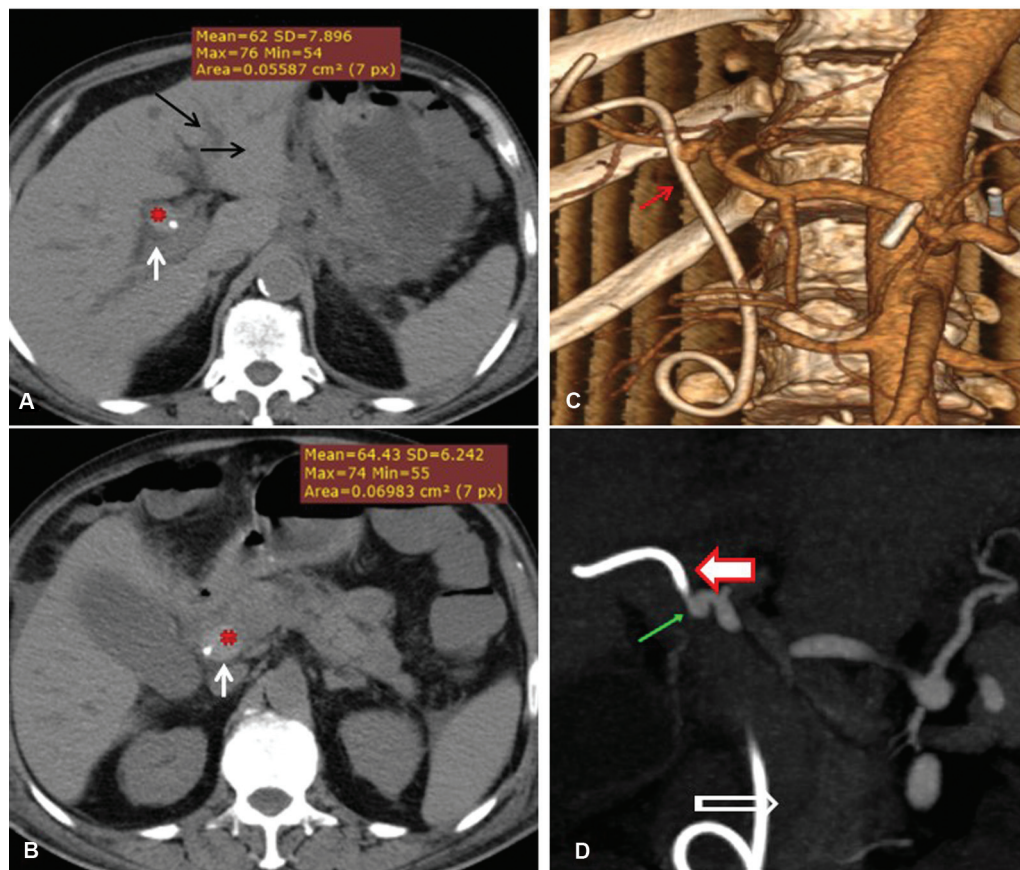

**Fig. 14** A 72-year-old male patient presenting with history of melena, 2 months after biliary stenting. (A,B) Noncontrast computed tomography (NCCT) of the abdomen shows hyperdense contents (red #) in the common hepatic duct (CHD) and common bile duct (CBD; white arrows) with minimal intrahepatic biliary radicle dilatation (IHBRD; black arrow). (C) Coronal CT angiography scan VRT and (D) maximum intensity projection (MIP) images show a pseudoaneurysm ([red arrow in (C) and green arrow in (D)]) arising from the right hepatic artery (thick arrow) due to erosion by the upper part of the stent (hollow white arrow)

## Conclusion

Complications after ERCP, although uncommon, can cause significant morbidity and mortality if not diagnosed early and treated appropriately. Close monitoring of these patients should be done immediately following ERCP. There should be a low threshold for imaging whenever deemed clinically pertinent. Familiarity with the techniques of ERCP and their potential complications, normal findings post-ERCP, and knowledge of the imaging appearance of these complications with the correct imaging technique are decisive and vital in the appropriate management of these conditions.

### Funding

None.

### Conflict of Interest

None declared.

## References

- Ahmed M, Kanotra R, Savani GT, et al. Utilization trends in inpatient endoscopic retrograde cholangiopancreatography (ERCP): a cross-sectional US experience. *Endosc Int Open* 2017; 5(04):E261–E271
- Meseha M, Attia M. *Endoscopic Retrograde Cholangiopancreatography*. Treasure Island, FL: StatPearls Publishing; 2022
- Talukdar R. Complications of ERCP. *Best Pract Res Clin Gastroenterol* 2016;30(05):793–805
- Kochar B, Akshintala VS, Afghani E, et al. Incidence, severity, and mortality of post-ERCP pancreatitis: a systematic review by using randomized, controlled trials. *Gastrointest Endosc* 2015;81(01): 143–149.e9
- Silviera ML, Seamon MJ, Porshinsky B, et al. Complications related to endoscopic retrograde cholangiopancreatography: a comprehensive clinical review. *J Gastrointest Liver Dis* 2009;18(01): 73–82
- Kapral C, Duller C, Wewalka F, Kerstan E, Vogel W, Schreiber F. Case volume and outcome of endoscopic retrograde cholangiopancreatography: results of a nationwide Austrian benchmarking project. *Endoscopy* 2008;40(08):625–630
- Stapfer M, Selby RR, Stain SC, et al. Management of duodenal perforation after endoscopic retrograde cholangiopancreatography and sphincterotomy. *Ann Surg* 2000;232(02):191–198
- Kwon CI, Song SH, Hahm KB, Ko KH. Unusual complications related to endoscopic retrograde cholangiopancreatography and its endoscopic treatment. *Clin Endosc* 2013;46(03):251–259
- Kozarek RA. The future of ERCP. *Endosc Int Open* 2017;5(04): E272–E274
- Anderson MA, Fisher L, Jain R, et al; ASGE Standards of Practice Committee. Complications of ERCP. *Gastrointest Endosc* 2012;75 (03):467–473
- Andriulli A, Loperfido S, Napolitano G, et al. Incidence rates of post-ERCP complications: a systematic survey of prospective studies. *Am J Gastroenterol* 2007;102(08):1781–1788
- Wax BN, Katz DS, Badler RL, et al. Complications of abdominal and pelvic procedures: computed tomographic diagnosis. *Curr Probl Diagn Radiol* 2006;35(05):171–187
- Shah AP, Mourad MM, Bramhall SR. Acute pancreatitis: current perspectives on diagnosis and management. *J Inflamm Res* 2018; 11:77–85
- Thoeni RF. The revised Atlanta classification of acute pancreatitis: its importance for the radiologist and its effect on treatment. *Radiology* 2012;262(03):751–764
- Masci E, Mariani A, Curioni S, Testoni PA. Risk factors for pancreatitis following endoscopic retrograde cholangiopancreatography: a meta-analysis. *Endoscopy* 2003;35(10):830–834
- Zaheer A, Singh VK, Qureshi RO, Fishman EK. The revised Atlanta classification for acute pancreatitis: updates in imaging terminology and guidelines. *Abdom Imaging* 2013;38(01): 125–136
- Shyu JY, Sainani NI, Sahni VA, et al. Necrotizing pancreatitis: diagnosis, imaging, and intervention. *Radiographics* 2014;34 (05):1218–1239
- Bollen TL, Singh VK, Maurer R, et al. Comparative evaluation of the modified CT severity index and CT severity index in assessing severity of acute pancreatitis. *AJR Am J Roentgenol* 2011;197(02): 386–392
- Woods RW, Akshintala VS, Singh VK, et al. CT severity of post-ERCP pancreatitis: results from a single tertiary medical center. *Abdom Imaging* 2014;39(06):1162–1168
- Cotton PB, Garrow DA, Gallagher J, Romagnuolo J. Risk factors for complications after ERCP: a multivariate analysis of 11,497 procedures over 12 years. *Gastrointest Endosc* 2009;70(01): 80–88
- Cho KB. The management of endoscopic retrograde cholangiopancreatography-related duodenal perforation. *Clin Endosc* 2014;47(04):341–345
- Avgerinos DV, Llaguna OH, Lo AY, Voli J, Leitman IM. Management of endoscopic retrograde cholangiopancreatography: related duodenal perforations. *Surg Endosc* 2009;23(04): 833–838
- Morgan KA, Fontenot BB, Ruddy JM, Mickey S, Adams DB. Endoscopic retrograde cholangiopancreatography gut perforations: when to wait! When to operate!. *Am Surg* 2009;75(06):477–483, discussion 483–484
- Colton JB, Curran CC. Quality indicators, including complications, of ERCP in a community setting: a prospective study. *Gastrointest Endosc* 2009;70(03):457–467
- Ismail S, Kylanpää L, Mustonen H, et al. Risk factors for complications of ERCP in primary sclerosing cholangitis. *Endoscopy* 2012;44(12):1133–1138
- Catalano OA, Sahani DV, Forcione DG, et al. Biliary infections: spectrum of imaging findings and management. *Radiographics* 2009;29(07):2059–2080
- Eun HW, Kim JH, Hong SS, Kim YJ. Assessment of acute cholangitis by MR imaging. *Eur J Radiol* 2012;81(10):2476–2480
- Cao J, Peng C, Ding X, et al. Risk factors for post-ERCP cholecystitis: a single-center retrospective study. *BMC Gastroenterol* 2018;18 (01):128
- Chawla A, Bosco JI, Lim TC, Srinivasan S, Teh HS, Shenoy JN. Imaging of acute cholecystitis and cholecystitis-associated complications in the emergency setting. *Singapore Med J* 2015;56 (08):438–443, quiz 444
- Catalano O, De Bellis M, Sandomenico F, de Lutio di Castelguidone E, Delrio P, Petrillo A. Complications of biliary and gastrointestinal stents: MDCT of the cancer patient. *AJR Am J Roentgenol* 2012; 199(02):W187–W196
- El Zein MH, Kumbhari V, Tieu A, et al. Duodenal perforation as a consequence of biliary stent migration can occur regardless of stent type or duration. *Endoscopy* 2014;46(Suppl 1 UCTN): E281–E282
- Thomas S, Patel RP, Oto A. Resolution of pneumobilia as a predictor of biliary stent occlusion. *Clin Imaging* 2015;39(04): 650–653
- van Boeckel PG, Vleggaar FP, Siersema PD. Plastic or metal stents for benign extrahepatic biliary strictures: a systematic review. *BMC Gastroenterol* 2009;9:96
- Freeman ML, Nelson DB, Sherman S, et al. Complications of endoscopic biliary sphincterotomy. *N Engl J Med* 1996;335(13): 909–918

- 35 Lee SH, Hong SG, Lee KY, et al. Delayed severe hemobilia after endoscopic biliary plastic stent insertion. *Clin Endosc* 2016;49(03):303–307
- 36 So YH, Choi YH, Chung JW, Jae HJ, Song SY, Park JH. Selective embolization for post-endoscopic sphincterotomy bleeding: technical aspects and clinical efficacy. *Korean J Radiol* 2012;13(01):73–81
- 37 Kalaitzakis E, Stern N, Sturgess R. Portal vein cannulation: an uncommon complication of endoscopic retrograde cholangiopancreatography. *World J Gastroenterol* 2011;17(46):5131–5132
- 38 Chavalitdhamrong D, Donepudi S, Pu L, Draganov PV. Uncommon and rarely reported adverse events of endoscopic retrograde cholangiopancreatography. *Dig Endosc* 2014;26(01):15–22
- 39 Yang XM, Hu B. Endoscopic sphincterotomy plus large-balloon dilation vs endoscopic sphincterotomy for choledocholithiasis: a meta-analysis. *World J Gastroenterol* 2013;19(48):9453–9460