

Flat-type primary malignant melanoma of the esophagus

Authors

Hiroya Ueyama¹, Takashi Yao², Kenshi Matsumoto¹, Yuta Nakagawa¹, Tsutomu Takeda¹, Kohei Matsumoto¹, Akihito Nagahara³, Sumio Watanabe¹

Institutions

¹ Department of Gastroenterology, Juntendo University, School of Medicine, Tokyo, Japan
² Department of Human Pathology, Juntendo University, School of Medicine, Tokyo, Japan
³ Department of Gastroenterology, Juntendo University, Shizuoka Hospital, Shizuoka, Japan

submitted

1. December 2015

accepted after revision

29. March 2016

Bibliography

DOI <http://dx.doi.org/10.1055/s-0042-106205>
Published online: 10.5.2016
Endoscopy International Open 2016; 04: E687–E689
© Georg Thieme Verlag KG
Stuttgart · New York
E-ISSN 2196-9736

Corresponding author

Hiroya Ueyama, MD PhD

Department of
Gastroenterology
Juntendo University School of
Medicine
2-1-1 Hongo
Bunkyo-Ku
Tokyo
Japan
113-8421
Fax: +81-3-38138862
psyro@juntendo.ac.jp

Case report

A 63-year-old woman was referred to our hospital for further investigation of a gastric mucosal abnormality in an upper gastrointestinal series. Esophagogastroduodenoscopy (EGD) demonstrated two areas of flat, widespread blackish pigmentation situated 30 to 33 cm, and 34 to 38 cm from the incisor teeth (● Fig. 1), and no gastric mucosal abnormality. Distinguishing malignant melanoma from diffuse melanocytosis is difficult due to the absence of polypoid morphology. Several parts of these flat lesions were biopsied at random. However, biopsies could not be diagnosed as a malignant melanoma in situ because of the loss of neoplastic proliferation (● Fig. 2). Computed tomography demonstrated no abnormal lesion in the esophagus and no enlarged regional lymph nodes. Positron emission tomography-computed tomography (PET-CT) showed no metastases, and a skin survey revealed no cutaneous melanoma. Follow-up examination or surgical resection with a three-stage esophagectomy were discussed; however, the patient wished to proceed with a definite diagnosis of these lesions. The patient underwent endoscopic submucosal dissection (ESD) of two areas that showed strong blackish pigmentation to obtain a definite diagnosis. The resection specimens contained two tumors, 28×11 mm and 23×15 mm in size (● Fig. 3). Histopathologically, the tumor was localized to the mucosa with partial subepithelial invasion (● Fig. 4a, b), and was diagnosed as a primary malignant melanoma of the esophagus (PMME) according to immunohistological results (positive for HMB-45 [● Fig. 4c] and Melan A [● Fig. 4d]). The patient underwent additional surgical resection with a three-stage esophagectomy for radical treatment. TNM7 classification was T1aN0M0, stage IA. At 10 months after surgery, the patient showed no recurrence.

Discussion

Primary malignant melanoma of the esophagus (PMME) is rare and accounts for less than 0.1–0.5% of esophageal malignancies [1]. Overall, 90% of the cases are located in the middle or lower thirds, and 10% in the upper third [2]. PMME is usually single, but multiple lesions have been reported in 12% of cases [3]. The etiology of PMME has not been well investigated because of the rarity of the disease. However, melanocytosis has been indicated as a predisposing factor [4]. Therefore, clinical management of cases, where there is difficulty in distinguishing between early stage PMME and melanocytosis, has not been investigated in detail. In the present case, biopsies could not be diagnosed as a malignant melanoma. Because the patient wished to obtain a definite diagnosis before the optimal treatment of PMME, she underwent endoscopic submucosal dissection (ESD) of these lesions. After the endoscopic resection, the lesions were confirmed to be a PMME. This is the first report of a flat-type PMME to be diagnosed with ESD and treated with radical surgical resection.

The endoscopic characteristic of PMME is a polypoid, irregularly pigmented, obstructive esophageal tumor, which might also be ulcerated [5]. The non-polypoid form, as in the present case, is extremely rare. In the present case, it was also difficult to distinguish PMME from diffuse melanocytosis at EGD because of the absence of the polypoid form. The diagnosis of PMME was confirmed histologically and immunohistochemically by typical cytologic features and the presence of melanin pigment, respectively [6–8]. However, reduced aggressiveness, loss of neoplastic proliferation, and small specimens may not always allow a definite diagnosis of early stage PMME [9, 10]. Therefore, in patients with a small lesion, endoscopic mucosal resection (EMR) can be performed both to obtain a definite diagnosis and to

License terms



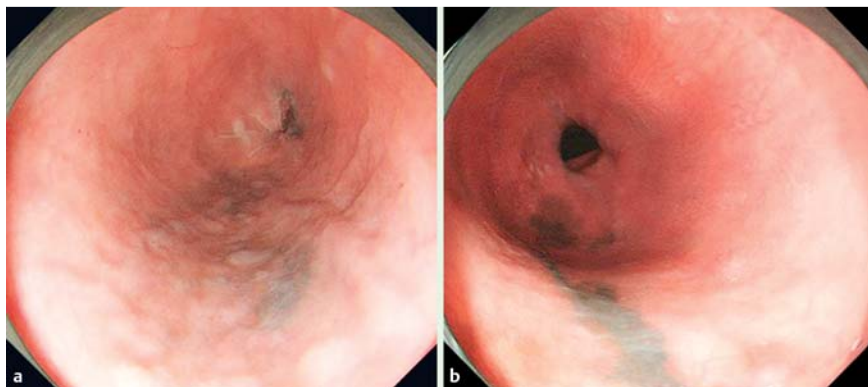

Fig. 1 Endoscopic image of the mid and lower esophagus. **a, b** white-light endoscopy showing a flat, widespread blackish pigmentation without polypoid morphology situated 30 to 33 cm (**a**, lesion 1) and 34 to 38 cm (**b**, lesion 2) from the incisor teeth.

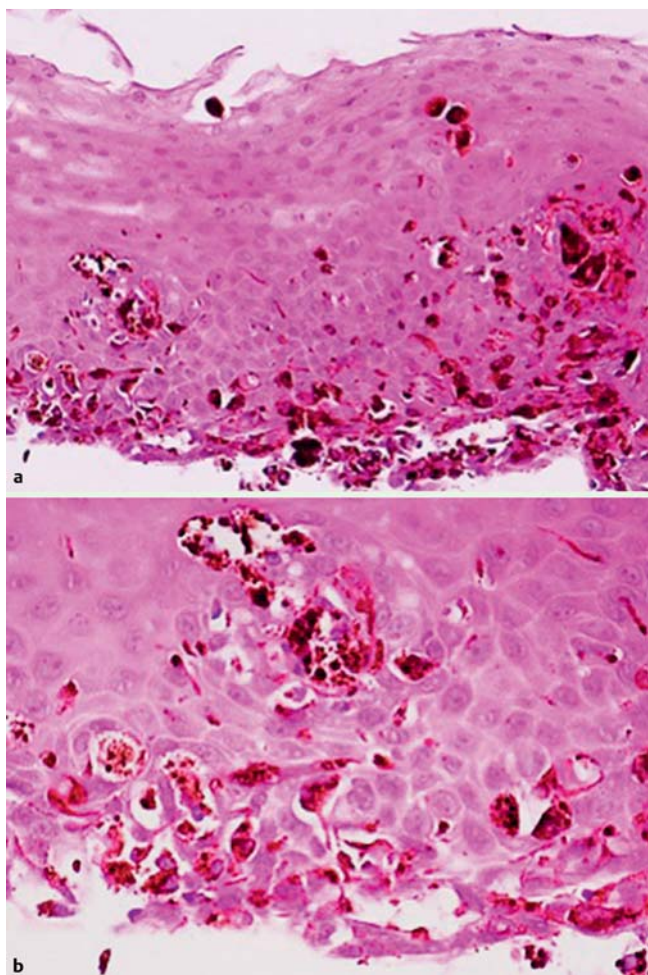

Fig. 2 Biopsy specimen showing melanocytes localized to the mucosa along the basal membrane without junctional activity and neoplastic proliferation (**a**, hematoxylin and eosin (HE) staining, middle-power view; **b**, HE staining, high-power view). These findings presented difficulty in distinguishing between malignant melanoma and melanocytosis.

treat the patient [6,9]. In contrast, in patients with flat and widespread lesions, as in the present case, ESD may be more useful than EMR to obtain a definite diagnosis.

In general, the optimal treatment approach for PMME is surgical resection with dissection of regional lymph nodes, but total or near-total esophagectomy offers the best survival outcome (about 5 years, versus 9 months for local resection) [2]. Therapeutic options such as chemotherapy, immunotherapy, and radiotherapy provide limited benefits, and are generally not recommended as first-line treatment options for patients with operable PMME. In contrast, there are five case reports of PMME treated with EMR [6,8,9,12,13]. These were three polypoid and two flat lesions, 22.8 (5–50) mm in size, and all cases were stage IA according to TNM7 classification. The size of the present case was larger than these reported cases. Morphological type was not related to the depth of invasion in these reported cases. All of the reported cases have had no recurrence or metastasis after EMR; however, surgical resection with dissection of the regional lymph nodes should be selected even though PMME may be early stage and treated by endoscopic resection, because no reports have discussed the risk of recurrence, and metastasis of a large number of early stage PMME [4].

In summary, we describe a patient with flat-type, early stage PMME diagnosed with ESD, and treated successfully with radical surgical resection. In cases in which the biopsies could not be distinguished between early stage PMME and melanocytosis, EMR and ESD may be useful to obtain a definite diagnosis of flat-type, early stage PMME. However, the decision for endoscopic treatment without radical surgical resection should be considered carefully, even though the PMME was clinically an early stage tumor.

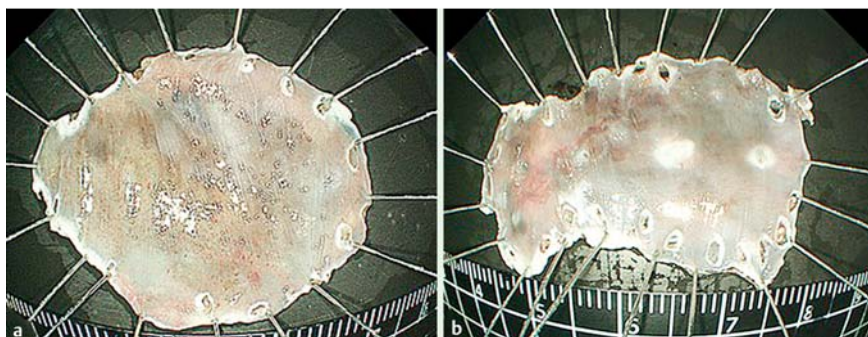

Fig. 3 Resection specimens by endoscopic submucosal dissection (ESD) showing a flat, widespread blackish pigmentation without polypoid morphology. **a** Lesion 1: Lt, 23 × 15 mm or more, 0-IIb, malignant melanoma, pt1a/EP, ly0, v0, pHM1, pVM0. **b** Lesion 2: Lt, 28 × 11 mm or more, 0-IIb, malignant melanoma, pt1a/LPM, INFa, ly0, v0, pHM1, pVM1.

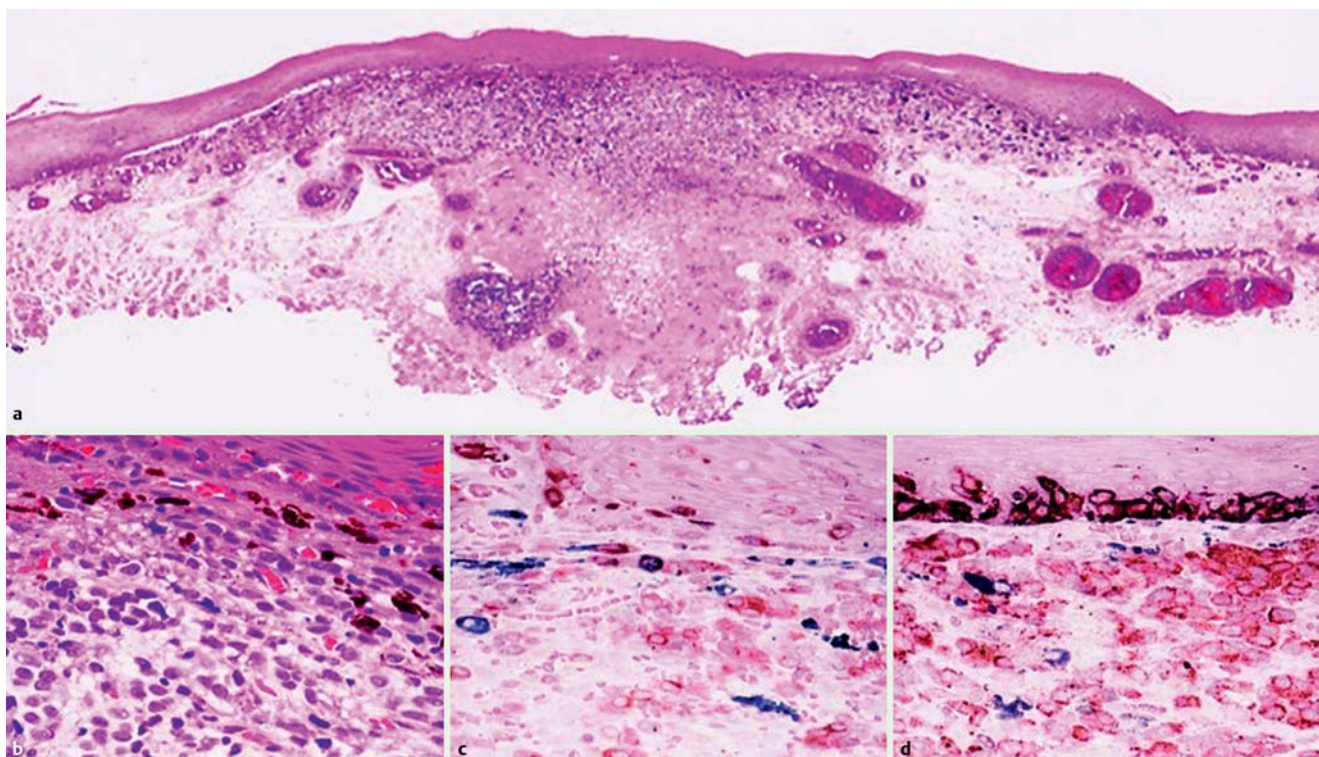

Fig. 4a, b Endoscopic submucosal dissection (ESD) specimen (lesion 2) showing atypical melanocytes containing pigment localized to the mucosa along basal membrane with subepithelial invasion (hematoxylin and eosin (HE) staining). **c, d** Tumor cells were positive for HMB-45 (**c**) and Melan A (**d**). Definite diagnosis of malignant melanoma was confirmed by the subepithelial invasion and positivity for HMB-45 and Melan A.

Video 1

Video recording of the procedure for endoscopic submucosal dissection (ESD) of flat-type primary malignant melanoma of the esophagus (PMME). Online content including video sequences viewable at: <http://dx.doi.org/10.1055/s-0042-106205>

Competing interests: None

References

- 1 Naomoto Y, Perdomo JA, Kamikawa Y et al. Primary malignant melanoma of the esophagus: Report of a case successfully treated with pre- and post-operative adjuvant hormonechemotherapy. *Jpn J Clin Oncol* 1998; 28: 758 – 761
- 2 Sabanathan S, Eng J, Pradhan GN. Primary malignant melanoma of the esophagus. *Am J Gastroenterol* 1989; 84: 1475 – 1481
- 3 Joob AW, Haines GK, Kles MS et al. Primary malignant melanoma of the esophagus. *Ann Thorac Surg* 1995; 60: 217 – 222
- 4 Yamazaki K, Ohmori T, Kumagai Y et al. Ultrastructure of esophageal melanocytosis. *Virchows Arch A Pathol Anat Histopathol* 1991; 418: 515 – 522
- 5 Chang F, Deere H. Esophageal melanocytosis morphologic features and review of the literature. *Arch Pathol Lab Med* 2006; 130: 552 – 557
- 6 Kimura H, Kato H, Sodha M et al. Flat-type primary malignant melanoma of the esophagus treated by EMR: case report. *Gastrointest Endosc* 2005; 61: 787 – 789
- 7 Wallis G, Sehgal V, Haider A et al. Primary malignant melanoma of the esophagus. *Endoscopy* 2015; 47: E81 – E82
- 8 Tipirneni E, Gunaratnam NT, Tworek JA et al. Primary malignant melanoma of esophagus treated with endoscopic mucosal resection and esophagectomy. *J Gastrointest Cancer* 2011; 42: 266 – 268
- 9 Miyatani H, Yoshida Y, Ushimaru S et al. Slow growing flat-type primary malignant melanoma of the esophagus treated with cap-assisted EMR. *Dig Endosc* 2009; 21: 255 – 257
- 10 Ho KY, Cheng J, Wee A et al. Primary malignant melanoma of the esophagus with multiple esophageal lesions. *Nat Clin Pract Gastroenterol Hepatol* 2007; 4: 171 – 174
- 11 Leong QM, Kam JH. Primary malignant melanoma of the lower oesophagus presenting with dysphagia and upper gastrointestinal bleeding. *Cases J* 2008; 1: 28
- 12 Herman J, Duda M, Lovecek M et al. Primary malignant melanoma of the esophagus treated by endoscopic ablation and interferon therapy. *Dis Esophagus* 2001; 14: 239 – 240
- 13 Hirose T, Yoshida M, Katoh H et al. Malignant melanoma of the esophagus, report of a case [in Japanese with English abstract]. *Stomach and Intestine (Tokyo)* 2002; 37: 1361 – 1365