

Refractory strictures despite steroid injection after esophageal endoscopic resection

Authors

Noboru Hanaoka, Ryu Ishihara, Noriya Uedo, Yoji Takeuchi, Koji Higashino, Tomofumi Akasaka, Takashi Kanesaka, Noriko Matsuura, Yasushi Yamasaki, Kenta Hamada, Hiroyasu Iishi

Institution

Department of Gastrointestinal Oncology, Osaka Medical Center for Cancer and Cardiovascular Diseases, Osaka, Japan

submitted 30. July 2015
accepted after revision
4. January 2016

Bibliography

DOI <http://dx.doi.org/10.1055/s-0042-100903>
Published online: 11.2.2016
Endoscopy International Open 2016; 04: E354–E359
© Georg Thieme Verlag KG
Stuttgart · New York
E-ISSN 2196-9736

Corresponding author

Noboru Hanaoka, MD
Department of Gastrointestinal
Oncology
Osaka Medical Center for
Cancer and Cardiovascular
Diseases
1-3-3 Nakamichi, Higashinari-ku
Osaka 537-8511
Japan
Fax: +81-6-6981-4067
hanaoka-no@mc.pref.osaka.jp

Background: Although steroid injection prevents stricture after esophageal endoscopic submucosal dissection (ESD), some patients require repeated sessions of endoscopic balloon dilation (EBD). We investigated the risk for refractory stricture despite the administration of steroid injections to prevent stricture in patients undergoing esophageal ESD. Refractory stricture was defined as the requirement for more than three sessions of EBD to resolve the stricture. In addition, the safety of steroid injections was assessed based on the rate of complications.

Patients and methods: We analyzed data from 127 consecutive patients who underwent esophageal ESD and had mucosal defects with a circumferential extent greater than three-quarters of the esophagus. To prevent stricture, steroid injection was performed. EBD was performed whenever a patient had symptoms of dysphagia.

Results: The percentage of patients with a tumor circumferential extent greater than 75% was significantly higher in those with refractory stricture than in those without stricture ($P=0.001$). Multivariate analysis adjusted for age, sex, history of radiation therapy, tumor location, and tumor diameter showed that a tumor circumferential extent greater than 75% was an independent risk factor for refractory stricture (adjusted odds ratio [OR] 5.49 [95%CI 1.91–15.84], $P=0.002$). Major adverse events occurred in 3 patients (2.4%): perforation during EBD in 2 patients and delayed perforation after EBD in 1 patient. The patient with delayed perforation underwent esophagectomy because of mediastinitis.

Conclusions: A tumor circumferential extent greater than 75% is an independent risk factor for refractory stricture despite steroid injections. The development of more extensive interventions is warranted to prevent refractory stricture.

Introduction

Endoscopic submucosal dissection (ESD) can remove superficial esophageal cancers in an en bloc manner and allows precise histologic evaluation [1, 2]. The indication for ESD in a patient with esophageal cancer is a tumor confined to the mucosa with a low risk for lymph node metastasis. The long-term outcome of endoscopic resection in patients with superficial esophageal cancer is excellent [3]. However, when larger lesions, such as semicircular lesions, are removed, there is a high risk for post-ESD esophageal stricture. The frequency of stricture after ESD for esophageal cancer in patients at high risk (mucosal defect of more than three-quarters of the circumference) is 70% to 90% [4–6]. Multivariate analysis has shown that a mucosal defect of more than three-quarters of the circumference is a reliable predictor of stricture [4, 7, 8].

One of the prophylactic treatments for post-ESD stricture is oral systemic prednisolone or intralesional steroid injection. These methods can reduce the frequency of stricture [5, 6, 9]. Our team has administered multiple intralesional steroid injections in a single session immediately after ESD to effectively suppress inflammation. This method reduces the total dose of steroids and eliminates the need for additional endoscopic intervention after ESD. Although the frequency of stricture is reduced, some patients require repeated sessions of endoscopic balloon dilation (EBD) because of refractory stricture, and the risk for refractory stricture is unknown. Moreover, the safety of steroid injections has not been well evaluated. Therefore, we undertook this study to investigate the risk for refractory stricture after esophageal ESD despite the administration of steroid injections to prevent stricture in patients with a mucosal defect greater than three-quarters of the esophageal circumference. The safety of

License terms



steroid injections was also investigated by assessing complications.

Patients and methods



Patients

Between September 2010 and February 2014, 370 consecutive patients with superficial esophageal cancer were treated by ESD. To prevent post-ESD stricture, triamcinolone was injected immediately after ESD in patients with a mucosal defect that involved more than three-quarters of the esophageal circumference. Therefore, these patients had a high risk for post-ESD stricture. The patient data were consecutively stored in a database and included tumor size, location, type, and histologic findings; operation time; and intraoperative and postoperative adverse events. We obtained permission to perform data analysis from the institutional review board of our hospital.

Endoscopic submucosal dissection procedure

The ESD procedure began with the patient under conscious anesthesia induced with an intravenous injection of midazolam and pentazocine hydrochloride. Additional midazolam was administered to maintain continuous sedation as needed throughout the procedure. All of the procedures were performed with an upper gastrointestinal endoscope (GIF-Q260J; Olympus, Tokyo, Japan) that was fitted with a transparent cap (D-201-11804; Olympus). A VIO 300D Electrosurgical Generator (Erbe Electromedizin, Tübingen, Germany) was used as the electrosurgical generator unit. A 0.75% iodine solution was used to delineate the tumor margin, and marker dots were placed circumferentially outside the tumor margins with a flush knife (DK2618JN; Fujifilm Medical, Tokyo, Japan) or hook knife (KD-620LR; Olympus, Tokyo, Japan). The mucosal incision and submucosal dissection were performed with a flush knife, hook knife, or Mucosectom (DP-2518; Pentax, Tokyo, Japan). To lift the mucosa, 0.4% sodium hyaluronic acid (Mucoup; Johnson and Johnson K.K., Tokyo, Japan) was injected into the submucosa. Carbon dioxide insufflation was used during the procedure. Resected specimens were extended on a board with pins, fixed in 10% formalin for 24 hours, and sectioned at 2-mm intervals. Tumor size, invasion depth, lymphatic and vascular involvement, and tumor involvement of the lateral and vertical margins were assessed.

Prevention of stricture

A single session of intralesional steroid injections was undertaken immediately after ESD. Triamcinolone acetonide (Kenacort, 50mg/5 mL; Bristol-Meyers Squibb, Tokyo, Japan) was diluted 1:1 with saline to make a 5-mg/mL solution. A 25-gauge needle was used to inject the solution evenly into the residual submucosal tissue of the ulcer bed in 0.5- to 1.0-mL increments (20–40 punctures). The initial injections were performed at the margins of the ulcer, and then linear injections were performed from the distal to the proximal side of the ulcer margin (▶ **Video 1**). If the muscle layer was partially exposed during ESD, steroid injections were not performed in that area to avoid possible muscle damage and delayed perforation. To effectively inject triamcinolone into the submucosal layer, submucosal dissection had to be performed at the middle level of the submucosal layer to create sufficient space. The amount of triamcinolone depended the size of the lesion and ranged from 50 to 100mg. Systemic steroid administration was combined with local steroid injection in pa-

tients who had a defect extending over the entire circumference because of the possibility that an extremely severe stricture could develop [9, 10]. Oral prednisolone was given at 5 mg/d on the second day after ESD and was continued for 8 weeks.

Follow-up and management of stricture

Follow-up endoscopy was scheduled at 2 months after ESD unless a patient experienced dysphagia (▶ **Fig. 1**). EBD was performed when a patient experienced persistent dysphagia to solids. Stricture was defined as the presence of dysphagia with difficulty to some solids (dysphagia score of 2) or as the inability to pass an endoscope with a diameter of 9.2 mm or larger (▶ **Fig. 2**). EBD was performed by using a controlled radial expansion balloon (Boston Scientific, Marlborough, Massachusetts, USA). The size of the dilators that were used for the initial procedure varied from 12 to 15 mm according to the degree of the stricture. EBD was performed whenever a patient experienced dysphagia and was repeated on demand until the dysphagia resolved. Refractory stricture was defined as the requirement for more than three sessions of EBD to resolve the stricture. Perforation was diagnosed if mediastinal connective tissue was observed during the procedure. Mediastinal emphysema was diagnosed by the presence of air in the mediastinal space on plain radiography.

Statistical analysis

Categorical data were analyzed with the chi-squared test or Fisher's exact test, and numerical data were analyzed with Student's *t* test. Multivariate logistic regression analysis was used to identify independent predictors of stricture. A *P* value of less than 0.05 was considered significant. SPSS version 14.0 (SPSS, Chicago, Illinois, USA) was used for statistical analysis.

Results



A total of 134 consecutive patients with superficial esophageal cancer and a mucosal defect extending over more than three-quarters of the circumference of the esophagus received steroid therapy to prevent post-ESD stricture. Of these, two patients

Video 1



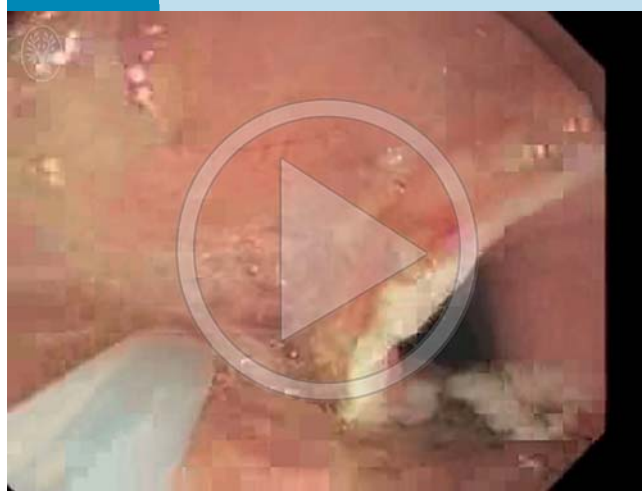

Administration of steroid injections to prevent esophageal stricture after endoscopic submucosal dissection. Online content including video sequences viewable at: <http://dx.doi.org/10.1055/s-0042-100903>

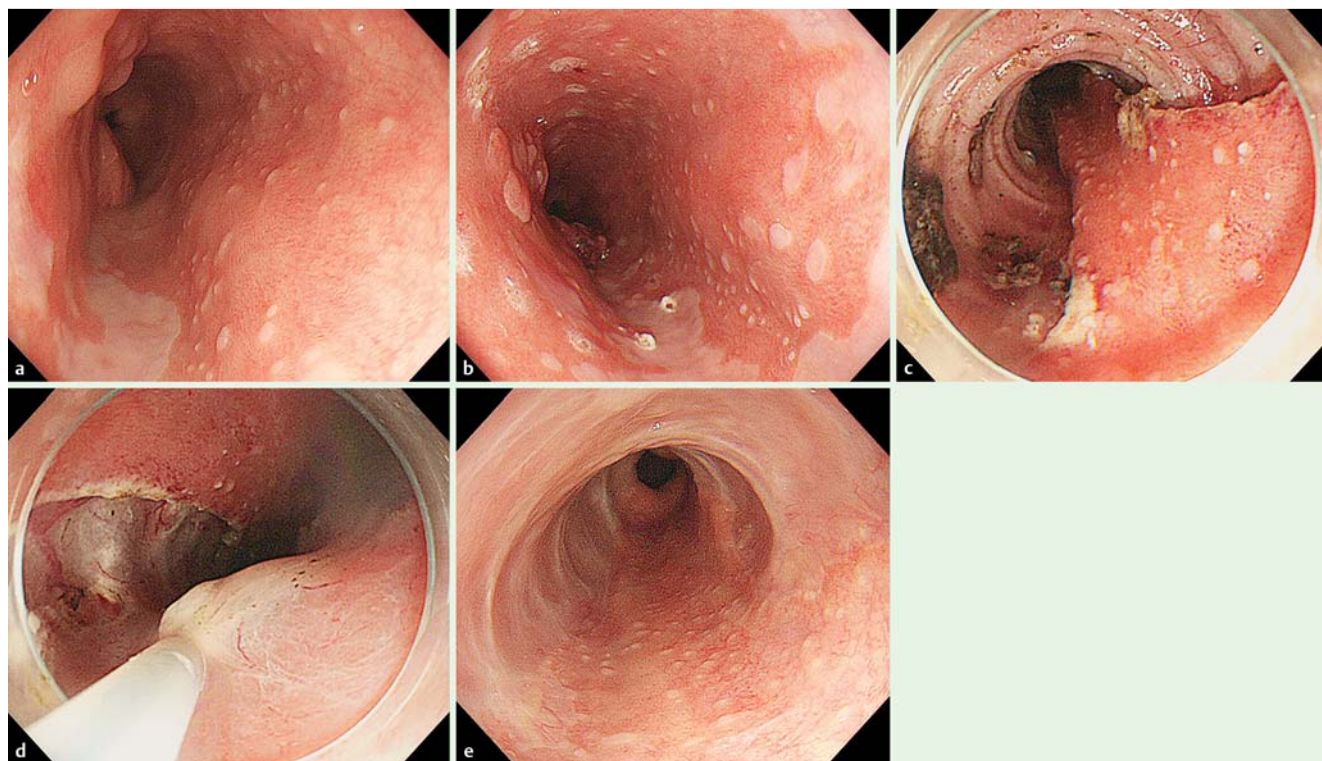

Fig. 1 a Superficial Barrett's cancer in the lower thoracic esophagus. Circumferential tumor extent ranges from 50% to 75%. b Marker dots are placed along the tumor margin. c Artificial ulcer after endoscopic submucosal dissection (ESD). d Triamcinolone is injected into the submucosal layer immediately after ESD. e No stricture has developed at 2 months after ESD.

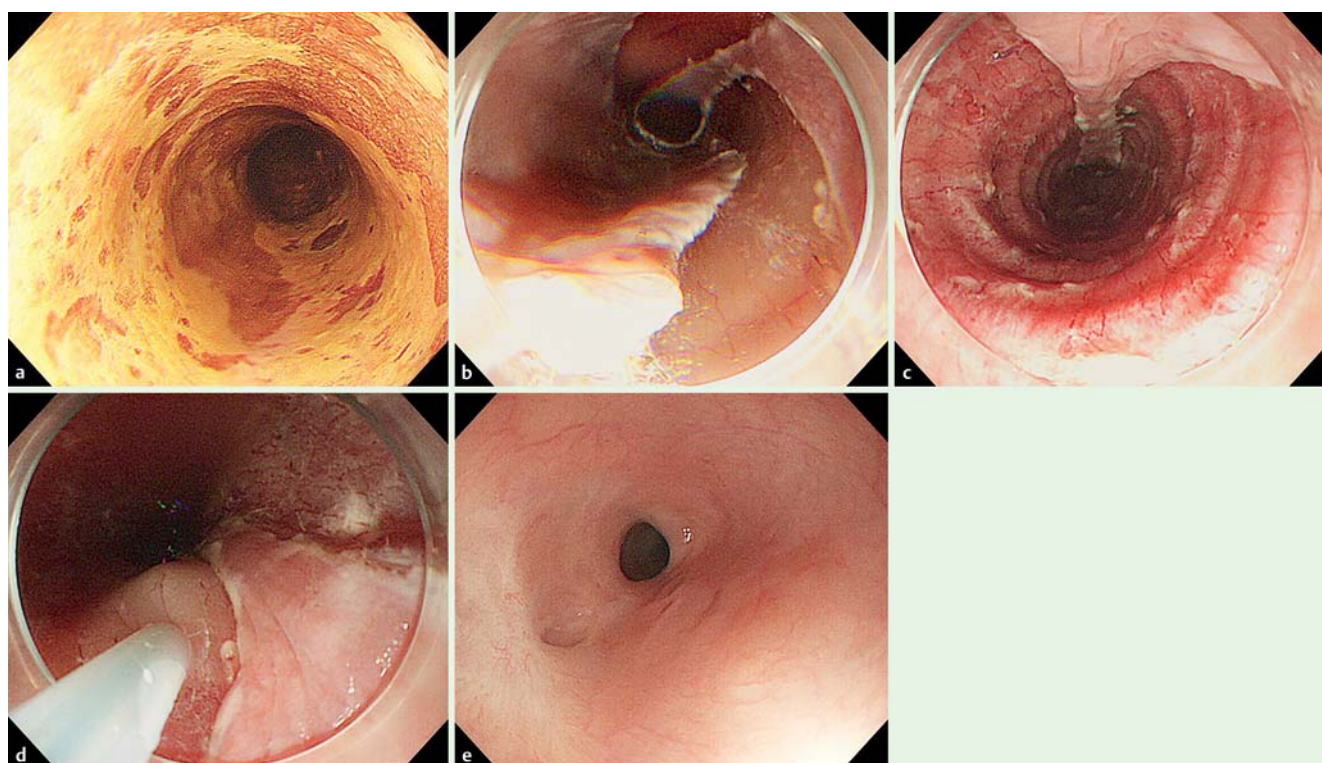

Fig. 2 a Superficial esophageal cancer in the upper thoracic esophagus. Circumferential tumor extent is greater than 75%. b Semicircular dissection during endoscopic submucosal dissection (ESD). c Artificial ulcer after ESD. d Triamcinolone is injected into the submucosal layer immediately after ESD. e Stricture has developed at 2 months after ESD.

	Refractory stricture		P value
	(+) (n=24)	(-) (n=103)	
Age, mean ± SD, y	68 ± 8	67 ± 8	0.438
Sex, male/female, n	22/2	90/13	0.558
Tumor location, n			0.254
Ce	2	2	
Ut, Mt, Lt	21	98	
EGJ	1	3	
Depth of invasion, n			0.838
T1a	20	84	
T1b	4	19	
Muscle exposure, n	5	22	0.995
History of radiation therapy, n	1	7	0.633
Tumor circumferential extent, n			0.001
> 1/2, ≤ 3/4	6	63	
> 3/4	18	40	
Tumor diameter, n			0.561
≤ 40 mm	5	21	
≤ 50 mm	6	37	
> 50 mm	13	45	
EBD sessions, median (range), n	7 (3–40)	0 (0–2)	<0.001

SD, standard deviation; Ce, cervical esophagus; Ut, upper thoracic; Mt, middle thoracic; Lt, lower thoracic; EGJ, esophagogastric junction; EBD, endoscopic balloon dilation.

Table 1 Characteristics of patients and lesions in a study of risk factors for esophageal stricture following endoscopic submucosal dissection.

Table 2 Predictors of risk for refractory stricture despite preventive steroid injection after endoscopic submucosal dissection.

Tumor circumferential extent	Adjusted OR (95% CI) ¹	P value
> 1/2, ≤ 3/4	Reference	
> 3/4	5.49 (1.91–15.84)	0.002

OR, odds ratio; CI, confidence interval.

¹ Adjusted for age, sex, history of radiation therapy, location of tumor, and tumor diameter.

were excluded because they underwent additional surgery after ESD, two because they were followed at another hospital, and three because they had a history of subtotal esophagectomy. The remaining 127 patients were included in the analysis. En bloc resection was achieved in all of the patients. The clinicopathologic features of the patients are shown in **Table 1**. The percentage of patients with a tumor circumferential extent greater than 75% was significantly higher in those with refractory stricture than in those without stricture ($P=0.001$). Multivariate analysis adjusted for age, sex, history of radiation therapy, tumor location, and tumor diameter showed that a tumor circumferential extent greater than 75% was an independent risk factor for refractory stricture (adjusted OR 5.49 [95%CI 1.91–15.84], $P=0.002$) (**Table 2**).

In subgroup analysis, resection of the whole circumference was performed in 12 patients, stricture occurred in 11 patients, and the median number of EBD sessions required to resolve stricture was 13 (range 0–40). When the patients were stratified in two

subgroups – whole circumferential resection and semicircular resection – multivariate analysis adjusted for age, sex, history of radiation therapy, tumor location, and tumor diameter showed that a whole circumferential resection was an independent risk factor for refractory stricture (adjusted OR 19.77 [95%CI 4.67–83.72], $P<0.001$).

Major adverse events occurred in 3 of the 127 patients (2.4%): perforation during the procedure in 2 patients and delayed perforation after EBD in 1 patient (**Table 3**). The patient with delayed perforation (case 3) underwent esophagectomy. He was a 60-year-old man in whom dysphagia developed 1 month after ESD. Initial EBD was successful, and a steroid (total amount of 100 mg of triamcinolone) was injected at the submucosal tear to avoid re-stricture. At 24 hours after EBD, the patient had chest pain and fever, and esophageal perforation was diagnosed by esophagogastroduodenoscopy. In addition, pneumomediastinum and periesophageal fluid collection were revealed by computed tomography. In the other patients with perforation, the perforation was diagnosed soon after EBD, and they were treated conservatively with fasting and antibiotics.

Discussion

We previously reported that intralesional steroid injection immediately after ESD was effective in preventing post-ESD stricture [6]. However, refractory stricture occurred in some patients, despite their having received steroid injections. In the current

Table 3 Adverse events related to endoscopic balloon dilation.

Case No.	Event	Age/sex	Tumor location	Depth of invasion	History of RT	Tumor circumferential extent	Tumor diameter, mm	EBDs before event, n
1	Perforation	76/M	Lt	LP	No	> 1/2, ≤ 3/4	35	1
2	Perforation	69/M	Mt	LP	No	> 3/4	50	0
3	Delayed perforation	60/M	Mt	LP	No	> 3/4	50	0

RT, radiation therapy; EBD, endoscopic balloon dilation; Lt, lower thoracic; Mt, middle thoracic; LP, lamina propria.

study, we found that a tumor circumferential extent greater than 75% was an independent risk factor for refractory stricture. A tumor location in the cervical esophagus is thought to be a risk factor for refractory stricture after ESD because of the variation in the esophageal luminal diameter, which is smaller in the upper esophagus than in the lower esophagus [8]. In our study, a tumor location in the cervical esophagus tended to be associated with refractory stricture. One of the reasons that this has not been confirmed as a significant risk factor for refractory stricture is because of the small number of patients who undergo ESD in the cervical esophagus. Radiation therapy of the esophagus is thought to be a risk factor for refractory stricture because radiation itself carries a risk for stricture [11]. In addition, it is difficult to inject steroids into the submucosal layer owing to post-radiation scar formation. However, an association between radiation therapy and refractory stricture has not been found.

The injection or oral administration of steroids to prevent stricture has been reported [5,6,9]. Scar formation is thought to be an integral part of wound healing, a process that involves inflammation, proliferation, and remodeling. Collagen is the major fibrous connective tissue protein and provides structural support in scars [12]. Steroids have been shown to attenuate the inflammatory process, reducing collagen and glycosaminoglycan synthesis as well as fibroblast proliferation, and promoting fibroblast degeneration and inhibition of growth [13]. The advantage of steroid injection over oral administration is the lower risk for adverse events. This is because the total amount of steroids is smaller and their effects are limited to the submucosal layer when they are injected rather than administered systemically by the oral route. In view of the initial daily dose of 30 mg and total dose of 1000 mg of prednisolone with this method, the potential risk for prednisolone-related adverse events, such as infection and diabetes mellitus, should be considered [14]. To reduce the total dose of steroids, Kataoka et al. developed short-period and low-dose steroid therapy, which was a modification of the original method of oral prednisolone therapy [15]. With their method, in which steroid therapy was administered for 3 weeks and the total steroid dose was 420 mg, the rate of stricture was reduced [15].

One of the disadvantages of steroid injection is the risk for delayed perforation [16]. If a steroid is injected into the muscle layer or deeper, the wall of the esophagus may become fragile. This leads to perforation because of the infiltration of inflammatory and granulation cells and insufficient fibrosis in the esophageal wall [17].

In our study, adverse events occurred in 3 patients: perforation in 2 patients and delayed perforation in 1 patient. The frequency of perforation related to EBD per patient was 5.9% (2/34). This result is similar to that in a previous report of esophageal perforation, 9.2% (7/76), in patients who received EBD for the treatment of esophageal strictures [18]. In our study, all of the adverse events occurred within 1 month. Adverse events occurred during initial EBD in 3 patients. Therefore, caution is required during initial EBD within 1 month after ESD followed by steroid injection because the wall of the esophagus may be fragile. The esophageal wall contains transmural inflammatory granulation tissue, with disruption of the proper muscle layer and the presence of inflammatory necrotic tissue on the surface of the ulcer bed, as shown in a porcine model [17].

Temporary stent placement is a treatment option to avoid stricture. Saito et al. reported biodegradable stent insertion in 7 patients within 2 to 3 days after ESD [19]. Some of the stents were

effective for preventing stricture, but spontaneous migration occurred between 10 and 21 days after placement. Although migrated stents are excreted with feces, the risk for gastrointestinal obstruction due to stent migration cannot be ignored.

Recently, another new method of preventing stricture was developed. In this sheet-shielding method, sheets of autologous cells collected from oral mucosal epithelium [20] or polyglycolic acid sheets (Neoveil; Gunze Co., Kyoto, Japan) with fibrin glue (Beriplast P 3-mL Combi-Set; CSL Behring Pharma, Tokyo, Japan) are endoscopically transplanted [21,22]. These methods appear to be promising because they are less invasive than steroid therapy and are expected to prevent post-ESD stricture. However, they are associated with problems of cost-effectiveness and technical difficulties involving sheet delivery systems.

This study has some limitations. It was retrospective. Additionally, the sample size was relatively small, which could have resulted in our failure to identify some other factors related to refractory stricture.

In conclusion, our data suggest that a tumor circumferential extent greater than 75% is an independent risk factor for refractory stricture despite steroid injection. To prevent refractory stricture, the development of more extensive interventions, such as injections with systemic steroids, a tissue-shielding method, and stent insertion, is warranted. In addition, the safety of steroid injections or EBD in patients with refractory stricture should be evaluated in a large number of cases.

Competing interests: None

References

- Oyama T, Tomori A, Hotta K et al. Endoscopic submucosal dissection of early esophageal cancer. *Clin Gastroenterol Hepatol* 2005; 3: S67–S70
- Ishihara R, Iishi H, Uedo N et al. Comparison of EMR and endoscopic submucosal dissection for en bloc resection of early esophageal cancers in Japan. *Gastrointest Endosc* 2008; 68: 1066–1072
- Yamashina T, Ishihara R, Nagai K et al. Long-term outcome and metastatic risk after endoscopic resection of superficial esophageal squamous cell carcinoma. *Am J Gastroenterol* 2013; 108: 544–551
- Katada C, Muto M, Manabe T et al. Esophageal stenosis after endoscopic mucosal resection of superficial esophageal lesions. *Gastrointest Endosc* 2003; 57: 165–169
- Hashimoto S, Kobayashi M, Takeuchi M et al. The efficacy of endoscopic triamcinolone injection for the prevention of esophageal stricture after endoscopic submucosal dissection. *Gastrointest Endosc* 2011; 74: 1389–1393
- Hanaoka N, Ishihara R, Takeuchi Y et al. Intralesional steroid injection to prevent stricture after endoscopic submucosal dissection for esophageal cancer: a controlled prospective study. *Endoscopy* 2012; 44: 1007–1011
- Ono S, Fujishiro M, Niimi K et al. Predictors of postoperative stricture after esophageal endoscopic submucosal dissection for superficial squamous cell neoplasms. *Endoscopy* 2009; 41: 661–665
- Mizuta H, Nishimori I, Kuratani Y et al. Predictive factors for esophageal stenosis after endoscopic submucosal dissection for superficial esophageal cancer. *Dis Esophagus* 2009; 22: 626–631
- Yamaguchi N, Isomoto H, Nakayama T et al. Usefulness of oral prednisolone in the treatment of esophageal stricture after endoscopic submucosal dissection for superficial esophageal squamous cell carcinoma. *Gastrointest Endosc* 2011; 73: 1115–1121
- Isomoto H, Yamaguchi N, Nakayama T et al. Management of esophageal stricture after complete circular endoscopic submucosal dissection for superficial esophageal squamous cell carcinoma. *BMC Gastroenterol* 2011; 11: 46
- Agarwalla A, Small AJ, Mendelson AH et al. Risk of recurrent or refractory strictures and outcome of endoscopic dilation for radiation-induced esophageal strictures. *Surg Endosc* 2015; 29: 1903–1912
- Ramage JJ Jr, Rumalla A, Baron TH et al. A prospective, randomized, double-blind, placebo-controlled trial of endoscopic steroid injection

- therapy for recalcitrant esophageal peptic strictures. *Am J Gastroenterol* 2005; 100: 2419–2425
- 13 *Jalali M, Bayat A*. Current use of steroids in management of abnormal raised skin scars. *Surgeon* 2007; 5: 175–180
 - 14 *Ishida T, Morita Y, Hoshi N* et al. Disseminated nocardiosis during systemic steroid therapy for the prevention of esophageal stricture after endoscopic submucosal dissection. *Dig Endosc* 2015; 27: 388–391
 - 15 *Kataoka M, Anzai S, Shirasaki T* et al. Efficacy of short period, low dose oral prednisolone for the prevention of stricture after circumferential endoscopic submucosal dissection (ESD) for esophageal cancer. *Endosc Int Open* 2015; 3: E113–E117
 - 16 *Oyama T*. Prevention of stricture after large esophageal endoscopic submucosal dissections. *Endoscopy* 2015; 47: 289–290
 - 17 *Nonaka K, Miyazawa M, Ban S* et al. Different healing process of esophageal large mucosal defects by endoscopic mucosal dissection between with and without steroid injection in an animal model. *BMC Gastroenterol* 2013; 13: 72
 - 18 *Takahashi H, Arimura Y, Okahara S* et al. Risk of perforation during dilation for esophageal strictures after endoscopic resection in patients with early squamous cell carcinoma. *Endoscopy* 2011; 43: 184–189
 - 19 *Saito Y, Tanaka T, Andoh A* et al. Usefulness of biodegradable stents constructed of poly-L-lactic acid monofilaments in patients with benign esophageal stenosis. *World J Gastroenterol* 2007; 13: 3977–3980
 - 20 *Ohki T, Yamato M, Ota M* et al. Prevention of esophageal stricture after endoscopic submucosal dissection using tissue-engineered cell sheets. *Gastroenterology* 2012; 143: 582–588
 - 21 *Iizuka T, Kikuchi D, Yamada A* et al. Polyglycolic acid sheet application to prevent esophageal stricture after endoscopic submucosal dissection for esophageal squamous cell carcinoma. *Endoscopy* 2015; 47: 341–344
 - 22 *Sakaguchi Y, Tsuji Y, Ano S* et al. Polyglycolic acid sheets with fibrin glue can prevent esophageal stricture after endoscopic submucosal dissection. *Endoscopy* 2015; 47: 336–340