

# Old Borders and New Horizons in Multimodality Imaging of Malignant Pleural Mesothelioma

Katharina Martini<sup>1,2</sup> Thomas Frauenfelder<sup>1,2</sup>

<sup>1</sup> University Hospital Zurich, Institute of Diagnostic and Interventional Radiology, Zurich, ZH, Switzerland

<sup>2</sup> University of Zurich, Faculty of Medicine Zurich, ZH, Switzerland

Address for correspondence Thomas Frauenfelder, MD, University Hospital Zurich, Institute of Diagnostic and Interventional Radiology, Rämistrasse 100, Zürich 8091, Switzerland (e-mail: thomas.frauenfelder@usz.ch).

Thorac Cardiovasc Surg 2022;70:677–683.

## Abstract

**Background** The purpose of this article is to describe the various imaging techniques involved in detection, staging, and preoperative planning in malignant pleural mesothelioma (MPM) focusing on new imaging modalities.

**Methods** For this purpose, first a brief summary of the etiology of MPM is given. Second, not only the commonly known, but also novel imaging modalities used in MPM will be discussed.

**Results** A wide range of imaging methods, from conventional chest radiography, through computed tomography and hybrid imaging to radiomics and artificial intelligence, can be used to evaluate MPM.

**Conclusion** Nowadays multimodality imaging is considered the cornerstone in MPM diagnosis and staging.

## Keywords

- ▶ imaging
- ▶ mesothelioma
- ▶ pleural disease
- ▶ tumor

## Introduction

Malignant pleural mesothelioma (MPM) is an aggressive tumor entity with a high mortality rate.<sup>1</sup> Since clinical manifestations of MPM comprising chest pain and dyspnea are rather nonspecific, imaging plays a major role in detection, diagnosis, and staging of MPM.<sup>2</sup> The tumor nodule metastasis (TNM) staging system together with tumor factors and patient demographics is used to determine patient outcome and prognosis. Different imaging modalities are used to plan individualized treatment strategies, and for decreasing morbidity and mortality in patients with MPM.<sup>3</sup>

In March 2017, a group of mesothelioma experts from the National Cancer Institute Thoracic Malignancy Steering Committee, the International Association for the Study of Lung Cancer, and the Mesothelioma Applied Research Foundation proposed a consensus statement on radiologic guidelines in mesothelioma imaging.<sup>4</sup> Even though MPM might be visible in conventional chest X-rays, imaging modalities typically used in the context of MPM include contrast-enhanced computed tomography (CT), magnetic resonance imaging (MRI), and positron emission tomography (PET) combined with CT (PET/CT).<sup>5</sup>

There is continuous active research in imaging and treatment of MPM and the clinical implementation of new and emerging imaging techniques are in steady evolution.

This article aims to describe the various imaging techniques involved in diagnosis, staging, and preoperative planning in MPM with a focus on emerging imaging techniques.

## Mesothelioma: Pathophysiology and Pathology

Mesothelioma is a malignant disease of the mesothelium mostly arising from the pleura (~90%).<sup>6</sup>

In most cases, MPM occurs after asbestos exposure, with latency periods of several decades, although it can also be triggered by prior radiation therapy.<sup>3,7,8</sup> Asbestos particles deposit in the bronchi and alveoli and lead to chronic inflammation and subsequently to lung parenchyma remodeling with an increased risk of chronic bronchitis, chronic obstructive pulmonary disease, fibrotic changes, and lately the development of MPM. The gross pathologic finding in lungs after asbestos exposure is focal pleural thickening (the so-called pleural plaques) which first appears 20 to 30 years

received

January 28, 2021

accepted after revision

March 8, 2021

published online

June 1, 2021

© 2021, Thieme. All rights reserved.

Georg Thieme Verlag KG,

Rüdigerstraße 14,

70469 Stuttgart, Germany

DOI <https://doi.org/>

10.1055/s-0041-1728714.

ISSN 0171-6425.

after the first exposure. In imaging, the plaques appear as focal thickening of less than 1 cm in the parietal pleura. Typically, the visceral pleura is not affected. Of note, pleural calcified or noncalcified plaques are only a hint of previous asbestos exposure but are not considered as neoplasm.<sup>9</sup>

There are three different histologic subtypes of mesothelioma: epithelioid, sarcomatoid, and biphasic.<sup>10</sup> Each histologic type of mesothelioma has its own unique characteristics and varies in treatment response. Epithelioid mesothelioma is the most common type of mesothelioma, accounting for 70% of cases. Simultaneously, it is also the histologic type with the best treatment outcomes. Sarcomatoid mesothelioma is the histologic type with the most dismal prognosis due to its poor treatment response. It is luckily also the rarest form of mesothelioma occurring in 7 to 20% of cases.<sup>10</sup> In biphasic mesothelioma, both epithelioid and sarcomatoid cells are present. It is the second most common form of mesothelioma, occurring in 20 to 35% of cases. Simultaneously, it is the most common type of MPM. The prognosis for biphasic mesothelioma depends upon the proportion of epithelioid versus sarcomatoid cells.<sup>10</sup>

Histology is not only essential to define different treatment options and for outlining prognoses and life expectations; the different subtypes might also impact imaging in terms of contrast agent kinetics and last but not least for artificial intelligence algorithms.

## Imaging of Malignant Pleural Mesothelioma: A Multimodality Approach

The radiological appearance of MPM is nonspecific and ranges from pleural effusion in early stages to circumferential, lobulated pleural thickening and pleural masses in advanced stages. The tumor can extend into adjacent structures along multiple planes and can have focal chest wall or mediastinal invasion already at the time of presentation. In more advanced stages, the tumor may invade the chest wall, mediastinum and mediastinal structures, pericardium and diaphragm, or metastasize to the lymph nodes, contralateral pleura, bones, lungs, or other distant sites. In cases where the involved hemithorax is significantly contracted with evidence of retraction of ribs, diffuse endothoracic fascial invasion is present, usually rendering these cases inoperable.<sup>4</sup>

To evaluate the disease stage, a multimodality approach is needed to determine resectability and assignment of therapy.

## Traditional Imaging in Malignant Pleural Mesothelioma

### Conventional Radiography

Conventional chest radiography (CXR) is pathologic in advanced disease, showing unilateral pleural effusion, with ipsilateral volume loss and pleural thickening. In less advanced cases, the sensitivity of CXR in detecting MPM is low. CXR plays a role in early stages to suspect the disease when the following radiographic rather nonspecific features are present<sup>11</sup>: drug-resistant unilateral pleural effusion, unilateral lobulated pleural thickening with or without thickening of the pleural



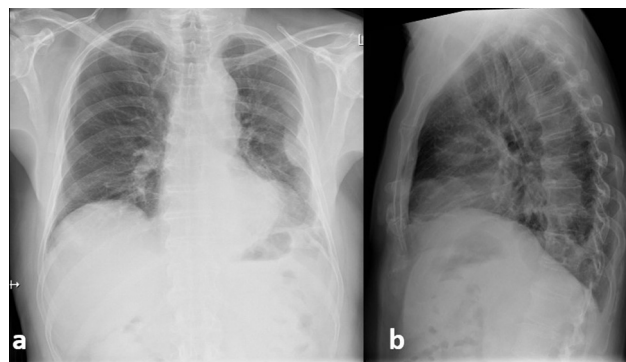

**Fig. 1** Conventional chest radiograph of a 58-year-old male patient with malignant pleural mesothelioma showing drug-resistant unilateral pleural effusion, unilateral left-sided lobulated pleural thickening, multiple peripherally distributed intrathoracic masses, and discrete loss of volume in the ipsilateral hemithorax.

fissures, and multiple peripherally distributed intrathoracic masses. The key point is that pleural effusion is not associated with contralateral mediastinal shift. Due to the restrictive action of the pleural tumor rind, there will be ipsilateral volume loss and retraction of the thoracic cage, narrowing of the intercostal spaces, elevation of the hemidiaphragm, and shift of the mediastinum toward the affected side (► **Fig. 1**).<sup>9</sup>

To better depict the extent, amount and distribution of MPM chest CT with intravenous contrast agent should be performed.

### Computed Tomography

CT with intravenous contrast agent is the cornerstone in MPM imaging and is used to assess both baseline disease and response to therapy. CT for follow-up of patients with MPM is usually performed every 3 to 4 months in the first year of follow-up if no recurrence is suspected. After the first year, imaging intervals are defined individually for each patient.<sup>12</sup> Typically, the following characteristic features are evident<sup>11</sup>: circumferential pleural thickening, nodular or lobular thickening of the mediastinal pleura, infiltration of the chest wall, mediastinal and pericardial infiltration, and presence of lymphadenopathy in extrapleural fat tissues (► **Fig. 2**). Further, benign calcified or noncalcified plaques may be present. Rib destruction can be seen in advanced stages of bulky MPM. Of note, pleural effusion is rather unspecific; however, 30 to 80% of patients will show unilateral pleural effusion in early-stage disease, masking the underlying neoplasia.<sup>13,14</sup> Therefore, therapy-resistant pleural effusion must alert the treating physician, especially in patients with a history of asbestos exposure. Features which can help to discriminate neoplastic from benign pleural changes include (1) circumferential thickening of the pleura, (2) nodular thickening of the pleura, (3) parietal thickening of the pleura more than 1 cm, an especially (4) the involvement of the mediastinal pleura.<sup>15</sup> Discriminating MPM from other neoplastic causes of pleural changes remains challenging.

On CT, MPM has a similar tissue attenuation to surrounding structures such as muscular tissue, the diaphragm and pericardium, as well as complex pleural effusions, which makes the differentiation of MPM from surrounding structures sometimes

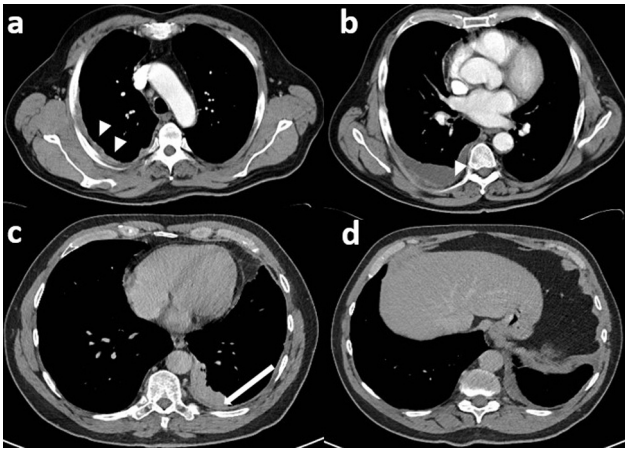

**Fig. 2** (a, b) 64-year-old male patient with right-sided malignant pleural mesothelioma. The tumor is configured circumferential, or rind-like along the right thoracic pleural surface (white arrow heads) in contrast to (c) and (d), where the tumor manifestation is more nodular or mass-like (arrow) in this 72-year-old male patient with asbestos exposure 25 years previous to tumor manifestation.

challenging<sup>16,17</sup> (→ Fig. 3). Furthermore, the diagnostic accuracy of CT for N-staging is with approximately 50% rather low.

### Magnetic Resonance Imaging

Although thoracic MRI is not routinely used to evaluate MPM, the modality has its strengths in the evaluation of suspected chest wall or diaphragmatic infiltration, or in patients in whom iodinated contrast agents are contraindicated.<sup>3</sup> MRI performs better than CT in detecting infiltration of the chest wall, mediastinal and nervous structures (such as the brachial plexus), and invasion of the peritoneum. MRI is generally reserved for surgical candidates to guide treatment/surgery



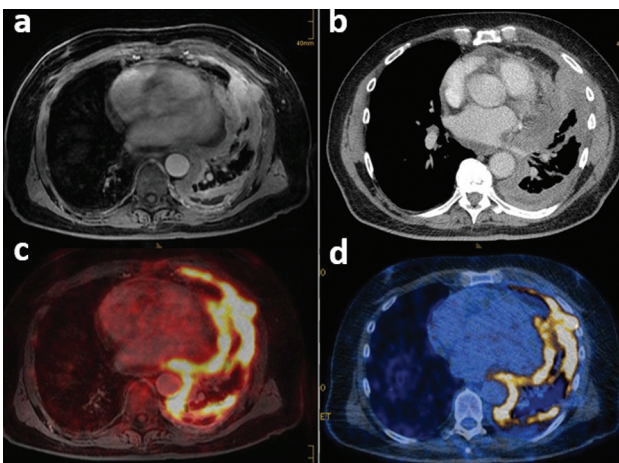

**Fig. 3** 67-year-old female patient with left-sided malignant pleural mesothelioma with chest wall invasion. While in (a) MR and (c) PET/MR, it can be nicely appreciated that the intercostal muscles are invaded by the tumor; (b) on CT manifestations of MPM have a similar tissue attenuation to the intercostal muscles and the tumor is not distinguishable from the muscular tissue. In (d) PET/CT, the intercostal FDG uptake gives a hint for the presence of chest wall infiltration. CT, computed tomography; MR, magnetic resonance; PET, positron emission tomography.

planning. Further, MRI signal is useful in the distinction of MPM from benign pleural fibrous plaque.<sup>9</sup>

Additionally, current data show that diffusion-weighted imaging (DWI) allows for patient-tailored care in MPM: the functional imaging capabilities of MRI through DWI are used to estimate tumor volume and parameters of the tumor pixel-value histogram in an attempt to discriminate between long- and short-term overall survivors.<sup>18</sup>

Even though MRI does have superior soft tissue contrast compared with CT, subtle local invasion can still be challenging to diagnose.

### PET/CT

In the last years, 18-fluorodeoxyglucose positron-emission tomography CT (<sup>18</sup>F-FDG-PET/CT) has become an integrated part of diagnosis and especially preoperative imaging and staging of MPM,<sup>19</sup> especially in cases where aggressive surgical resection is being considered. <sup>18</sup>F-FDG-PET/CT adds information about the biochemical activity of the tumor and is very useful in the investigation for extra-thoracic lymphadenopathy and metastatic disease.<sup>3,19,20</sup> Further, <sup>18</sup>F-FDG-PET/CT allows for discrimination of MPM from fibrous pathology in most cases. Although <sup>18</sup>F-FDG-PET/CT has shown to have a higher sensitivity and lower interobserver variability for clinical intra-thoracic staging of MPM compared with CT, it underestimates the tumor stage, especially regarding T-stage.<sup>21</sup>

## Advanced Imaging in Malignant Pleural Mesothelioma

### Contrast Agent Kinetics in MPM

Contrast enhancement of neoplastic tissue in CT or MRI has the ability to provide information on tumor vascularity. However, attention has to be paid to the imaging delay after the administration of contrast agent. Recent research has shown that the normally used time delay between contrast medium administration and start of image acquisition might not be sufficient to capture contrast phases optimal for MPM assessment. Patel et al<sup>22,23</sup> showed that enhancement of MPM at the conventional time delay of 40 to 60 seconds did not represent the maximal enhancement. In fact, the group estimated that the peak tumor enhancement occurs at 280 seconds following intravenous (IV) contrast injection (→ Fig. 4). Improved tumor enhancement leads to an improved tumor-tissue contrast and therefore increases the accuracy in staging and therapy response assessment of MPM. Therefore, postcontrast phase imaging for the evaluation of MPM should be acquired at a time delay longer than typically employed in routine clinical imaging.

### Volumetric Assessment in MPM

In the last years, the European Organization for Research and Treatment of Cancer and the Cancer and Leukemia Group B have found several prognostic factors in patients with MPM<sup>24,25</sup>: worse prognosis was associated with not only clinical parameters, advanced stage (stage IV), and metabolic activity, but with tumor volume. Tumor volume measurement has been shown to be a promising, quantitative tool for



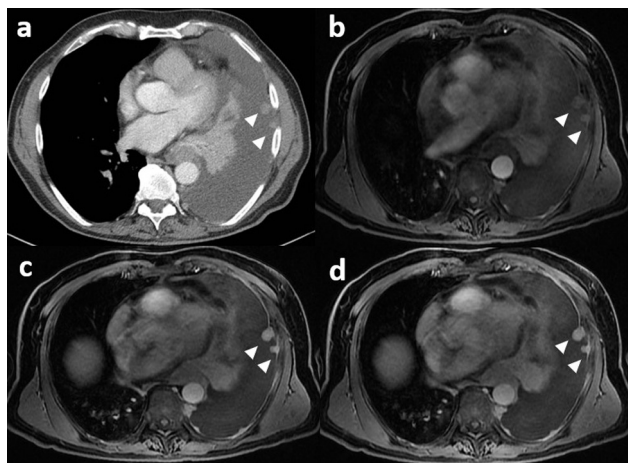

**Fig. 4** 65-year-old male patient with left-sided malignant pleural mesothelioma and pleural effusion. In (a) CT the nodular pleural tumor manifestation is of the same attenuation as the adjacent intercostal muscle. Same goes for the (b) T1-weighted MRI with fat saturation obtained 60 seconds after IV contrast administration. Panels (c) and (d), which were acquired at 120 seconds and 280 seconds after contrast administration, respectively, show a perfect distinction of the enhancing nodular mesothelioma manifestation from the intercostal musculature as well as from the surrounding pleural effusion.

the assessment of MPM tumor burden with prognostic significance<sup>26–28</sup>: it has been shown that tumor volumes of greater than 500 cm<sup>3</sup> were associated with reduced overall survival. Tumor volume can be assessed on CT, PET/CT, or MRI performed for staging or therapy planning purposes without the need of the acquisition of additional images. Tumor volume quantification can be easily performed with commercially available postprocessing tools. Further, volumetric approaches have also been proposed to monitor therapy response.<sup>29</sup>

Before tumor volumetry can be incorporated as an integral part into the clinical staging algorithm, further validation of the role of tumor volumetry is required. Until that, modified RECIST remains the standard for the quantification of MPM in clinical practice, mostly due to its favorable prediction of patient survival and its existing wide acceptance.<sup>30</sup>

### PET/MR

Similar to PET/CT, also the interest to integrate MR with PET imaging has increased over the last years due to the superior soft tissue contrast reported for MRI.<sup>31</sup> Nonetheless, to date only a few studies in selected indications have evaluated the feasibility of PET/MR.<sup>8,32–34</sup> PET/MR may facilitate the discrimination of structures located in proximity to each other (for example discriminating lymph nodes from adjacent pleura). Especially in these locations, it is often difficult to distinguish to which structure the FDG-positive signal is related to (→ Fig. 3).<sup>34</sup>

### Metabolic Tumor Volume and Total Lesion Glycolysis

It has been shown that the level of FDG uptake as a surrogate for metabolic activity is associated with median time to tumor progression and survival: while MPM shows a signifi-

cantly higher FDG uptake than benign lesions, higher FDG uptake indicates a shorter survival time.<sup>35,36</sup>

Further, metabolic <sup>18</sup>F-FDG-PET/CT has been proposed as an alternative technique for response evaluation in MPM.<sup>37</sup> Standard uptake value (SUV<sub>max</sub>), tumor volume (PETvol), and tumor lesion glycolysis (TLG) can be evaluated. TLG constitutes SUV<sub>mean</sub> times PETvol, and thus represents a combined metabolic-morphologic tumor burden parameter. Veit-Haibach et al,<sup>37</sup> for example, evaluated MPM patients after three cycles of therapy with pemetrexed and platinum-based chemotherapy and could show that both TLG and PETvol measurements were predictive of overall survival. Zucali et al<sup>38</sup> found that percentage changes from baseline and at interim FDG-PET of SUV<sub>max</sub> ( $\Delta$ SUV) and TLG ( $\Delta$ TLG) in patients receiving pemetrexed-based chemotherapy are prognostic of treatment outcome and patient response. Interestingly, neither  $\Delta$ SUV nor  $\Delta$ TLG showed similar association with survival outcomes in patients treated with pleurodesis.<sup>38</sup>

### Radiomics in Mesothelioma

In the last years, radiomics has continuously gained importance in the field of radiology and radiologic imaging and showed promising results in prognosis and diagnosis of various diseases, especially malignancies.<sup>39</sup>

The poor survival rate of MPM necessitates a correct differentiation from other etiologies such as hyperplastic mesothelium and metastatic disease.<sup>40</sup> Studies evaluating radiomic and texture features of pleural plaques showed that quantitative textural and shape analysis might help to discriminate neoplastic from benign lesions: Pena et al, for example, evaluated radiomics, texture, and shape analysis to MR and CT images of pleural disease to assess their ability to distinguish benign from malignant lesions, using histopathology as the reference standard.<sup>41</sup> The group could show that radiomics is able to distinguish benign from malignant lesions on contrast-enhanced CT and MR.

Radiomics has the potential to become a major player in patient management: subjects with higher risk for invasive diagnostic procedures who demonstrate radiomic features, suggesting a benign lesion could be selected to undergo follow-up imaging rather than biopsy.<sup>41,42</sup>

### Staging and Evaluation of Therapy Response

#### Staging

To evaluate the treatment options and to achieve the best clinical outcomes, accurate tumor staging and characterization of therapy response are important. In 1994, the first widely accepted TNM classification for MPM was published by the International Mesothelioma Interest Group.<sup>43</sup> This classification has gone through several important revisions, being now in the eighth edition.<sup>44</sup> For the clinical staging of MPM, different imaging techniques are used: beside contrast-enhanced CT, PET/CT is used to exclude metastases located outside the thorax or to prove that lymph node metastases are present.

Different TNM stages are used to divide patients into different disease stages (→ Table 1).<sup>44</sup>

**Table 1** Stage grouping for eighth edition.

Stage	Stage grouping		
	T	N	M
I			
IA	T1	N0	M0
IB	T2, 3	N0	M0
II	T1, 2	N1	M0
III			
IIIA	T3	N1	M0
IIIB	T1–3	N2	M0
IV	T4	N0–2	M0
	Any T	Any N	M1

Note: Detailed information on the imaging characteristics of the different stages of malignant pleural mesothelioma can be found in the eighth tumor nodule metastasis (TNM) classification for malignant pleural mesothelioma.<sup>44</sup>

### Evaluation of Therapy Response

Conventional response criteria are CT-based and constitute normally in measuring size changes of tumor lesion. These criteria are difficult to apply to MPM due to its unique pattern of growth, not producing conventional spherical lesions with bidimensionally measurable diameters.<sup>29</sup> Thus, World Health Organization criteria are poorly suited to evaluate treatment response in MPM, as they were principally developed to assess bidimensionally measurable disease. Modified RECIST criteria have been introduced to address the growth pattern and therapy response in MPM and can be used either with CT or MRI.<sup>29</sup> The process involves measurements of tumor thickness perpendicular to the chest wall or mediastinum obtained at defined locations within the thorax.<sup>45</sup> Further, Plathow et al<sup>29</sup> found evidence that therapy response can be evaluated at a very early stage of chemotherapy. This would be beneficial in individualizing therapy responders early, and preventing useless chemotherapy and its side effects in nonresponders.<sup>29</sup>

### Role of Surgery and Surgical Approach

Surgical techniques are used for either (1) diagnosis confirmation or (2) treatment.

Since the appearance of MPM on imaging is relatively unspecific and the discrimination between benign and neoplastic pleural changes can be tricky, tissue sampling for diagnosis confirmation is required.<sup>13,14</sup> This can be done by (1) thoracoscopy or by (2) CT- or ultrasound-guided core needle biopsy if the masses are accessible and large enough (i.e., bulky disease). In cases, where MPM is suspected clinically or radiologically, the diagnostic accuracy of thoracoscopy exceeds 90%. The complication rate of thoracoscopy, in contrast, is with less than 10% of cases, reported to be very low.

In contrast to this, the sensitivity of percutaneous CT or ultrasound-guided core needle biopsy is between 50 and 85%—and so lower than in thoracoscopy. Therefore, ultrasound or CT-guided biopsy is normally not used for definitive

diagnosis of MPM, except in individuals who are not suitable for thoracoscopy.<sup>12</sup>

In the last decades, various surgical techniques have been advocated in MPM. The main goal of surgery is a macroscopic complete resection and currently there are two surgical techniques with a curative intent: (1) the extrapleural pneumonectomy (EPP) which consists of an en-bloc resection of the lung, pleura, pericardium, and diaphragm and (2) pleurectomy/decortication (P/D), a lung-sparing surgery. At first P/D was considered only if the situation was palliative, but during the last decades, the role of P/D has changed and the technique has gained an important position in MPM treatment.<sup>12</sup> Recent studies have shown that while survival time after extrapleural EPP and P/D is similar, the mortality and morbidity after EPP is higher than after P/D.<sup>12</sup> Of note, individuals undergoing P/D seem to have better options for additional therapies after surgery, in case of MPM recurrence. Further, individuals undergoing P/D have higher survival rates.<sup>12</sup> P/D is very promising, in cases where a macroscopic complete resection can be achieved. In cases of expanded tumor manifestation with invasion of lung parenchyma, a complete macroscopic resection seems to be only feasible in the form of an EPP. Even though there is no treatment recommendation standardized for MPM, it is generally accepted that a monotherapy alone is insufficient for this aggressive tumor. Most of the centers combine macroscopic complete resection with a neoadjuvant or adjuvant chemotherapy with cisplatin and pemetrexed.<sup>46</sup>

### Risk Assessment and Screening for MPM

Since clinical manifestations are relatively nonspecific, diagnosis of MPM is made relatively late and patients are often found at advanced disease stages<sup>2</sup> with consecutive high mortality rates.<sup>1</sup> Around 80% of MPM occur in individuals with a history of asbestos exposure; the lifetime risk for the development of MPM in asbestos workers is 10%. As the population at risk is relatively well defined and early-stage disease is potentially curable, screening for asbestos-related disease with low-dose CT was considered in the literature. However, two main reasons make MPM screening difficult: (1) early signs such as pleural effusion are rather nonspecific and calcified or noncalcified pleural plaques are indicators of asbestos exposure but not of neoplastic pathology,<sup>47</sup> and (2) MPM is a fast-growing tumor with a high mortality rate within short time which would make very short screening intervals necessary. Because of this, even if the main risk factor is well known it is difficult to elaborate a suitable screening protocol.

Of note, studies have shown that patients exposed to asbestos have not only higher risk for developing MPM but also for developing lung cancer, and the risk for developing lung cancer is higher than that for MPM.<sup>48</sup>

### Future Prospects

Differentiating benign from malignant pleural changes remains one of the biggest issues in MPM imaging. There are several approaches in research used to assess pleural

plaques with the aim to get a better understanding of the features, which suggest malignancy.

Dynamic contrast-enhanced CT is an imaging strategy in which a selected lesion is scanned at multiple time points after IV contrast injection. The dynamic tissue enhancement reveals information on tissue vascularity and perfusion. These parameters have been shown to not only being useful in the assessment of therapy response, but can also give hints on tumor histology in different malignancies.<sup>49,50</sup> It is hoped that the same approach can also be useful for MPM evaluation and preliminary studies could already show promising initial results.<sup>51</sup>

Another approach for tissue characterization and perfusion evaluation is dual-energy CT (DE-CT) scanning where iodine concentration in tissue can be quantified. Measurement of iodine concentration has been shown to improve CT specificity and sensitivity for differentiating between malignant and benign tissues in several tumor entities, including those metastasizing to the pleura.<sup>52</sup> The downside of the technique is that a special DE scanner is needed for image acquisition.

Finally, with the introduction of photon-counting CT we will have another promising technique for tissue characterization, with which we might be able in the future to better characterize pleural lesions.<sup>53</sup>

Currently, these promising techniques are evaluated in clinical studies; however, to date there is not enough evidence to recommend them for routine clinical use in MPM.

## Conclusion

Several imaging techniques are used in the diagnosing, staging, and follow-up of MPM. Each of them has its strengths and weaknesses. Therefore, a combined use is important in determining optimal treatment options for patients with MPM. Dynamic contrast-enhanced CT is the imaging modality of choice for imaging diagnosis, staging, and follow-up. Contrast enhancement in MRI provides additional information before surgical treatment, concerning chest wall invasion and mediastinal and nervous structures. PET/CT is better than CT and MRI in the assessment of lymph node involvement and for the investigation of metastatic disease. New evolving postprocessing methods, like volume-rendering or texture analysis will further enhance a patient-specific treatment strategy.

### Conflict of Interest

None.

## References

- 1 Tsao AS, Wistuba I, Roth JA, Kindler HL. Malignant pleural mesothelioma. *J Clin Oncol* 2009;27(12):2081–2090
- 2 Falaschi F, Romei C, Fiorini S, et al. Imaging of malignant pleural mesothelioma: is it possible a screening or early diagnosis program?—a systematic review about the use of screening programs in a population of asbestos exposed workers *J Thorac Dis* 2017;10(Suppl 2):S262–S268
- 3 Nickell LT Jr, Lichtenberger JP III, Khorashadi L, Abbott GF, Carter BW. Multimodality imaging for characterization, classification, and staging of malignant pleural mesothelioma. *Radiographics* 2014;34(06):1692–1706
- 4 Gill RR, Tsao AS, Kindler HL, et al. Radiologic considerations and standardization of malignant pleural mesothelioma imaging within clinical trials: Consensus Statement from the NCI Thoracic Malignancy Steering Committee - International Association for the Study of Lung Cancer - Mesothelioma Applied Research Foundation Clinical Trials Planning Meeting. *J Thorac Oncol* 2019;14(10):1718–1731
- 5 Sinha S, Swift AJ, Kamil MA, et al. The role of imaging in malignant pleural mesothelioma: an update after the 2018 BTS guidelines. *Clin Radiol* 2020;75(06):423–432
- 6 Dynes MC, White EM, Fry WA, Ghahremani GG. Imaging manifestations of pleural tumors. *Radiographics* 1992;12(06):1191–1201
- 7 Craighead JE. Current pathogenetic concepts of diffuse malignant mesothelioma. *Hum Pathol* 1987;18(06):544–557
- 8 Wang ZJ, Reddy GP, Gotway MB, et al. Malignant pleural mesothelioma: evaluation with CT, MR imaging, and PET. *Radiographics* 2004;24(01):105–119
- 9 Bonomo L, Feragalli B, Sacco R, Merlino B, Storto ML. Malignant pleural disease. *Eur J Radiol* 2000;34(02):98–118
- 10 Travis WD, Brambilla E, Burke AP, Marx A, Nicholson AG. Introduction to The 2015 World Health Organization Classification of Tumors of the Lung, Pleura, Thymus, and Heart. *J Thorac Oncol* 2015;10(09):1240–1242
- 11 Miller A, Widman SA, Miller JA, Manowitz A, Markowitz SB. Comparison of x-ray films and low-dose computed tomographic scans: demonstration of asbestos-related changes in 2760 nuclear weapons workers screened for lung cancer. *J Occup Environ Med* 2013;55(07):741–745
- 12 Ricciardi S, Cardillo G, Zirafa CC, et al. Surgery for malignant pleural mesothelioma: an international guidelines review. *J Thorac Dis* 2018;10(Suppl 2):S285–S292
- 13 Alexander E, Clark RA, Colley DP, Mitchell SE. CT of malignant pleural mesothelioma. *AJR Am J Roentgenol* 1981;137(02):287–291
- 14 Miller BH, Rosado-de-Christenson ML, Mason AC, Fleming MV, White CC, Krasna MJ. From the archives of the AFIP. Malignant pleural mesothelioma: radiologic-pathologic correlation. *Radiographics* 1996;16(03):613–644
- 15 Leung AN, Müller NL, Miller RR. CT in differential diagnosis of diffuse pleural disease. *AJR Am J Roentgenol* 1990;154(03):487–492
- 16 Corson N, Sensakovic WF, Straus C, Starkey A, Armato SG III. Characterization of mesothelioma and tissues present in contrast-enhanced thoracic CT scans. *Med Phys* 2011;38(02):942–947
- 17 Heelan RT, Rusch VW, Begg CB, Panicek DM, Caravelli JF, Eisen C. Staging of malignant pleural mesothelioma: comparison of CT and MR imaging. *AJR Am J Roentgenol* 1999;172(04):1039–1047
- 18 Armato SG III, Blyth KG, Keating JJ, et al. Imaging in pleural mesothelioma: a review of the 13th International Conference of the International Mesothelioma Interest Group. *Lung Cancer* 2016;101:48–58
- 19 Lococo F, Rena O, Torricelli F, et al. 18F-fluorodeoxyglucose positron emission tomography in malignant pleural mesothelioma: diagnostic and prognostic performance and its correlation to pathological results. *Interact Cardiovasc Thorac Surg* 2020;30(04):593–596
- 20 Marom EM, Erasmus JJ, Pass HI, Patz EF Jr. The role of imaging in malignant pleural mesothelioma. *Semin Oncol* 2002;29(01):26–35
- 21 Frauenfelder T, Kestenholz P, Hunziker R, et al. Use of computed tomography and positron emission tomography/computed tomography for staging of local extent in patients with malignant pleural mesothelioma. *J Comput Assist Tomogr* 2015;39(02):160–165

- 22 Patel AM, Berger I, Wileyto EP, et al. The value of delayed phase enhanced imaging in malignant pleural mesothelioma. *J Thorac Dis* 2017;9(08):2344–2349
- 23 Patel A, Roshkovan L, McNulty S, et al. Delayed-phase enhancement for evaluation of malignant pleural mesothelioma on computed tomography: a prospective cohort study. *Clin Lung Cancer* 2020;S1525-7304(20):30184-4
- 24 Curran D, Sahnoud T, Therasse P, van Meerbeeck J, Postmus PE, Giaccone G. Prognostic factors in patients with pleural mesothelioma: the European Organization for Research and Treatment of Cancer experience. *J Clin Oncol* 1998;16(01):145–152
- 25 Herndon JE, Green MR, Chahinian AP, Corson JM, Suzuki Y, Vogelzang NJ. Factors predictive of survival among 337 patients with mesothelioma treated between 1984 and 1994 by the Cancer and Leukemia Group B. *Chest* 1998;113(03):723–731
- 26 Murphy DJ, Gill RR. Volumetric assessment in malignant pleural mesothelioma. *Ann Transl Med* 2017;5(11):241
- 27 Frauenfelder T, Tutic M, Weder W, et al. Volumetry: an alternative to assess therapy response for malignant pleural mesothelioma? *Eur Respir J* 2011;38(01):162–168
- 28 Proto C, Signorelli D, Mallone S, et al. The prognostic role of TNM staging compared with tumor volume and number of pleural sites in malignant pleural mesothelioma. *Clin Lung Cancer* 2019;20(06):e652–e660
- 29 Plathow C, Klopp M, Thieke C, et al. Therapy response in malignant pleural mesothelioma—role of MRI using RECIST, modified RECIST and volumetric approaches in comparison with CT. *Eur Radiol* 2008;18(08):1635–1643
- 30 Chen M, Helm E, Joshi N, Gleeson F, Brady M. Computer-aided volumetric assessment of malignant pleural mesothelioma on CT using a random walk-based method. *Int J CARS* 2017;12(04):529–538
- 31 Appenzeller P, Mader C, Huellner MW, et al. PET/CT versus body coil PET/MRI: how low can you go? *Insights Imaging* 2013;4(04):481–490
- 32 Antoch G, Vogt FM, Freudenberg LS, et al. Whole-body dual-modality PET/CT and whole-body MRI for tumor staging in oncology. *JAMA* 2003;290(24):3199–3206
- 33 Huellner MW, Appenzeller P, Kuhn FP, et al. Whole-body nonenhanced PET/MR versus PET/CT in the staging and restaging of cancers: preliminary observations. *Radiology* 2014;273(03):859–869
- 34 Martini K, Meier A, Opitz I, et al. Diagnostic accuracy of sequential co-registered PET+MR in comparison to PET/CT in local thoracic staging of malignant pleural mesothelioma. *Lung Cancer* 2016;94:40–45
- 35 Yildirim H, Metintas M, Entok E, et al. Clinical value of fluorodeoxyglucose-positron emission tomography/computed tomography in differentiation of malignant mesothelioma from asbestos-related benign pleural disease: an observational pilot study. *J Thorac Oncol* 2009;4(12):1480–1484
- 36 Lim JH, Choi JY, Im Y, et al. Prognostic value of SUVmax on 18F-fluorodeoxyglucose PET/CT scan in patients with malignant pleural mesothelioma. *PLoS One* 2020;15(02):e0229299
- 37 Veit-Haibach P, Schaefer NG, Steinert HC, Soyka JD, Seifert B, Stahel RA. Combined FDG-PET/CT in response evaluation of malignant pleural mesothelioma. *Lung Cancer* 2010;67(03):311–317
- 38 Zucali PA, Lopci E, Ceresoli GL, et al. Prognostic and predictive role of [<sup>18</sup>F]fluorodeoxyglucose positron emission tomography (FDG-PET) in patients with unresectable malignant pleural mesothelioma (MPM) treated with up-front pemetrexed-based chemotherapy. *Cancer Med* 2017;6(10):2287–2296
- 39 Choudhury A. Predicting cancer using supervised machine learning: Mesothelioma. *Technol Health Care* 2021;29(01):45–58
- 40 Weyn B, Van De Wouwer G, Koprowski M, et al. Value of morphometry, texture analysis, densitometry, and histometry in the differential diagnosis and prognosis of malignant mesothelioma. *J Pathol* 1999;189(04):581–589
- 41 Pena E, Ojiaku M, Inacio JR, et al. Can CT and MR shape and textural features differentiate benign versus malignant pleural lesions? *Acad Radiol* 2017;24(10):1277–1287
- 42 Pavic M, Bogowicz M, Kraft J, et al. FDG PET versus CT radiomics to predict outcome in malignant pleural mesothelioma patients. *EJNMMI Res* 2020;10(01):81
- 43 Rusch VW. From the International Mesothelioma Interest Group. A proposed new international TNM staging system for malignant pleural mesothelioma. *Chest* 1995;108(04):1122–1128
- 44 Berzenji L, Van Schil PE, Carp L. The eighth TNM classification for malignant pleural mesothelioma. *Transl Lung Cancer Res* 2018;7(05):543–549
- 45 Byrne MJ, Nowak AK. Modified RECIST criteria for assessment of response in malignant pleural mesothelioma. *Ann Oncol* 2004;15(02):257–260
- 46 Scherpereel A, Opitz I, Berghmans T, et al. ERS/ESTS/EACTS/ESTRO guidelines for the management of malignant pleural mesothelioma. *Eur Respir J* 2020;55(06):1900953
- 47 Falaschi F, Boraschi P, Musante F, et al. The computed tomographic diagnosis of malignant pleural mesothelioma. A multicenter study [in Italian]. *Radiol Med (Torino)* 1992;84(1–2):43–47
- 48 Ollier M, Chamoux A, Naughton G, Pereira B, Dutheil F. Chest CT scan screening for lung cancer in asbestos occupational exposure: a systematic review and meta-analysis. *Chest* 2014;145(06):1339–1346
- 49 Prezzi D, Khan A, Goh V. Perfusion CT imaging of treatment response in oncology. *Eur J Radiol* 2015;84(12):2380–2385
- 50 Sudarski S, Shi J, Schmid-Bindert G, et al. Dynamic volume perfusion computed tomography parameters versus RECIST for the prediction of outcome in lung cancer patients treated with conventional chemotherapy. *J Thorac Oncol* 2015;10(01):164–171
- 51 Gudmundsson E, Labby Z, Straus CM, et al. Dynamic contrast-enhanced CT for the assessment of tumour response in malignant pleural mesothelioma: a pilot study. *Eur Radiol* 2019;29(02):682–688
- 52 Lennartz S, Le Blanc M, Zopfs D, et al. Dual-energy CT-derived iodine maps: use in assessing pleural carcinomatosis. *Radiology* 2019;290(03):796–804
- 53 Willeminck MJ, Persson M, Pourmorteza A, Pelc NJ, Fleischmann D. Photon-counting CT: technical principles and clinical prospects. *Radiology* 2018;289(02):293–312