

# The Role of the Intraoperative Auxiliary Methods in the Resection of Motor Area Lesions

## *O papel dos métodos auxiliares intraoperatórios na ressecção de lesões em área motora*

Stênio Abrantes Sarmiento<sup>1,2</sup> Emerson Magno de Andrade<sup>1</sup> Helder Tedeschi<sup>3</sup>

<sup>1</sup>Instituto Paraibano do Cérebro, João Pessoa, PB, Brazil

<sup>2</sup>Universidade Federal da Paraíba (UFPB) and Faculdade de Medicina Nova Esperança (FAMENE), João Pessoa, PB, Brazil

<sup>3</sup>Department of Neurosurgery, Universidade Estadual de Campinas (UNICAMP), Campinas, SP, Brazil

Address for correspondence Stênio Abrantes Sarmiento, MD, PhD, Instituto Paraibano do Cérebro. Av. São Paulo 854, João Pessoa, PB., CEP 58030-040 (e-mail: steniosarmiento@uol.com.br).

Arq Bras Neurocir 2015;34:280–290.

### Abstract

**Objective** In recent years, technologies have advanced considerably in improving surgical outcome following treatment of lesions in eloquent brain areas. The aim of this study is to explore which method is best in the resection of motor area lesions.

**Methods** Prospective, non-randomized study Evaluate on 74 patients who underwent surgery to remove lesions around the motor area.

**Results** Total lesion removal was achieved in 68 patients (93.1%). Fifty-four patients (73.9%) presented normal motor function in the preoperative period; of these, 20 (37.3%) developed transitory deficits. Nevertheless, 85% of these patients later experienced a complete recovery. Nineteen patients presented with motor deficits preoperatively; of these, five presented deteriorating motor abilities. Intraoperative stimulation methods were used in 65% of the patients, primarily in cases of glioma.

**Conclusions** The morbidity in patients submitted to resections of motor area lesions is acceptable and justify the surgical indication with the purpose of maximal resection. Intraoperative stimulation is an important tool that guides glioma resection in many cases.

### Keywords

- ▶ motor cortex
- ▶ brain neoplasms
- ▶ stereotaxic techniques
- ▶ neuronavigation

### Resumo

**Objetivo** Nos últimos anos, consideráveis avanços tecnológicos têm surgido no sentido de melhorar os resultados cirúrgicos no tratamento de lesões em áreas eloquentes do cérebro. O objetivo deste estudo é investigar qual o melhor método para ressecção de lesões em área motora.

**Método** Estudo prospectivo não aleatório que avaliou os resultados pós-operatórios em 74 pacientes submetidos à ressecção de lesões em área motora ou adjacente.

**Resultados** A ressecção cirúrgica foi considerada total em 68 (93,1%) pacientes. 54 pacientes (73,9%) apresentavam força muscular normal no pré-operatório. Destes, 20 (37,3%) apresentaram déficit no pós-operatório imediato, sendo que 17 (85%) recuperaram completamente o déficit. 19 pacientes apresentavam déficit no pré-operatório, sendo que 05 apresentaram piora do déficit no pós-operatório imediato.

### Palavras-chave

- ▶ córtex motor
- ▶ neoplasia cerebral
- ▶ técnicas estereotáxicas
- ▶ neuronavegação

received  
March 30, 2015  
accepted  
August 7, 2015  
published online  
October 28, 2015

DOI <http://dx.doi.org/10.1055/s-0035-1564422>.  
ISSN 0103-5355.

Copyright © 2015 by Thieme Publicações Ltda, Rio de Janeiro, Brazil.

License terms



A estimulação intraoperatória foi utilizada em 65% dos casos, principalmente nos gliomas.

**Conclusão** A morbidade em pacientes operados de lesões em área motora é bastante aceitável e justifica a indicação cirúrgica com objetivo de ressecção máxima. A estimulação intraoperatória é uma ferramenta importante para guiar a ressecção dos gliomas em muitos casos.

## Introduction

The resection of brain lesions situated in or adjacent to the motor cortex is still a challenge in modern neurosurgery. Technological advances have allowed for a more precise localization of eloquent brain areas, including the motor and language cortex, minimizing the risk of neurological deficits in the postoperative period.

There are a large number of reports supporting the use, isolated or not, of cortical stimulation, functional magnetic resonance (fMRI), motor evoked potentials, neuronavigation systems, and other techniques of defining the precise functional resection of lesions located in eloquent motor areas.<sup>1-8</sup> In addition to the preservation of cerebral function during surgery, these techniques also offer optimization of resection limits, which helps in achieving removal of lesion or epileptic focus to a greater extent and with increased safety.<sup>9-11</sup> Despite increased use of such techniques, the anatomical knowledge and the use of precise neurosurgical techniques still play a decisive role in the attempt to preserve the full integrity of vascular structures and decrease the risk of functional deficits.<sup>12-15</sup>

The aim of this study was to explore which of the above-mentioned methods is best in the resection of motor area lesions. We also investigated the relationship between methods used and the development of postoperative motor deficits. Furthermore, we attempted to identify cases that only required knowledge of microanatomy and neuroimaging analyses for safe resection of lesions in the motor cortex.

## Material and Methods

### Patient Population

We conducted a prospective, non-randomized study on 74 patients who underwent surgery to remove lesions around the motor cortex and in the insular lobe that presented a close relationship with subcortical motor structures. All surgeries occurred between January 2002 and 2009 by the same neurosurgeon, after obtaining written informed consent from each patient. We excluded from this study patients with a Karnofsky score lower than 70 and subject to reoperation. We preoperatively evaluated the topographic relationship between the lesion and the motor area in all patients by computerized tomography (CT) and magnetic resonance imaging (MRI). MRI was performed, and the anatomical relation between the brain lesion and the central lobe was identified using images of coronal, axial, and sagittal planes. Following intravenous administration of gadolin, the

T1-weighted sequence permitted the identification of the relationship between the lesion location and the central sulcus and cortical vessels. We investigated demographic, clinical, CT, or MRI images, and treatment data, which included the following: operative intervention, lesion location and depth, histological diagnosis, extent of lesion excision, the presence or absence of a motor deficit either preoperatively, or early/late postoperatively. We obtained approval from the Ethics Committee and informed consent from patients or their closest relative.

### Operative Techniques

We planned craniotomy based on the topographic relationship and neuroimaging information obtained from the sutures and craniometric points. The identification of the coronal suture plays an essential role in the localization of the central sulcus and motor lobe and can be projected perfectly onto the scalp based on MRI data (→ Fig. 1). In brief, we stabilized a patient's head by a three-point fixation device (Mayfield head holder), and performed trichotomy prior to the surgical procedure only on the planned incision. For patients that required cortical stimulation, we left exposed the side of the body including the face where we expected the response. After localization of the coronal suture, we could infer the location of the central gyrus and sulcus on the skull. We used a high-speed drill to perform an initial burr hole, which we extended with a footplate to turn the craniotomy flap and expose the dura mater. We tailored the opening of the dura for each patient; however, we typically opened the dura and turned it medially to prevent damaging the sagittal sinus and/or draining the veins. Cortical stimulation was performed using a bipolar stimulator with a constant current, and a biphasic square wave (60 Hz) (Ojemann stimulator, Radionic, Burlington, MA; 5 mm between electrodes). The electrode was put in contact with the cortical surface corresponding to the anatomical location of the motor area. The current used to elicit movement ranged from 2 to 10 mA.

### Postoperative Course

The same neurosurgery team conducted follow-up evaluations with all patients. They assessed and classified motor strength by using the modified Dejong Scale: no contraction (grade 1), active movement with gravity eliminated (grade 2), active movement against gravity (grade 3), active movement against resistance (grade 4), and normal strength (grade 5).

### Statistical Analysis

We analyzed factors that correlated histological diagnosis and motor strength during early and late postoperative



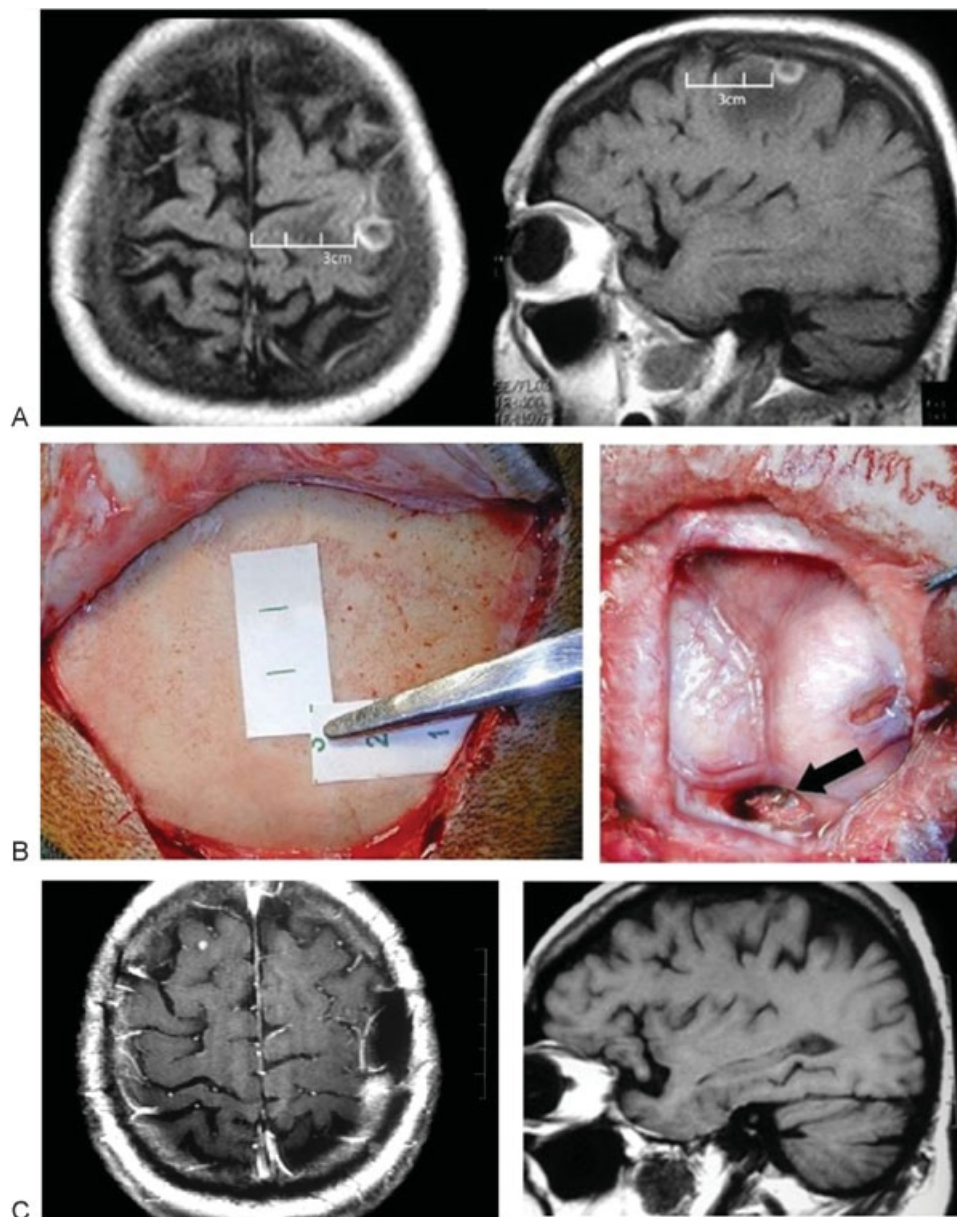

**Fig. 1** (a) Axial and sagittal MRI of a 42-year-old patient presenting with metastasis in the pre-central gyrus. (b) Craniotomy planning based on the relationship of the coronal suture with the central lobe and surgical aspect after surgical resection. In this case, the lesion was located 3cm posterior to the coronal suture and 3cm lateral to the midline. The use of auxiliary methods was not necessary. (c) Postoperative MRI showing total removal of the tumor. The patient recovered without manifestations of any motor deficits.

periods. We used the Friedman test and Student's *t*-test; *p* values < 0.05 were statistically significant. Due to the limited number of patients, the data available was insufficient; therefore, multivariate analysis was not possible.

## Results

This is a prospective study to evaluate the postoperative surgical outcome in patients who underwent surgery to remove lesions around the motor area. The study included a total of 74 patients analyzed between January 2002 and 2009. All patients presented with lesions around the motor area or immediately adjacent to it, and were underwent a surgical procedure in accordance with a previously defined

protocol. Morbidity and the presence or absence of a preoperative and early and/or later postoperative motor deficit was also evaluated. Because of the limited number of patients, the wide-range of histological variation, and the multiple variables analyzed, the overall survival rate was not a goal of this study.

► **Table 1** summarizes clinical and surgical characteristics of the 74 patients. This group was composed of 31 (48.1%) male patients and 43 (56.7%) female patients with an age range of 3 to 80 years (mean 44 years). Thirty-two patients (43.2%) were diagnosed with glioma, followed by 19 patients (25.6%) with meningioma, 11 patients (14.8%) with metastasis, five patients (6.8%) with cavernoma, two patients each with primary lymphoma, cisticercus, and cortical dysplasia

**Table 1** Summary of clinical and surgical characteristics in the 74 patients who underwent surgery

Case no.	Age(yrs)/Sex	Muscular strength			Pathology	Degree of resection	Lesion location/Side	Auxiliary method
		Pre op	Early post op	Late post op				
1	44/M	5	4	5	astrocytoma IV	Total	fronto-pariet rt	cortic stimul
2	34/M	5	4	5	astrocytoma IV	Total	frontal lt	cortic stimul
3	70/F	5	3	4	astrocytoma IV	Total	insular rt	–
4	51/F	5	5	5	astrocytoma IV	Total	fronto-pariet rt	–
5	27/M	5	5	5	astrocytoma IV	Subtotal	fronto-insul rt	–
6	54/M	5	5	5	astrocytoma IV	Subtotal	fronto-insul rt	cortic stimul
7	47/F	5	1	5	astrocytoma IV	Total	frontal lt	cortic stimul
8	78/F	5	5	5	astrocytoma III	Total	frontal rt	–
9	41/M	4	3	5	astrocytoma III	Total	frontal rt	cortic stimul
10	68/F	4	3	5	astrocytoma III	Total	parietal lt	–
11	77/F	3	3	4	astrocytoma III	Total	frontal rt	cortic stimul
12	49/F	3	3	3	astrocytoma III	Total	fronto-pariet rt	cortic stimul
13	29/F	5	5	5	astrocytoma III	Total	frontal rt	–
14	69/M	3	3	5	astrocytoma III	Total	frontal lt	–
15	44/M	5	1	5	astrocytoma III	Total	frontal lt	cortic stimul
16	34/M	5	1	5	astrocytoma II	Total	frontal rt	cortic stimul
17	25/F	5	5	5	oligoastrocyt II	Total	fronto-insul rt	cortic stimul
18	46/M	5	5	5	astrocytoma II	Total	frontal lt	–
19	48/F	5	5	5	oligodendro II	Total	fronto-insul rt	–
20	29/M	5	5	5	astrocytoma II	Subtotal	fronto-insul rt	cortic stimul
21	57/M	5	5	5	astrocytoma II	Total	frontal lt	cortic stimul
22	39/F	5	5	5	astrocytoma II	Total	frontal lt	cortic stimul
23	42/M	5	5	5	astrocytoma II	Total	fronto-insul rt	–
24	36/M	5	5	5	astrocytoma II	Total	fronto-insul lt	neuronav + cs
25	34/F	5	5	5	oligoastrocyll	Total	fronto-insul lt	cortic stimul
26	55/M	5	2	3	astrocytoma II	Total	fronto-insul rt	–
27	42/M	5	4	5	astrocytoma II	Total	parietal lt	cortic stimul
28	32/F	5	5	5	oligodendro II	Subtotal	frontal lt	–
29	18/F	5	5	5	astrocytoma II	Total	parietal rt	cortic stimul
30	28/F	4	3	5	astrocytoma II	Subtotal	fronto-insul lt	cortic stimul
31	11/F	5	5	5	astrocytoma II	Total	fronto-insul lt	–
32	50/F	5	4	5	astrocytoma II	Total	fronto-insul lt	cortic stimul
33	27/M	5	4	5	lymphoma	Total	parietal rt	cortic stimul
34	40/M	3	1	3	lymphoma	Total	frontal rt	cortic stimul
35	50/M	5	5	5	metastasis	Total	parietal rt	–
36	64/M	4	4	5	metastasis	Total	frontal rt	–
37	44/F	5	5	5	metastasis	Total	fronto-insul lt	–
38	48/M	5	5	5	metastasis	Total	frontal rt	–
39	58/M	3	3	5	metastasis	Total	fronto-pariet rt	–
40	66/F	5	5	5	metastasis	Total	frontal lt	–
41	59/M	5	5	5	metastasis	Total	frontal lt	–
42	42/F	4	4	4	metastasis	Total	frontal rt	–
43	57/F	4	1	3	metastasis	Total	frontal lt	cortic stimul
44	42/M	4	4	5	metastasis	Total	frontal lt	–
45	51/F	5	5	5	metastasis	Total	frontal lt	–
46	80/F	5	4	5	meningioma	Total	frontal rt	–
47	49/F	5	5	5	meningioma	Total	parietal lt	–

(Continued)

**Table 1** (Continued)

Case no.	Age(yrs)/Sex	Muscular strength			Pathology	Degree of resection	Lesion location/Side	Auxiliary method
		Pre op	Early post op	Late post op				
48	60/F	5	3	5	meningioma	Total	frontal lt	–
49	68/M	5	5	5	meningioma	Total	bifrontal	–
50	57/F	5	3	5	meningioma	Total	frontal lt	–
51	60/F	5	4	5	meningioma	Total	frontal lt	–
52	38/F	5	5	5	meningioma	Total	fronto-pariet rt	–
53	57/M	5	5	5	meningioma	Total	frontal rt	–
54	46/M	4	5	5	meningioma	Total	frontal rt	–
55	60/F	5	5	5	meningioma	Total	frontal lt	–
56	35/F	5	4	5	meningioma	Total	frontal rt	–
57	65/M	5	5	5	meningioma	Total	frontal rt	–
58	42/F	5	1	4	meningioma	Total	frontal lt	–
59	25/F	5	4	5	meningioma	Total	fronto-pariet lt	–
60	48/M	4	4	5	meningioma	Total	frontal rt	–
61	44/F	5	5	5	meningioma	Total	parietal rt	–
62	35/F	1	1	1	meningioma	Total	fronto-pariet rt	–
63	40/F	4	5	5	meningioma	Total	fronto-pariet lt	–
64	37/F	5	4	5	meningioma	Total	frontal lt	–
65	26/F	5	5	5	cavernoma	Total	parietal rt	stereotax
66	21/F	5	5	5	cavernoma	Total	frontal rt	stereotax
67	32/M	4	4	5	cavernoma	Total	fronto-insul lt	–
68	44/M	5	5	5	cavernoma	Total	fronto-insul lt	stereotax
69	54/F	4	4	5	cavernoma	Total	frontal lt	–
70	29/F	5	3	5	cysticercus	Total	parieta lt	–
71	38/F	5	5	5	cysticercus	Total	frontal rt	stereotax
72	54/F	4	4	5	abscess	Total	frontal lt	–
73	3/F	5	4	5	cort dysplasia	Total	insular rt	neuronav + cs
74	14/M	5	5	5	cort dysplasia	Total	frontal lt	cortic stimul

Abbreviations: cort dysplasia, cortical dysplasia; lt, left; neuronav, neuronavigation system; oligodendro, oligodendroglioma; post op, postoperative; pre op, preoperative; rt, right; cortic stimu/cs, cortical stimulation; stereotax, stereotaxia.

(2.7% in each case), and one patient with an inflammatory lesion (1.4%). Among patients with glioma, a grade IV astrocytoma was present in seven (21.8%), grade III astrocytoma was present in eight (25%), and grade II astrocytoma was present in 17 patients (53%) (►Fig. 2).

Thirty-eight (51.3%) lesions were located on the left hemisphere and 35 (47.2%) on the right hemisphere. ►Fig. 3 demonstrates the distribution of the lesions according to the central lobe and insula (whether the lesions were anterior, central, posterior, or paracentral in location). Thirty-eight patients harbored lesions in the anterior region of the central lobe, 17 patients in the insula, eight in the posterior part of the central lobe, seven patients in the central part of the central lobe, and in four patients in the paracentral gyrus. Compared with the lesions located in the posterior region, lesions in the anterior region presented greater impairment in motor strength ( $p < 0.05$ ). Gross total lesion removal was achieved in 68 (93.1%) patients and a subtotal removal in five (6.84%).

Fifty-four patients (73.9%) presented normal motor functioning in the preoperative period. Of these, 20 (36.3%) developed transient deficits. Nevertheless, 85% of them subsequently presented a complete recovery, while three improved only partially. Nineteen patients presented preoperative motor deficits. Of these, five patients deteriorated; however, four patients subsequently improved and two recovered early in the postoperative period (►Fig. 4). The improvement of motor strength in the late postoperative period was significant ( $p < 0.05$ ).

Because of histological variation and difference in prognosis, we analyzed the data according to the category of the lesion. ►Table 2 presents data describing the evaluation of motor strength according to the histological type of lesion. While comparing the evolution of motor strength in the early postoperative period between high- and low-grade gliomas, we observed a more evident deterioration in the former ( $p < 0.05$ ). Muscular strength deteriorated more often in patients who had lesions in



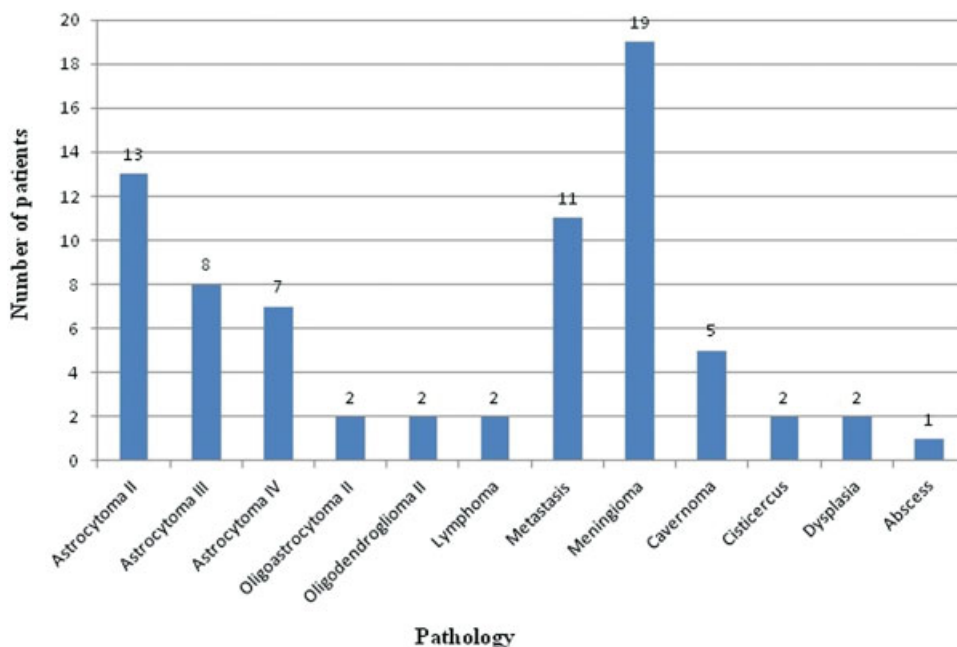

**Fig. 2** Distribution of the 74 patients according to pathology of the lesions.

the left hemisphere than in patients with lesions in the right hemisphere ( $p < 0.05$ ); however, recovery was similar between groups.

Cortical stimulation was necessary in 8 patients harboring high-grade tumors and in 13 patients who presented low-grade lesions (65% of the patients). We also used this tool in one patient with brain metastasis and in two patients with cortical dysplasia. The neuronavigation system was employed in only two patients. Finally, we performed stereotaxic surgeries in three patients with cavernomas and in one patient with neurocysticercosis (► **Fig. 5**).

There were no cases of mortality among the 74 participants. Complications unrelated to motor strength occurred in four patients: one patient with a high-grade tumor had a large hematoma in the tumor bed, which we treated through surgery; two patients with cerebrospinal fistulas were treated clinically; and one patient developed a cystic formation in the tumor bed and required surgical intervention.

## Discussion

The central lobe is an eloquent area of the central nervous system (CNS), surrounded anteriorly by the pre-central sulcus and posteriorly by the post-central sulcus. The central sulcus, which separates the pre- from the post-central gyrus, is one of the most important anatomical landmarks of the cerebral cortex.<sup>16,17</sup>

In various situations, a neurosurgeon must take a direct approach to access cortical or subcortical lesions at the convexity or at the midline hemisphere. Although technology already offers modern intraoperative localization tools such as MRI and neuronavigation, anatomical knowledge remains an important part of surgical planning.<sup>12–15</sup>

Craniotomy planning is an essential step in approaching motor area lesions. Paul Broca (1824–1880) was the first neurosurgeon to perform a craniotomy based on anatomical localization.<sup>18</sup> MRI, especially with contrast-enhanced T1 imaging, allows good visualization of the relationship between cerebral veins and lesions to be removed.<sup>19</sup> Radiological data and anatomical landmarks can provide a projected image of the lesion on the scalp, which influences patient position, the size and conformation of the surgical incision, and the location and extent of the craniotomy.<sup>12,20,21</sup>

Exposure of brain surface is necessary to identify the relationship between the lesion and the motor gyrus, veins, and arteries (► **Fig. 6a**). The motor and sensory cortices are separated by the central sulcus, which begins at the superior border of the lateral surface and extends to the medial surface of the brain, running in an anterior-oblique direction up to around the sylvian fissure.<sup>16</sup> In previous anatomical studies, we verified that the distance between the coronal suture and the central sulcus ranged from 5.6 to 6.6cm in the midline, and that the coronal suture on the pterion region to the central sulcus ranged from 1.5 to 4.0cm.<sup>13</sup> Additionally, the coronal suture was 11.5 to 13.5cm behind the nasium. It is possible to measure these distances by using radiological images, which can then be transferred to the scalp or determined by palpation of the skull.<sup>14</sup> This anatomical information is useful in localizing the central lobe and craniotomy planning and dispenses non-essential use of neuronavigation. However, the use of this information during the surgical procedure can be difficult in the presence of perilesional brain edemas or in subcortical lesions. In such cases, it is important to perform functional MRI or electrophysiology.<sup>3</sup>

The functional localization of the motor cortex during surgery has been performed for some time and is a valuable



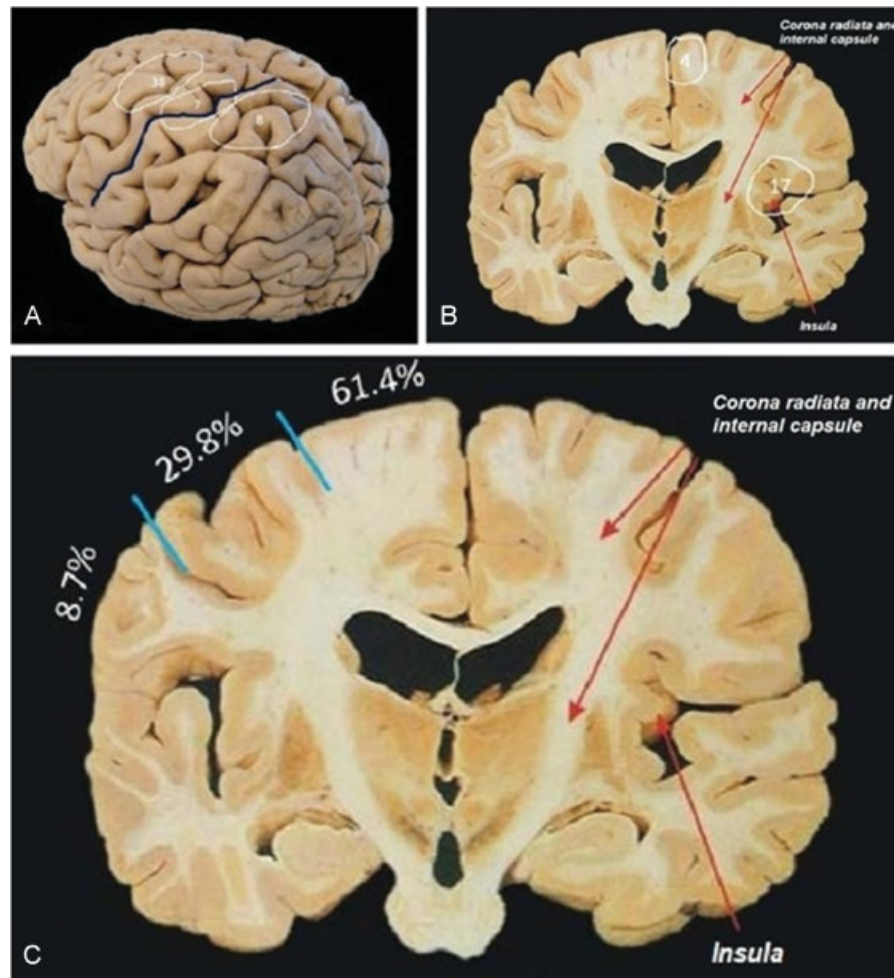

**Fig. 3** (a) Anatomical specimen showing topographic distribution of the lesions: 38 patients harbored lesions in the anterior region of the central lobe, 7 in the central region, and 8 in the posterior region. (b) Coronal view of the insula and internal capsule: 17 patients had harbored lesions in the insular region and 4 in the paracentral region of the midline. (c) Topographic distribution of the lesions based on its relationship with the central lobe: 61.4% were located in the superior  $\frac{1}{3}$ , 29.8% were in the medial  $\frac{1}{3}$ , and 8.7% were located in the lateral  $\frac{1}{3}$  of the central lobe.

instrument in operations performed within eloquent areas.<sup>22</sup> In the current study, cortical stimulation was the preferred method. This surgical approach is an easy-to-use method, which is effective and involves low cost. Cortical stimulation is available for surgical removal of tumors as well as epileptic and arteriovenous malformations, which reduces the rate of postoperative deficits and increases the degree of resection in the surgery of eloquent areas.

To obtain satisfactory cortical stimulation during surgery, a patient needs to remain awake; however, somatosensory and motor mapping can be performed while the patient is under general anesthesia.<sup>1,2,23,24</sup> Intraoperative seizures are always a concern when using repeated stimulation of the same cortical field or using a high-stimulus setting. In our study, despite the prophylactic use of antiepileptic drugs, we had five patients that suffered partial motor seizures during cortical stimulation; however, four of these cases had a previous history of epilepsy. Therefore, we realized that the use of cortical stimulation is a safe and helpful technique for treatment of lesions involving the motor cortex because it

allows the surgeon to enlarge the resection, especially in cases of gliomas.<sup>5,6,25</sup>

According to Duffau et al.,<sup>26</sup> Forster first used cortical stimulation in 1930, in a neurosurgery procedure. Soon after, in 1937, Penfield, who described the famous homunculus, used the technique. The operating principle of cortical stimulation is based on local neuron depolarization that induces excitation or inhibition.<sup>26</sup> Although cortical stimulation is technically feasible, elicitation of responses is frequently difficult in children, in patients under general anesthesia, or when stimulation is executed through the dura mater.<sup>4,27</sup> In these cases, a higher current setting could possibly be required. This technique can also be used to identify descending subcortical motor fibers when resection extends below the cortical surface, such as during supplementary motor area and insular resections.<sup>3,28</sup> Numerous published literature report the use of cortical stimulation alone or combined with others methods, which allows functional identification and guides surgical resection.<sup>19,29</sup>



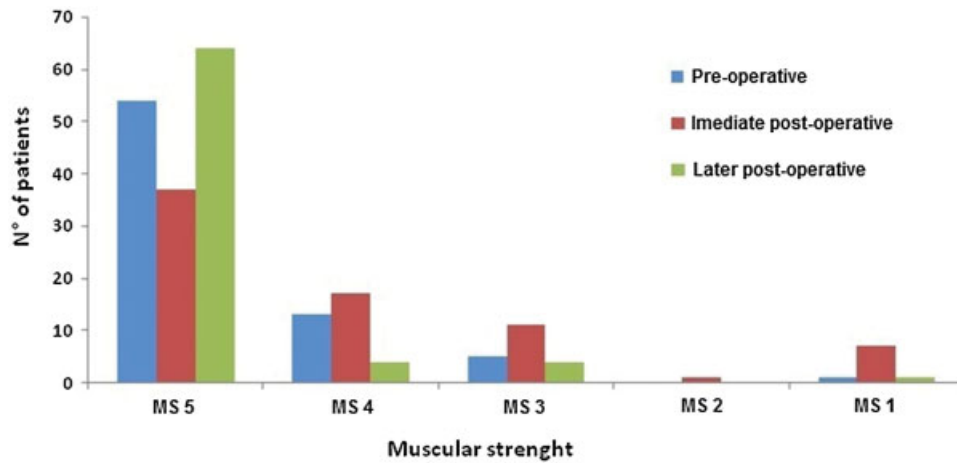

**Fig. 4** Distribution of the patients according to evolution of motor strength in the preoperative, early, and late postoperative periods. MS 1 = contraction, MS 2 = active movement with gravity eliminated, MS 3 = active movement against gravity, MS 4 = active movement against resistance, and MS 5 = normal strength.

Among patients harboring high-grade gliomas, the use of cortical stimulation was necessary to identify the motor area in 65% of the patients. The criterion to use the cortical stimulator was based on the ability to correctly distinguish between normal brain tissue and tumor tissue. In other words, in 34.4% of primary malign lesions, cortical stimulation was not required because the identification and dissection of the lesion was achieved based on knowledge of anatomical parameters.

To treat subcortical lesions surrounding the motor area, both the internal capsule and corona radiata, we used the same techniques as before to avoid neurological deficits. Although the insula is not considered a part of the motor area, insular lesions close to descending motor fibers were included in this study. Recently, several authors have stressed the importance of the approach to treat lesions in the insular lobe.<sup>17,25,30</sup> Several patients in our study harbored lesions in the insular compartment and were treated surgically. In some patients, an awake craniotomy was performed, allowing us to evaluate the motor function in

real time, thus, facilitating an aggressive resection of the lesion with acceptable postoperative neurologic deficits (→Fig. 6b). When performing subcortical motor mapping, the current required to elicit movement was the same as or lower than the current needed at the cortical surface. In patients, where the resection was very close to the functional cortex, periodic repetition of the stimulation mapping procedure helped verify that the cortical and subcortical functional regions had not been damaged. In six patients, the insular lesions were resected using an awake craniotomy. In patients with subcortical or insular lesions, cortical stimulation can be used in combination with other methods such as neuronavigation; however, this was not required in the current study.

Intrinsic brain tumors may invade cortical and subcortical structures with no impairment of function, and even the grossly abnormal appearance of tissue is not an assurance that such tissue can be safely removed without risking new postoperative neurological deficits. Similar to MRI findings of some studies, we could observe motor function existing

**Table 2** Presence of motor deficits according to operative period and pathology

Pathology	Motor deficit prior to surgery	Presence of motor deficit (number of patients)		
		Preoperative	Early postoperative	Late postoperative
Astrocytoma III/IV	Yes	10	5	1
	No	5	2	0
Astrocytoma I/II	Yes	16	4	1
	No	1	1	0
Metastasis	Yes	6	0	0
	No	5	1	0
Cavernoma	Yes	3	0	0
	No	2	0	0



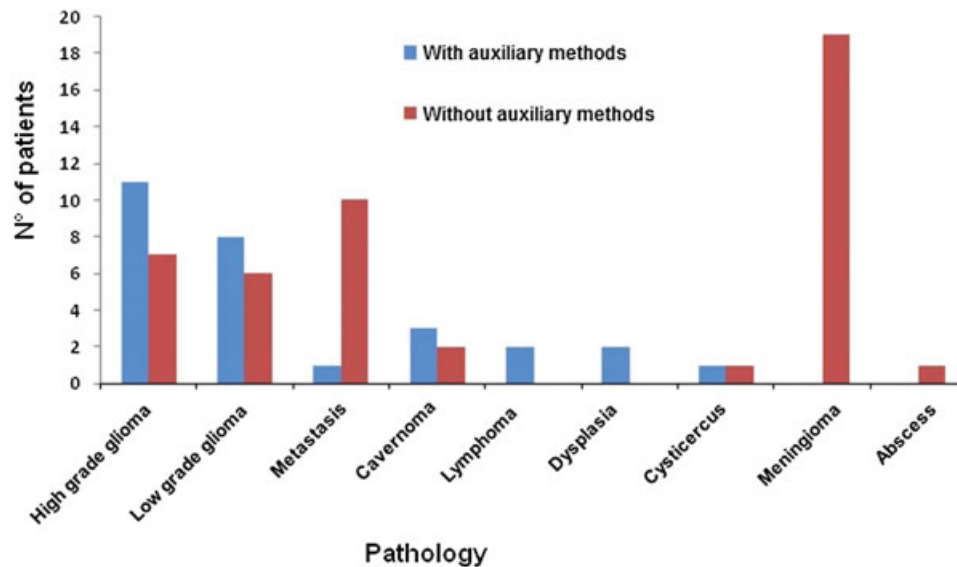

**Fig. 5** Distribution of the lesions based on the use of auxiliary methods.

inside the tumor, generally low-grades gliomas, or on its boundaries.<sup>31,32</sup> This data facilitates and guides surgical resection of the lesion. In our case, the preoperative demonstration of functional activity was not achievable, and we used cortical stimulation only to improve the quality of our surgical resection by determining the limits of the removal in eloquent areas without producing a new permanent deficit. However, it may not be possible to determine whether a new postoperative deficit is related to damage in the motor area

because of surgical intervention, probable function presented in the tumor, or both.

The treatment of patients harboring a metastatic tumor was easy because, despite the aggressiveness of these tumors, they behave as an extra-axial lesion. Therefore, although several authors use an intraoperative MRI approach to these lesions, even small tumors can be thoroughly resected using careful preoperative planning.<sup>6,8,33</sup> In the current study, we used cortical stimulation in one single



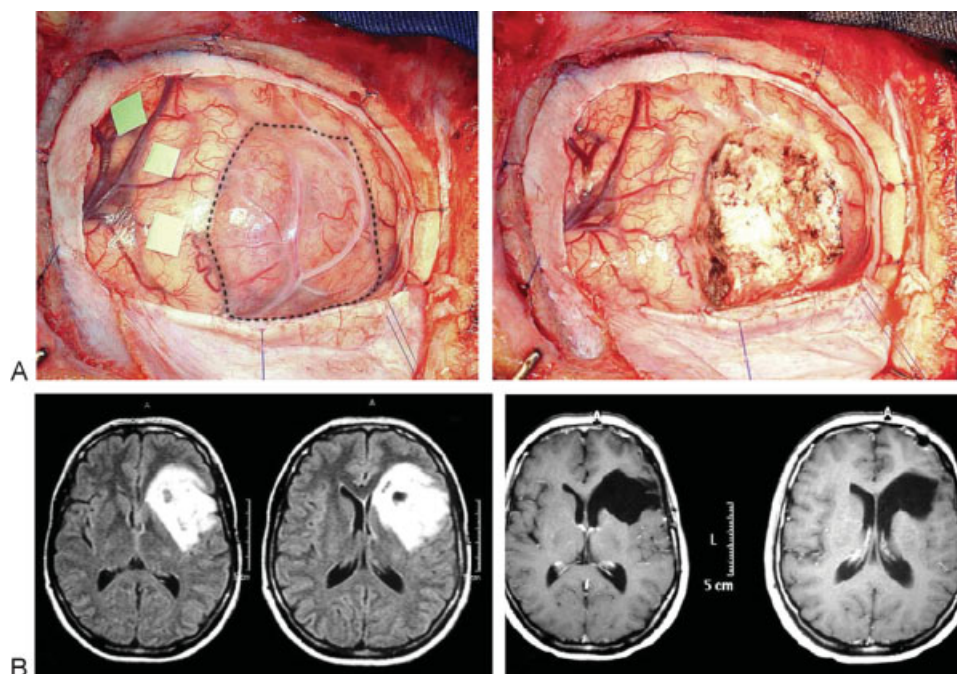

**Fig. 6** (a) Surgery of a 50-year-old patient harboring a high-grade glioma in the posterior region of the central lobe. The anatomical localization of the pre-central gyrus (dotted area) was achieved without the use of auxiliary methods, and the patient recovered with normal muscular strength. (b) Pre- and postoperative axial MRI of a 34-year-old patient harboring a left fronto-insular glioma. The surgery was performed with local anesthesia and the patient recovered without motor or speech deficits.

patient who harbored a deep metastatic tumor with an extensive brain edema. The reason why we used cortical stimulation in this patient was to choose the best place for the corticectomy.

In the patients harboring benign tumors, represented primarily by meningioma, cortical stimulation or other mapping methods were not required to guide resection of brain tumors near motor areas. Several studies in the literature describe the use of auxiliary methods to perform safe resections of these lesions<sup>5,25</sup>; however, in our opinion, they are not required and increase both surgery time and surgical cost.

A neuronavigation system was used in only two patients. Its role was to verify the positioning of the craniotomy. To identify the margins of the lesion attached to adjacent structures, the use of the neuronavigation system was not of great significance, particularly because of the shift of brain structures during the procedure. According to Reithmeir et al., a more radical resection of tumors in the motor cortex area via minimal craniotomies was achieved by using neuronavigation combined with electrophysiological monitoring as compared when these methods were not available.<sup>34</sup> Although the literature indicates that the use of neuronavigation combined with other methods can optimize the quality of resection and decrease the risk of postoperative deficits,<sup>35,36</sup> in our study, the definition of the size and craniotomy conformation was possible in all patients solely based on the knowledge of topographic anatomy of the skull.

The functional MRI is an important procedure to identify the motor area and is capable of improving surgical planning when associated to tractography. However, compared with cortical stimulation, fMRI is not a real-time mapping method.<sup>37-39</sup> Finally, the monitoring of motor-evoked potentials, the intraoperative MRI, magnetoencephalography, and the intraoperative ultrasound imaging were not used in this study because they were not available.

Roux Fe et al. described a cortical stimulation and fMRI study involving five paretic patients with brain tumors in the motor area<sup>6</sup>. The authors demonstrated that patients who had motor impairment also had high activation of the supplementary motor and prefrontal areas within the ipsilateral cortex as compared with that of intact patients. In these patients, neuroplasticity may be involved in the dislocation of function; however, it is best to confirm this using other methods.<sup>6</sup>

In the current study, although we applied the different methods as described above in some patients, it was prudent to leave a residual lesion to avoid producing a neurological deficit that might occur due to a gross total resection.<sup>5,26,40-42</sup> Previous studies have demonstrated that the risk of new motor deficits is not greater in subsequent operations compared to the first procedure.<sup>42</sup> This may be a factor of a particular type of reorganization involving the motor cortex areas that render patients harboring large lesions asymptomatic.<sup>5,26,43</sup> The potential role of brain plasticity in these patients emphasizes the importance of future studies with fMRI and others methods to predict the risk of

new neurological deficits after surgery and to optimize treatment planning.<sup>43-45</sup>

## Conclusions

In this study, we demonstrated that the lack of morbidity in the surgery of lesions involving the motor area justifies the need for maximum tumor resection. The relationship between the coronal suture and the central sulcus was important in the planning of the craniotomy; however, when the central sulcus or the motor lobe was displaced due to pathological conditions, anatomical recognition was impaired. In these patients, it was important that the neurosurgeon used another tool for functional identification such as fMRI, cortical stimulation, or an awake craniotomy.

We also demonstrated that extra axial lesions such as meningioma and dural metastasis could be entirely removed with low morbidity on the basis of anatomical knowledge and appropriate microsurgical techniques, and that these cases do not require additional auxiliary methods. Thus, we can infer that cortical stimulation plays an important role in the management of infiltrative lesions and in improving quality and safety of surgical resections.

In some patients harboring subcortical lesions, an additional localization method was required to improve the cortical approach, although this may be achieved by a careful preoperative MRI analysis of the sulcus and cortical veins.

Finally, there was no difference between morbidity and resection grade when we compared our results with those using functional imaging methods, neuronavigation systems, or other methods such as intraoperative MRI during surgery around the motor area.

## References

- Berger MS, Kincaid J, Ojemann GA, Lettich E. Brain mapping techniques to maximize resection, safety, and seizure control in children with brain tumors. *Neurosurgery* 1989;25(5):786-792
- Berger MS, Ojemann GA. Intraoperative brain mapping techniques in neuro-oncology. *Stereotact Funct Neurosurg* 1992;58(1-4):153-161
- Eisner W, Burtscher J, Bale R, et al. Use of neuronavigation and electrophysiology in surgery of subcortically located lesions in the sensorimotor strip. *J Neurol Neurosurg Psychiatry* 2002; 72(3):378-381
- Ebeling U, Schmid UD, Ying H, Reulen HJ. Safe surgery of lesions near the motor cortex using intra-operative mapping techniques: a report on 50 patients. *Acta Neurochir (Wien)* 1992;119(1-4): 23-28
- Duffau H, Capelle L, Denvil D, et al. Usefulness of intraoperative electrical subcortical mapping during surgery for low-grade gliomas located within eloquent brain regions: functional results in a consecutive series of 103 patients. *J Neurosurg* 2003;98(4): 764-778
- Roux FE, Boulanouar K, Ibarrola D, Tremoulet M, Chollet F, Berry I. Functional MRI and intraoperative brain mapping to evaluate brain plasticity in patients with brain tumours and hemiparesis. *J Neurol Neurosurg Psychiatry* 2000;69(4):453-463
- Yousry TA, Schmid UD, Jassoy AG, et al. Topography of the cortical motor hand area: prospective study with functional MR imaging and direct motor mapping at surgery. *Radiology* 1995;195(1):23-29

- 8 Zimmermann M, Seifert V, Trantakis C, Raabe A. Open MRI-guided microsurgery of intracranial tumours in or near eloquent brain areas. *Acta Neurochir (Wien)* 2001;143(4):327–337
- 9 Achten E, Jackson GD, Cameron JA, Abbott DF, Stella DL, Fabinyi GC. Presurgical evaluation of the motor hand area with functional MR imaging in patients with tumors and dysplastic lesions. *Radiology* 1999;210(2):529–538
- 10 Ammirati M, Vick N, Liao YL, Ciric I, Mikhael M. Effect of the extent of surgical resection on survival and quality of life in patients with supratentorial glioblastomas and anaplastic astrocytomas. *Neurosurgery* 1987;21(2):201–206
- 11 Brown PD, Maurer MJ, Rummans TA, et al. A prospective study of quality of life in adults with newly diagnosed high-grade gliomas: the impact of the extent of resection on quality of life and survival. *Neurosurgery* 2005;57(3):495–504, discussion 495–504
- 12 Sarmiento SA, de Andrade EM, Tedeschi H. Strategies for resection of lesions in the motor area: preliminary results in 42 surgical patients. *Arq Neuropsiquiatr* 2006;64(4):963–970
- 13 Sarmiento SA, Jácome DC, de Andrade EM, Melo AV, de Oliveira OR, Tedeschi H. Relationship between the coronal suture and the central lobe: how important is it and how can we use it in surgical planning? *Arq Neuropsiquiatr* 2008;66(4):868–871
- 14 Gusmão S, Reis C, Silveira RL, Cabral G. [Relationships between the coronal suture and the sulci of the lateral convexity of the frontal lobe: neurosurgical applications]. *Arq Neuropsiquiatr* 2001;59(3-A):570–576
- 15 Ribas GC, Yasuda A, Ribas EC, Nishikuni K, Rodrigues AJ Jr. Surgical anatomy of microneurosurgical sulcal key points. *Neurosurgery* 2006;59(4, Suppl 2):ONS177–ONS210, discussion ONS210–ONS211
- 16 Rhoton AL Jr. The cerebrum. *Neurosurgery* 2002;51(4, Suppl)S1–S51
- 17 Ribas GC, Oliveira Ed. The insula and the central core concept. *Arq Neuropsiquiatr* 2007;65(1):92–100
- 18 Stone JL. Paul Broca and the first craniotomy based on cerebral localization. *J Neurosurg* 1991;75(1):154–159
- 19 Bizzi A, Blasi V, Falini A, et al. Presurgical functional MR imaging of language and motor functions: validation with intraoperative electrocortical mapping. *Radiology* 2008;248(2):579–589
- 20 Araújo D, Machado HR, Oliveira RS, et al. Brain surface reformatting (BSRI) in surgical planning for resections around eloquent cortex. *Childs Nerv Syst* 2006;22(9):1122–1126
- 21 Cotton F, Rozzi FR, Vallee B, et al. Cranial sutures and craniometric points detected on MRI. *Surg Radiol Anat* 2005;27(1):64–70
- 22 Boling W, Olivier A, Fabinyi G. Historical contributions to the modern understanding of function in the central area. *Neurosurgery* 2002;50(6):1296–1309, discussion 1309–1310
- 23 Gupta DK, Chandra PS, Ojha BK, Sharma BS, Mahapatra AK, Mehta VS. Awake craniotomy versus surgery under general anesthesia for resection of intrinsic lesions of eloquent cortex—a prospective randomised study. *Clin Neurol Neurosurg* 2007;109(4):335–343
- 24 Bittar RG, Olivier A, Sadikot AF, Andermann F, Pike GB, Reutens DC. Presurgical motor and somatosensory cortex mapping with functional magnetic resonance imaging and positron emission tomography. *J Neurosurg* 1999;91(6):915–921
- 25 Duffau H. A personal consecutive series of surgically treated 51 cases of insular WHO Grade II glioma: advances and limitations. *J Neurosurg* 2009;110(4):696–708
- 26 Duffau H, Capelle L, Sichez J, et al. Intra-operative direct electrical stimulations of the central nervous system: the Salpêtrière experience with 60 patients. *Acta Neurochir (Wien)* 1999;141(11):1157–1167
- 27 Silbergeld DL. Intraoperative transdural functional mapping. Technical note. *J Neurosurg* 1994;80(4):756–758
- 28 Keles GE, Lundin DA, Lamborn KR, Chang EF, Ojemann G, Berger MS. Intraoperative subcortical stimulation mapping for hemispherical periolandic gliomas located within or adjacent to the descending motor pathways: evaluation of morbidity and assessment of functional outcome in 294 patients. *J Neurosurg* 2004;100(3):369–375
- 29 Berman JI, Berger MS, Nagarajan SS, Henry RG. Accuracy of diffusion tensor magnetic resonance imaging tractography assessed using intraoperative subcortical stimulation mapping and magnetic source imaging. *J Neurosurg* 2007;107(3):488–494
- 30 Zentner J, Meyer B, Stangl A, Schramm J. Intrinsic tumors of the insula: a prospective surgical study of 30 patients. *J Neurosurg* 1996;85(2):263–271
- 31 Skirboll SS, Ojemann GA, Berger MS, Lettich E, Winn HR. Functional cortex and subcortical white matter located within gliomas. *Neurosurgery* 1996;38(4):678–684, discussion 684–685
- 32 Schiffbauer H, Ferrari P, Rowley HA, Berger MS, Roberts TP. Functional activity within brain tumors: a magnetic source imaging study. *Neurosurgery* 2001;49(6):1313–1320, discussion 1320–1321
- 33 Tan TC, McL Black P. Image-guided craniotomy for cerebral metastases: techniques and outcomes. *Neurosurgery* 2003;53(1):82–89, discussion 89–90
- 34 Reithmeier T, Krammer M, Gumprecht H, Gerstner W, Lumenta CB. Neuronavigation combined with electrophysiological monitoring for surgery of lesions in eloquent brain areas in 42 cases: a retrospective comparison of the neurological outcome and the quality of resection with a control group with similar lesions. *Minim Invasive Neurosurg* 2003;46(2):65–71
- 35 Ganslandt O, Fahlbusch R, Nimsky C, et al. Functional neuro-navigation with magnetoencephalography: outcome in 50 patients with lesions around the motor cortex. *J Neurosurg* 1999;91(1):73–79
- 36 Zhou H, Miller D, Schulte DM, et al. Transsulcal approach supported by navigation-guided neurophysiological monitoring for resection of paracentral cavernomas. *Clin Neurol Neurosurg* 2009;111(1):69–78
- 37 Lehericy S, Duffau H, Cornu P, et al. Correspondence between functional magnetic resonance imaging somatotopy and individual brain anatomy of the central region: comparison with intraoperative stimulation in patients with brain tumors. *J Neurosurg* 2000;92(4):589–598
- 38 Baciu M, Le Bas JF, Segebarth C, Benabid AL. Presurgical fMRI evaluation of cerebral reorganization and motor deficit in patients with tumors and vascular malformations. *Eur J Radiol* 2003;46(2):139–146
- 39 Pujol J, Conesa G, Deus J, et al. Presurgical identification of the primary sensorimotor cortex by functional magnetic resonance imaging. *J Neurosurg* 1996;84(1):7–13
- 40 Desmurget M, Bonnetblanc F, Duffau H. Contrasting acute and slow-growing lesions: a new door to brain plasticity. *Brain* 2007;130(Pt 4):898–914
- 41 Duffau H. Recovery from complete hemiplegia following resection of a retrocentral metastasis: the prognostic value of intraoperative cortical stimulation. *J Neurosurg* 2001;95(6):1050–1052
- 42 Fontaine D, Capelle L, Duffau H. Somatotopy of the supplementary motor area: evidence from correlation of the extent of surgical resection with the clinical patterns of deficit. *Neurosurgery* 2002;50(2):297–303, discussion 303–305
- 43 Wu JS, Zhou LF, Tang WJ, et al. Clinical evaluation and follow-up outcome of diffusion tensor imaging-based functional neuro-navigation: a prospective, controlled study in patients with gliomas involving pyramidal tracts. *Neurosurgery* 2007;61(5):935–948, discussion 948–949
- 44 Yoshiura T, Hasuo K, Mihara F, Masuda K, Morioka T, Fukui M. Increased activity of the ipsilateral motor cortex during a hand motor task in patients with brain tumor and paresis. *AJNR Am J Neuroradiol* 1997;18(5):865–869
- 45 Thiel A, Herholz K, Koyuncu A, et al. Plasticity of language networks in patients with brain tumors: a positron emission tomography activation study. *Ann Neurol* 2001;50(5):620–629