

Efficacy and safety of a single-use cholangioscope for percutaneous transhepatic cholangioscopy

OPEN
ACCESS

Authors

Ivo Boskoski^{†1}, Torsten Beyna^{†2}, James YW Lau³, Arnaud Lemmers⁴, Mehran Fotoohi⁵, Mohan Ramchandani⁶, Valerio Pontecorvi¹, Joyce Peetermans⁷, Eran Shlomovitz⁸

Institutions

- 1 Digestive Endoscopy Unit, Fondazione Policlinico Universitario Agostino Gemelli IRCCS, Rome, Italy
- 2 Department of Internal Medicine, Evangelisches Krankenhaus Düsseldorf, Düsseldorf, Germany
- 3 Surgery, The Chinese University of Hong Kong, New Territories, Hong Kong
- 4 Gastroenterology and Hepatology, Hôpital Erasme, Bruxelles, Belgium
- 5 Radiology, Virginia Mason Medical Center, Seattle, United States
- 6 Gastroenterology, Asian Institute of Gastroenterology, Hyderabad, India
- 7 Endoscopy, Boston Scientific Corporation, Marlborough, United States
- 8 Department of Surgery, Toronto General Hospital, Toronto, Canada

Key words

Pancreatobiliary (ERCP/PTCD), Cholangioscopy, PTCD/PTCS, ERC topics

received 30.1.2024

accepted after revision 10.7.2024

accepted manuscript online 15.7.2024

Bibliography

Endosc Int Open 2024; 12: E981–E988

DOI 10.1055/a-2366-2265

ISSN 2364-3722

© 2024. The Author(s).

This is an open access article published by Thieme under the terms of the Creative Commons Attribution-NonDerivative-NonCommercial License, permitting copying and reproduction so long as the original work is given appropriate credit. Contents may not be used for commercial purposes, or adapted, remixed, transformed or built upon. (<https://creativecommons.org/licenses/by-nc-nd/4.0/>)

Georg Thieme Verlag KG, Rüdigerstraße 14,
70469 Stuttgart, Germany

Corresponding author

Dr. Ivo Boskoski, MD, PhD, Fondazione Policlinico Universitario Agostino Gemelli IRCCS, Digestive Endoscopy Unit, Rome, Italy
ivo.boskoski@policlinicogemelli.it

ABSTRACT

Background and study aims Percutaneous transhepatic cholangioscopy (PTCS) is a management option for patients in whom peroral cholangioscopy or endoscopic retrograde cholangiopancreatography (ERCP) fail. We conducted a case series on the efficacy and safety of PTCS using a cholangiopancreatoscope cleared by the US Food and Drug Administration in 2020.

Patients and methods Fifty adult patients scheduled for PTCS or other cholangioscopic procedure were enrolled at seven academic medical centers and followed for 30 days after the index procedure. The primary efficacy endpoint was achievement of clinical intent by 30 days after the index PTCS procedure. Secondary endpoints included technical success, procedure time, endoscopist ratings of device attributes on a scale of 1 to 10 (best), and serious adverse events (SAEs) related to the device or procedure.

Results Patients had a mean age of 64.7±15.9 years, and 60.0% (30/50) were male. Forty-four patients (88.0%) achieved clinical intent by 30 days post-procedure. The most common reasons for the percutaneous approach were past (38.0%) or anticipated (30.0%) failed ERCP. The technical success rate was 96.0% (48/50), with a mean procedure time of 37.6 minutes (SD, 25.1; range 5.0–125.0). The endoscopist rated the overall ability of the cholangioscope to complete the procedure as a mean 9.2 (SD, 1.6; range 1.0–10.0). Two patients (4.0%) experienced related SAEs, one of whom had a fatal periprocedure aspiration.

Conclusions PTCS is an important endoscopic option for selected patients with impossible retrograde access or in whom ERCP fails. Because of the associated risk, this technique should be practiced by highly trained endoscopists at high-volume centers. (ClinicalTrials.gov number, NCT04580940)

† These authors contributed equally.

Introduction

Percutaneous transhepatic cholangioscopy (PTCS) can be considered in patients with previous failed endoscopic retrograde cholangiopancreatography (ERCP) or with surgically or pathologically altered biliary anatomy posing a contraindication to peroral cholangioscopy [1]. Examples of PTCS indications include biliary stricture management and bile duct stone removal in patients with Billroth II gastrectomy [2] or Roux-en-Y anastomosis [3,4], removal of inaccessible, intrahepatic or complex biliary stones > 1.5 cm [5,6], mapping biopsies to assess the longitudinal upstream spread of hilar cholangiocarcinoma to aid in determination of resectability [7], and delivery of palliative intraluminal brachytherapy [8]. Because the American Society for Gastroenterology Endoscopy reported infectious adverse event (AE) rates as high as 35% in patients who have percutaneous cholangioscopy [9], accurate efficacy and safety data are needed to weigh the risks and benefits of its use.

Traditional reusable cholangioscopes designed for intraoperative or percutaneous use have larger accessory channels to allow a broader array of accessory devices, two-way tip deflection, and shorter working length and distance to the target area to improve ability to torque the scope to allow four-quadrant visualization [9]. The first catheter-based, fiberoptic, peroral, single-operator cholangiopancreatography system with an intended use through the working channel of a duodenoscope and with a transpapillary access was launched in 2006 [10]. A second-generation system with an improved digital image and four-way deflection capability, easier set-up (“plug and play”), a larger accessory channel, and greater suctioning capability was cleared by the US Food and Drug Administration (FDA) in 2015 [10]. The newest cholangiopancreatography system from the same manufacturer is a similar disposable, single-use, sterile device using the same platform with approximately one-third the length of the original catheter, optimized for percutaneous or surgical use. The device was cleared by the FDA in 2020 [11], but minimal data on its applications have been published to date [12,13].

We conducted a case series with 30-day follow-up to test the efficacy and safety of a new single-use cholangiopancreatography in adult patients scheduled for PTCS or other cholangioscopic procedures (including cholecystoscopy) for a variety of indications.

Patients and methods

Study design

We conducted a prospective, multicenter, multinational case series of PTCS to evaluate and treat complex pancreaticobiliary disease in adult patients. All centers obtained approval from their respective local ethics committees or institutional review boards and all patients provided signed informed consent before the procedure.



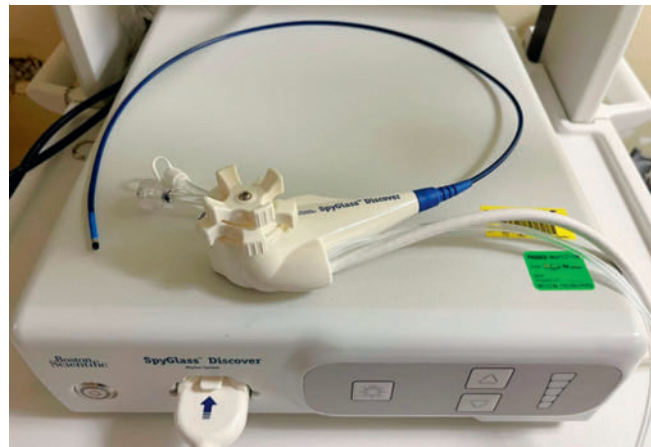

► **Fig. 1** SpyGlass Discover Digital System used in the current study.

► **Table 1** SpyGlass Discover Digital Catheter specifications.

Specification	Value
Direction of view	0 degrees (forward viewing)
Field of view	120 degrees in air
Distal tip width	10.5F (3.5 mm)
Maximum insertion portion width	10.8F (3.6 mm)
Working length	65 cm
Minimum accessory channel width	1.2 mm (3.6F)
Minimum angulation range	30 degrees with accessory device in working channel

Cholangioscope description

The cholangiopancreatography system used in the study was the SpyGlass Discover Digital System, (Boston Scientific Corporation, Marlborough, Massachusetts, United States; ► **Fig. 1** and ► **Table 1**). The SpyGlass Discover system has a shorter working length than Spy DS or Spy DSII (65 cm versus 214 cm respectively), but all three of these devices have the same field of view (120 degrees in air), distal tip width (10.5 F/3.5 mm), working channel diameter/minimum accessory width (1.2 millimeters/3.6 F), and minimum angulation range (30 degrees with accessory devices working channel). The SpyGlass Discover Digital System is indicated for use in diagnostic and therapeutic applications during endoscopic procedures in the pancreaticobiliary system including the hepatic ducts in adult patients. Because this system was used for cholangioscopy only (not pancreatoscopy) in the current study, it is called a “cholangioscope” in this paper.

Procedure steps

Percutaneous biliary procedures were performed under general anesthesia and antibiotic prophylaxis. Initially, percutaneous biliary access was obtained under fluoroscopy by the radiology

or gastroenterology team, following local expertise. An internal-external 8.5 F drain was inserted with the creation of a mature bilio-cutaneous fistula, allowing advancement of the cholangioscope on a guidewire in the percutaneo-biliary tract in a second step. In some cases, the tract was dilated using a 9 to 10 F bougie to allow passage of the cholangioscope to the bile ducts. Under direct visual control, the clinical intent was delivered (biopsies under direct visual control, stone fragmentation using **electrohydraulic lithotripsy (EHL)/laser**, selective duct cannulation). Just after the procedure, an internal-external drain was left in place to allow biliary drainage and reduce potential septic complications. At the end of the sessions, the percutaneous biliary drain was removed.

Patient population

Eligible patients were adults aged ≥ 18 years scheduled for a percutaneous transhepatic or transcholecystic procedure per local standard of practice. Patients were excluded for age < 18 years, contraindication to cholangiopancreatography, unresolved adverse event(s) associated with prior percutaneous pancreaticobiliary ductal access, or potentially vulnerable status including but not limited to pregnancy.

Study visits

Baseline screening

After a participant was enrolled in the study and prior to the index PTCS procedure, pertinent medical history and any relevant pre-procedure imaging was assessed. Data on any prior percutaneous pancreaticobiliary ductal access procedure(s) including but not limited to number of catheter exchanges, diameter of catheters and length of time between initial percutaneous procedure and final tract maturation, were collected.

Index procedure

Procedure detail was obtained from medical records or recorded, including but not limited to description of procedures conducted and any additional procedures required. The reason for adding use of the cholangioscope to the radiologic procedure was documented. Cholangioscopy images were collected to create an atlas that illustrates utility of PTCS procedures in study cases. In addition, an operator user acceptance and satisfaction rating of the study device compared with reusable scopes based on ability to complete the procedure was recorded relating to study device design attributes. Data on all accessory devices used with the cholangioscope were also collected.

Thirty-day follow-up after the index procedure

After the index procedure, participant course and complications (if applicable) were recorded and evaluated for relatedness to the PTCS procedure by the treating physician. Any reinterventions required for participant management associated with the clinical indication for the index procedure were identified in three follow-up reviews of the electronic medical record/charts: 24 to 72 hours, 7 days ± 2 days, and 30 days ± 3 days after the index PTCS procedure.

Primary efficacy endpoint

The primary efficacy endpoint was achievement of the clinical intent (e.g., stone removal, stricture management) of the index PTCS procedure within 30 days (± 3 days) after the procedure. The number of PTCS procedures required to achieve the clinical intent by the end of follow-up was also evaluated.

Secondary endpoints

Secondary endpoints included: 1) technical success, defined as the ability to advance the cholangioscope catheter to the target lesion or stone(s) and visualize the target; 2) procedure time, defined as the time between first insertion and last removal of the cholangioscope catheter during the index PTCS; 3) endoscopist rating of each of the following attributes when using the cholangioscope system compared with marketed reusable scopes: ability to complete the procedure, retroflex, selectively advance into targeted ducts, obtain targeted biopsies, grasp stones, guide lithotripsy, suction, irrigate, and advance accessories through scope channel; and image quality; and 4) serious AEs (SAEs) related to the study device, accessory devices used through the working channel of the cholangioscope or the cholangioscopy portion of the PTCS procedure(s).

Statistical analysis

Descriptive statistics included the mean, standard deviation (SD), and range for age, tabulated rates of study PTCS procedure completion, and AEs, and median ratings for overall satisfaction, PTCS maneuvers and performance. Statistical analyses were performed using SAS 9.4 software (SAS Institute Inc., Cary, North Carolina, United States).

Results

Baseline patient characteristics

The cohort had a mean age of 64.7 ± 15.9 years (range 20.0–92.0) and included 30 men (60.0%) (► **Table 2**). Thirty-two patients had a history of prior surgeries, most commonly cholecystectomy (22.0%, 11/50), Roux-en-Y gastric bypass (16.0%, 8/50), or a Billroth II procedure (16.0%, 8/50). One patient had received a liver transplant and one had a past pancreaticoduodenectomy.

Index procedure characteristics

The most common indication for the study procedure was biliary stone management (58.0%, 29/50), followed by (one or more of the following in each patient): biliary stricture management (26.0%, 13/50), diagnosis of indeterminate biliary stricture with tissue acquisition (18%, 9/50), and gallstone management (16.0%, 8/50). Additional specified indications included diagnosis of indeterminate biliary stricture without tissue acquisition (4.0%, 2/50), cholangitis (4.0%, 2/50), drainage of hepatic fluid collection (2.0%, 1/50), gallbladder stricture management (2.0%, 1/50), and diagnosis of indeterminate gallbladder stricture without biopsy (2.0%, 1/50).

The reasons reported for a percutaneous approach were (one or more of the following in each patient): ERCP anticipated

► **Table 2** Baseline characteristics of patients (N = 50 patients).

Characteristic	Mean ± SD (n) (range) or % (n/N)
Age	64.7 ± 15.9 (28.0–92.0)
Male	60.0% (30/50)
Previous surgeries (one or more per patient)	
▪ No previous surgeries	36.0% (18/50)
▪ Cholecystectomy	22.0% (11/50)
▪ Billroth II	16.0% (8/50)
▪ Roux-en-Y gastric bypass	16.0% (8/50)
▪ Total gastrectomy	4.0% (2/50)
▪ Liver transplant	2.0% (1/50)
▪ Pancreaticoduodenectomy (Whipple)	2.0% (1/50)
▪ Other surgery	28.0% (14/50)
Prior cholecystostomy tube	30.0% (15/50)
SD, standard deviation.	

to be technically challenging or impossible (38.0%, 19/50), previous unsuccessful ERCP (34.0%, 17/50), prior cholecystostomy tube (30.0%, 15/50), to identify a source of hemobilia (2.0%, 1/50), or to minimize risk of infection (2.0%, 1/50).

All 48 technically successful baseline PTCS procedures were performed in an inpatient setting. Thirty of the PTCS procedures (62.5% of 48) were performed by an interventional radiologist, and 18 (37.5% of 48) were performed by a gastroenterologist/endoscopist. A mean of 2.5 ± 3.8 drains (range 1.0–20.0) were placed per patient, most commonly on the right side (82.8%, 77/93 drains placed).

At the index procedure, the most common cholangioscope maneuvers were (one or more of the following in each patient): visualization of a biliary stricture or lesion (58.0%, 29/50), biopsy of biliary stricture or lesion (26.0%, 13/50), clearance of biliary stones/sludge with (26.0%, 13/50) or without (16.0%, 8/50) lithotripsy, selected biliary cannulation (14.0%, 7/50), or clearance of gallstones/sludge without lithotripsy (12.0%, 6/50). These and other maneuvers are listed in ► **Table 3**.

Primary efficacy endpoint: achievement of clinical intent of index PTCS procedure

Forty-four patients (88.0%) achieved the clinical intent by 30 days after the index PTCS, with one procedure required to achieve the clinical intent until the end of follow-up in all cases. For example, ► **Fig. 2** and ► **Video 1** show common bile duct stone clearance using the cholangioscope and EHL in altered anatomy.

► **Table 3** Cholangioscope maneuvers performed at index PTCS procedure (N = 50 patients).

Cholangioscope maneuver	% (n/N)
Visualization of region of interest in biliary stricture or lesion	58.0% (29/50)
Biopsy of biliary stricture or lesion	26.0% (13/50)
Clearance of biliary stone(s)/sludge, with lithotripsy: mechanical, electrohydraulic or laser	26.0% (13/50)
Clearance of biliary stone(s)/sludge, without lithotripsy	16.0% (8/50)
Selective cannulation of a biliary duct	14.0% (7/50)
Clearance of gallstone(s)/sludge, without lithotripsy	12.0% (6/50)
Removal of foreign body in the bile duct	8.0% (4/50)
Advancement of guidewire into the duodenum/jejunum for rendezvous procedures	6.0% (3/50)
Visualization of region of interest in gallbladder stricture or lesion	4.0% (2/50)
Establishing bile duct continuity after ductal injury	4.0% (2/50)
Clearance of gallstone(s)/sludge, with lithotripsy: mechanical, electrohydraulic or laser	2.0% (1/50)
Clearance of occluded biliary stent	2.0% (1/50)
PTCS maneuvers-other	2.0% (1/50)
PTCS, percutaneous transhepatic cholangioscopy.	

Secondary endpoints

Technical success and procedure time

Technical success was achieved in 48 patients (96.0%), with a mean procedure time of 37.6 minutes (SD, 25.1; range 5.0–125.0). Of the remaining two patients with technical failure, one was a 69-year-old man with an indeterminate biliary stricture in whom the index procedure failed because the target could not be visualized. This patient later had surgery. The second was a 46-year-old woman with post-cholecystectomy biliary stones in whom the initial procedure failed when the catheter could not be advanced to the target and the target could not be visualized. She subsequently had balloon dilation followed by laser lithotripsy through the SpyGlass Discover working channel.

Endoscopist ratings of device attributes

The mean endoscopist rating of overall ability of the cholangioscope to complete the procedure as indicated was 9.2 (SD, 1.6; range 1.0–10.0), including 46 scores (92.0%) in the 8 to 10 range (► **Fig. 3**). For specific maneuvers, mean ratings ranged from 8.3 (81.8% of scores 8 to 10) for suction ability and 8.3 (66.0% of scores 8 to 10) for image quality to 9.5 (100% of scores 8 to 10) for ability to obtain targeted biopsies.



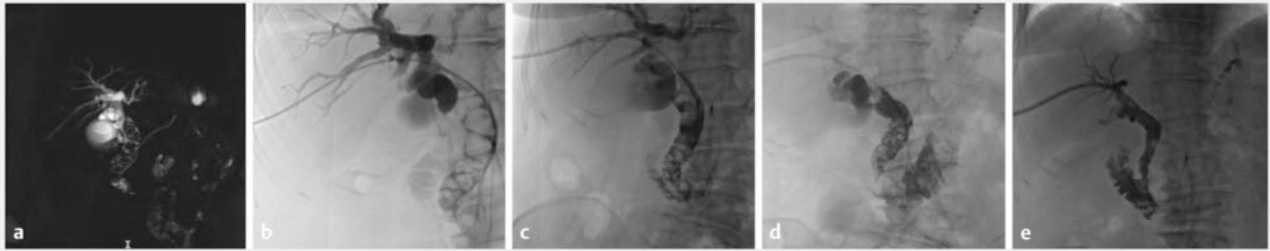

► **Fig. 2** Successful biliary stone clearance. A 73-year-old patient with previous surgical status of mini bypass presented with cholestasis. MRCP disclosed an enlarged common bile duct filled with more than 10 supracentimetric polyhedral stones. **a** An endoscopic retrograde approach was excluded after endoscopic control of the anatomy using a pediatric colonoscope. An EDGE approach was not feasible because of gastric resection as the patient's previous surgical status. **b** Percutaneous access was obtained by the gastroenterology team under fluoroscopic guidance, with internal-external drain placement. **c, d**, ► **Video 1** One week later, lithotripsy with electrohydraulic lithotripsy was performed using the cholangioscope through the percutaneous tract, with a total of five fragmentation sessions. **e** The drain was kept in place until cholecystectomy, with some stone fragments needing to be extracted after the surgery, and the drain was removed thereafter, with excellent clinical resolutions.

► **VIDEO**



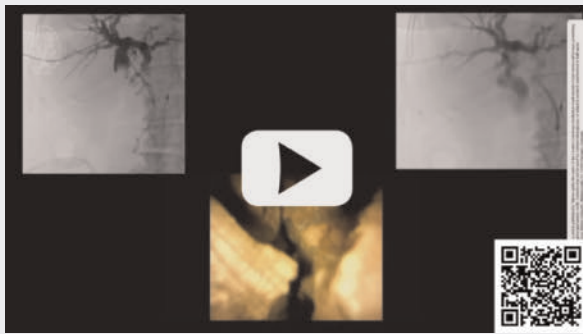

► **Video 1** Common bile duct stone clearance using the cholangioscope and electrohydraulic lithotripsy.

Procedures in patients with prior cholecystostomy tubes

Fifteen patients (30.0%) reported a prior cholecystostomy tube at baseline. The reasons for cholangioscopy in these patients were (one or more of the following in each patient): visualization-guided clearance of biliary stones or gallstones (11), to aid in visualization of the region of interest in a biliary stricture or lesion (3), to aid in visualization of a foreign body (1), or to help identify the source of hemobilia during stone clearance (1). In all patients who had a preexisting cholecystostomy tube, the tube tract was utilized for cholangioscopy access. To facilitate percutaneous cholangioscopy, the existing tube was removed over a wire. A second safety wire was then placed to ensure secure access, over which a 12 F sheath was inserted into the gallbladder. Larger access sheaths were then utilized as needed for removal of larger stones. If access to the common bile duct was required, a guidewire was advanced down the cystic duct and into the common bile duct and the small bowel. Once wire access was established, the 12 F sheath could be advanced into the common bile duct, through which percuta-

neous cholangioscopy could be performed. All of these procedures were technically successful.

Adverse events related to cholangioscope or PTCS

One patient had one SAE related to the cholangioscope or PTCS index procedure (► **Table 4**). The patient was an 85-year-old man scheduled for PTCS for biliary stone management. He had successful visualization and biopsy of a biliary stricture, clearance of biliary stones with lithotripsy, and removal of a foreign body from the bile duct. This patient experienced severe aspiration during the index procedure and died 12 days later. Two other SAEs were observed during the follow-up of another patient, and classified as possibly related to the procedure, although very unlikely. This patient was a 57-year-old woman who had diagnostic PTCS including biopsies of an indeterminate biliary stricture. She had a portal vein embolization the day after, then she developed hemobilia the day after the embolization (and 2 days after the index procedure), which was managed conservatively and resolved 6 days later. She also developed sepsis due to presence of a perihepatic collection 14 days after the index procedure, but another procedure had been performed 5 days before, which replaced the previously dislodged biliary drainage.

Three other patients had nonserious AEs related to the device or index procedure. The first was a 69-year-old woman with prior cholangitis who received prophylactic piperacillin/tazobactam before PTCS for biliary drainage during EHL for gallstone removal. When she developed cholangitis on post-procedure day 1, her antibiotic was switched to imipenem and the cholangitis resolved on post-procedure day 5. The second patient was a 78-year-old male with duodenal stenosis who had PTCS during EHL for biliary stones without antibiotic prophylaxis as planned, developed cholangitis on post-procedure day 1, and was treated with piperacillin/tazobactam with resolution on post-procedure day 6. The third patient was a 78-year-old woman with a narrow and angulated post-cholecystectomy common bile duct stricture and upstream multiple bile duct stones. Via the percutaneous route, she had a balloon dilation



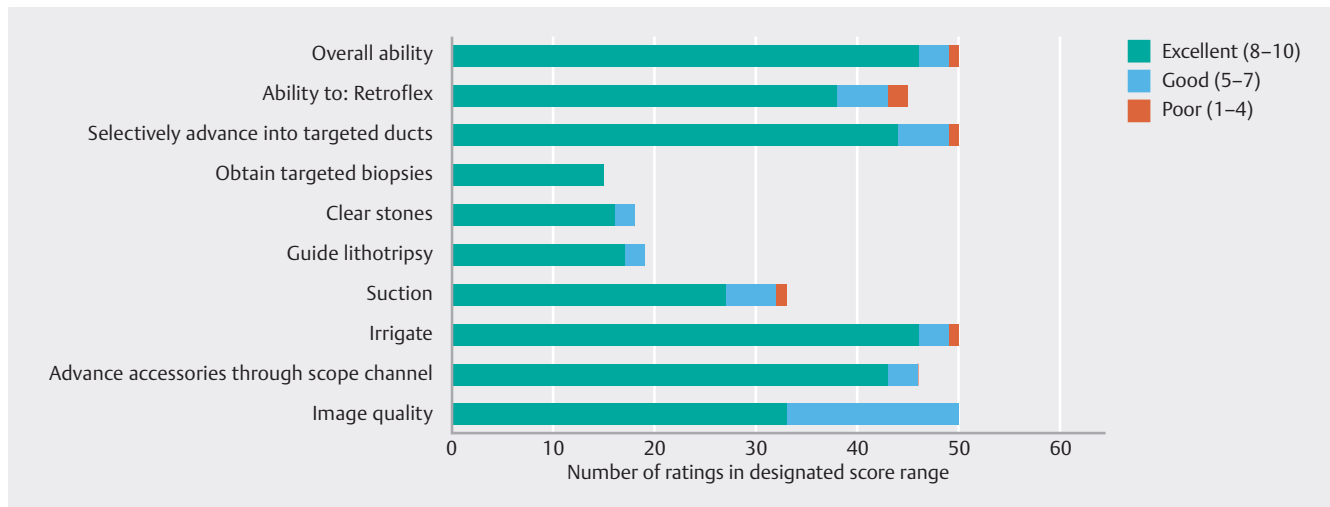

► **Fig. 3** Ratings of specific cholangioscope attributes or features.

► **Table 4** Serious adverse events related to the cholangioscope or PTCS procedure (N = 50 cases).

	Number of SAEs	Percent of patients (n/N)
Any serious adverse event	3	4.0% (2/50)
Fatal aspiration	1	2.0% (1/50)
Sepsis due to cholangitis	1	2.0% (1/50)
Hemobilia	1	2.0% (1/50)

PTCS, percutaneous transhepatic cholangioscopy.

and stone extraction by laser lithotripsy of stones at the index procedure. She was reported to have bacterial angiocholitis on post-procedure day 1, was treated with meropenem, and received repeat PTCS and drainage with resolution on post-procedure day 13. During study monitoring, the treating physicians for these patients reported that the AEs were nonserious because they did not cause a new hospitalization or prolonged hospitalization.

Discussion

In this case series of 50 patients, 88% achieved the planned clinical intent within 30 days after one PTCS procedure. One patient (2%) experienced a related SAE, which had a fatal outcome. Endoscopists reported high ratings for the functional ability of the cholangioscope.

Although PTCS is performed much less commonly than ERCP, it offers important advantages for some indications. For example, endoscopic visualization is considered the most accurate tool currently available to distinguish benign from malignant pancreatobiliary strictures [10]. Tamada et al. and Sato et al. documented the value of PTCS for mapping biopsies to determine longitudinal cancer extension along the bile duct [7,

14]. Tamada mentions that collection of multiple biopsies from the circumference of the margin of the stenotic area can only be accomplished under direct vision using PTCS, whereas transpapillary or transhepatic fluoroscopically guided bile duct biopsies are inadequate for this purpose [7]. PTCS is a useful alternative therapy for intrahepatic stones and can be used as the primary treatment modality when a partial hepatectomy is not indicated, with recognition that severe biliary stricture or advanced biliary cirrhosis increases risk of stone recurrence [5]. It can also be used for percutaneous stone removal in patients who are not candidates for laparoscopic cholecystectomy [15].

The current exploratory study is informative regarding indications endoscopists select for PTCS and procedure outcomes for those indications. PTCS is notable because of the baseline severity of illness of the PTCS patient population. For example, a retrospective study examined PTCS efficacy and safety outcomes in 13 patients with a prior Roux-en-Y reconstruction who presented with abdominal pain (5), fever (6), jaundice and fever (1), or septic shock (1) [3]. Eight patients with bile duct stones in a single intrahepatic duct or in the common bile duct had successful stone removal; however, the authors acknowledged that complete stone removal with PTCS would be difficult in cases of bile duct stones along multiple intrahepatic bile ducts. The remaining five patients had a biliary stricture, with SpyBite biopsies confirming cholangiocarcinoma (2) or recurrent cholangiocarcinoma (3) [3]. Another small case series described four patients with biliary strictures in whom conventional ERCP was not possible and percutaneous brushings were either nondiagnostic or unsatisfactory; using PTCS visualization and biopsy, a diagnosis was achieved in all of these patients without complications [16]. These studies show that PTCS with biopsy can be influential in a patient population that is small but challenging, in some of whom conventional biliary access with ERCP failed.

PTCS is one of several endoscopic techniques that may be considered after failed ERCP in select patient populations. Of note, balloon enteroscopy-assisted ERCP has a known safety

profile that supports its use in cases of altered anatomy [17], but notably, it is associated with a lower success rate than other advanced techniques. EUS-guided (via hepaticogastrostomy or gastrogastric in case of Roux-en-Y gastric bypass) access has been developed in expert centers with good quality results, despite the potential high complication rates [18, 19, 20]. All these alternative techniques do not completely replace PTC access, which is a complementary technique today, when faced with scenarios for which it is the best option to easily and safely deliver the desired therapy/diagnosis. The choice between the different modalities is a case-by-case discussion based on indication, anatomy, and intervention purpose.

Our study had strengths and limitations. This was an early case series of percutaneous cholangioscopy, including data from 50 patients followed for 30 days. Consecutive patient recruitment was not possible because study participation depended on the availability of adequate endoscopic and imaging expertise. For this reason, the study population and their results may not be typical of all patients receiving PTCS. Regarding limitations, PTCS-guided biopsy was performed at endoscopist discretion; therefore, histopathology data are incomplete and we could not accurately estimate the diagnostic accuracy of PTCS.

Conclusions

In conclusion, for selected patients in whom ERCP has failed or retrograde access is impossible, PTCS treatment was associated with high clinical intent and excellent technical success rates in academic medical centers. Although the related SAE rate was low, one fatal periprocedural aspiration event occurred. PTCS offers an important clinical management option for selected patients with altered anatomy or in whom ERCP has failed, and it should be reserved for highly trained endoscopists at centers with adequate procedure volume.

Data sharing

The data, analytic methods, and study materials for this study may be made available to other researchers in accordance with the Boston Scientific Data Sharing Policy (<http://www.boston-scientific.com/en-US/data-sharing-requests.html>).

Acknowledgement

Funding was provided by Boston Scientific Corporation, Marlborough, Massachusetts. The authors from Fondazione Policlinico Universitario Agostino Gemelli IRCCS thank Fondazione Roma for the invaluable support for scientific research - FR-CE-MAD21-25 and the Italian Ministry of Health RC 2023. The authors also acknowledge Boston Scientific employee Margaret Gourlay, MD, MPH, for assistance in preparation of the manuscript.

Conflict of Interest

Ivo Boskoski: Consultant for Apollo Endosurgery, Boston Scientific, Cook Medical, Nitinotes, Erbe Elektromedizin, Pentax Medical, Fractyl Health, and Lecturer for Microteach. Torsten Beyna: (Competing interests relevant to this publication) paid consultancy for Olympus, Boston Scientific, Microtech Endoscopy. James Lau: Consultant for Boston Scientific. Arnaud Lemmers: Research grants from Boston Scientific and Medtronic Mehran Fotoohi: No disclosures. Mohan Ramchandani: No disclosures. Valerio Pontecorvi: No disclosures. Joyce A. Peetermans: Full-time employee of Boston Scientific. Eran Shlomovitz: Consultant for Boston Scientific.

Funding Information

Boston Scientific Corporation <http://dx.doi.org/10.13039/100008497> N/A

Clinical trial

ClinicalTrials.gov (<http://www.clinicaltrials.gov/>)
Registration number (trial ID): NCT04580940
Type of Study: Prospective, multicenter, multinational case series

References

- [1] Ahmed O, Mathevosian S, Arslan B. Biliary interventions: Tools and techniques of the trade, access, cholangiography, biopsy, cholangioscopy, cholangioplasty, stenting, stone extraction, and brachytherapy. *Semin Intervent Radiol* 2016; 33: 283–290 doi:10.1055/s-0036-1592327
- [2] Caglar E, Atasoy D, Tozlu M et al. Experience of the endoscopists matters in endoscopic retrograde cholangiopancreatography in Billroth II gastrectomy patients. *Clin Endosc* 2020; 53: 82–89 doi:10.5946/ce.2019.073
- [3] Chon HK, Choi KH, Seo SH et al. Efficacy and safety of percutaneous transhepatic cholangioscopy with the Spyglass DS direct visualization system in patients with surgically altered anatomy: A pilot study. *Gut Liver* 2022; 16: 111–117
- [4] Gerges C, Vazquez AG, Tringali A et al. Percutaneous transhepatic cholangioscopy using a single-operator cholangioscope (pSOC), a retrospective, observational, multicenter study. *Surg Endosc* 2021; 35: 6724–6730 doi:10.1007/s00464-020-08176-1
- [5] Lee SK, Seo DW, Myung SJ et al. Percutaneous transhepatic cholangioscopic treatment for hepatolithiasis: an evaluation of long-term results and risk factors for recurrence. *Gastrointest Endosc* 2001; 53: 318–323 doi:10.1016/s0016-5107(01)70405-1
- [6] Yeh YH, Huang MH, Yang JC et al. Percutaneous trans-hepatic cholangioscopy and lithotripsy in the treatment of intrahepatic stones: a study with 5 year follow-up. *Gastrointest Endosc* 1995; 42: 13–18
- [7] Tamada K, Kurihara K, Tomiyama T et al. How many biopsies should be performed during percutaneous transhepatic cholangioscopy to diagnose biliary tract cancer? *Gastrointest Endosc* 1999; 50: 653–658
- [8] Chigurupalli K, Vashistha A. Role of intraluminal brachytherapy as a palliative treatment modality in unresectable cholangiocarcinomas. *J Cancer Res Ther* 2021; 17: 10–12 doi:10.4103/jcrt.JCRT_836_19
- [9] ASGE Technical Committee. Komanduri S, Thosani N et al. Cholangiopancreatocopy. *Gastrointest Endosc* 2016; 84: 209–221

- [10] Parsi MA, Stevens T, Bhatt A et al. Digital, catheter-based single-operator cholangiopancreatoscopes: Can pancreatoscopy and cholangioscopy become routine procedures? *Gastroenterology* 2015; 149: 1689–1690 doi:10.1053/j.gastro.2015.07.070
- [11] US Food and Drug Administration. 510(k) number K200483: SpyGlass Discover Digital Catheter (May 21, 2020). Accessed June 21, 2024: https://www.accessdata.fda.gov/cdrh_docs/pdf20/K200483.pdf
- [12] Palermo M, Fendrich I, Ronchi A et al. Laparoscopic common bile duct exploration using a single-operator cholangioscope. *J Laparoendosc Adv Surg Tech A* 2020; 30: 989–992 doi:10.1089/lap.2020.0534
- [13] Neuhaus H, Beyna T. Percutaneous single-operator video cholangioscopy using a novel short disposable endoscope: first clinical case with treatment of a complex biliary stone and inaccessible papilla after Roux-en-Y reconstructive surgery. *VideoGIE* 2021; 6: 27–29 doi:10.1016/j.vgie.2020.08.015
- [14] Sato M, Inoue H, Ogawa S et al. Limitations of percutaneous transhepatic cholangioscopy for the diagnosis of the intramural extension of bile duct carcinoma. *Endoscopy* 1998; 30: 281–288 doi:10.1055/s-2007-1001255
- [15] Stirrat J, Patel NR, Stella SF et al. Safety and efficacy of percutaneous gallstone extraction in high-risk patients: An alternative to cholecystectomy or long-term drainage? *J Am Coll Surg* 2021; 232: 195–201 doi:10.1016/j.jamcollsurg.2020.09.019
- [16] Du L, D'Souza P, Thiesen A et al. Percutaneous transhepatic cholangioscopy for indeterminate biliary strictures using the SpyGlass system: a case series. *Endoscopy* 2015; 47: 1054–1056 doi:10.1055/s-0034-1392527
- [17] Mukai S, Itoi T, Sofuni A et al. EUS-guided antegrade intervention for benign biliary diseases in patients with surgically altered anatomy (with videos). *Gastrointest Endosc* 2019; 89: 399–407
- [18] Hayat U, Bakker C, Dirweesh A et al. EUS-guided versus percutaneous transhepatic cholangiography biliary drainage for obstructed distal malignant biliary strictures in patients who have failed endoscopic retrograde cholangiopancreatography: A systematic review and meta-analysis. *Endosc Ultrasound* 2022; 11: 4–16
- [19] Khashab MA, Valeshabad AK, Afghani E et al. A comparative evaluation of EUS-guided biliary drainage and percutaneous drainage in patients with distal malignant biliary obstruction and failed ERCP. *Dig Dis Sci* 2015; 60: 557–565
- [20] Sharaiha RZ, Khan MA, Kamal F et al. Efficacy and safety of EUS-guided biliary drainage in comparison with percutaneous biliary drainage when ERCP fails: a systematic review and meta-analysis. *Gastrointest Endosc* 2017; 85: 904–914