Pharyngoesophageal perforation during introduction of an echoendoscope treated with a fully covered self-expandable metal stent



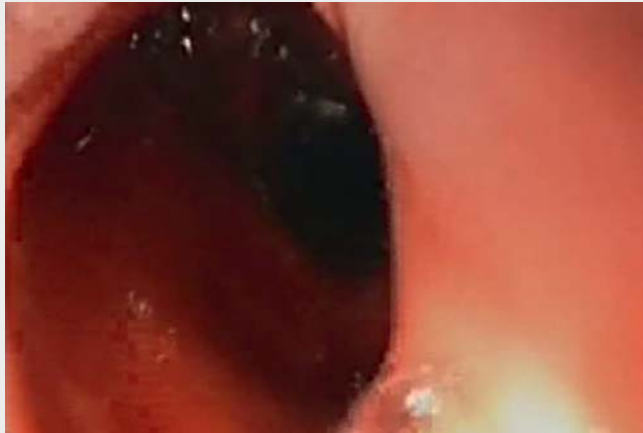

▶ **Video 1** Iatrogenic pharyngoesophageal perforation treated with a fully covered self-expandable metal stent and orotracheal intubation.



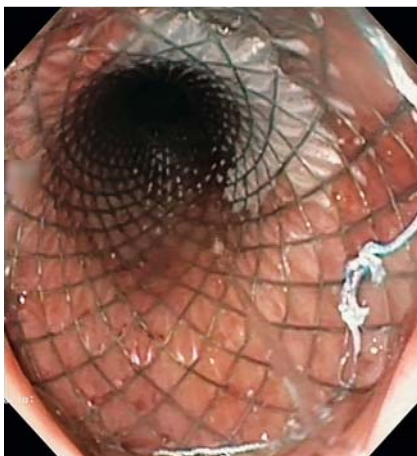

▶ **Fig. 1** A fully covered self-expandable metal stent was placed at the site of the pharyngoesophageal perforation.

A 69-year-old woman with a history of renal transplantation was investigated for biliary duct dilation. She was receiving treatment with prednisone and tacrolimus.

Echoendoscopy was performed with a radial scope (Olympus GF-UE160) with the patient under conscious sedation.

During introduction of the endoscope, perforation was observed in the pharyngoesophageal area. The decision was made to place a fully covered self-expandable metal stent (23×12 mm; Wallflex, Boston Scientific), completely covering the defect in the oropharynx (▶ **Fig. 1**). The patient was intubated first to avoid the discomfort caused by the stent, and was then moved to the resuscitation unit. The stent was removed 5 days later with apparent resolution of the perforation. Computed tomography (CT) and a barium esophagogram confirmed resolution of the defect (▶ **Fig. 2**; ▶ **Fig. 3**). A small fluid collection at the mediastinum without air bubbles, shown on CT (▶ **Fig. 2**), was treated conservatively with antibiotics (▶ **Video 1**). The patient recovered completely with no symptoms of dysphagia.

Iatrogenic oropharyngeal perforation is a rare complication of echoendoscopy, occurring in 0.03% of explorations [1, 2]. The rate is probably higher with echoendoscopes and duodenoscopes because of their rigidity and lateral or oblique viewing. In the oropharynx, it is not possi-



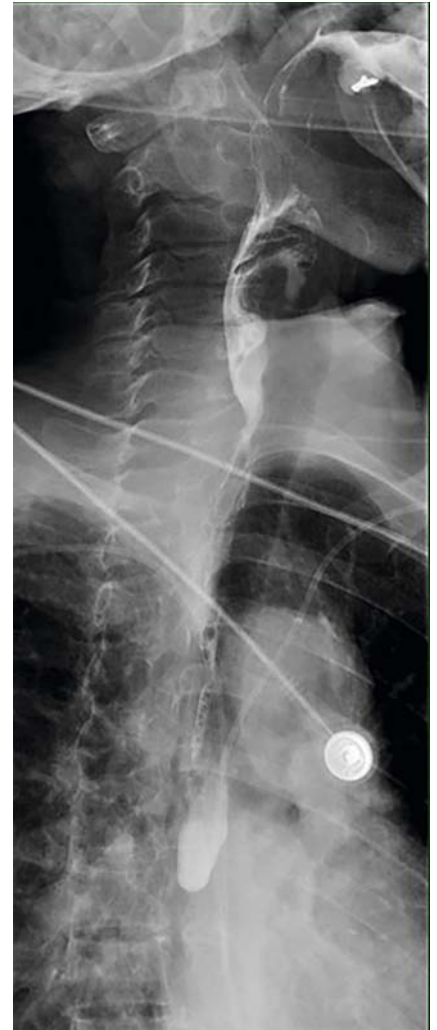

▶ **Fig. 2** A barium esophagogram showed no perforation after stent retrieval.



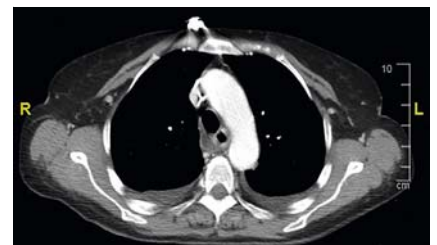

▶ **Fig. 3** Computed tomography showed a small collection at the mediastinum, with no air bubbles.


ble to close a perforation with either normal or over-the-scope clips. Other cases have been published in which resolution of the defect in 3 days was reported [3, 4], but because our patient was being treated with prednisone, we preferred to delay removal of the stent.

Endoscopy_UCTN_Code_CPL_1AL_2AG

Competing interests

The authors declare that they have no conflict of interest.

The authors

Ignacio Couto-Worner¹ , **Germán Charquero-Martínez**², **José Souto-Ruzo**¹, **Emilio Estévez-Prieto**¹, **Benito González-Conde**¹, **Pedro Alonso-Aguirre**¹

- 1 Complejo Hospitalario Universitario de A Coruña, A Coruña, Spain
- 2 Hospital Pasteur, Montevideo, Uruguay

Corresponding author

Ignacio Couto-Worner, MD
 CHU A Coruña. As Xubias, 84. 15006,
 A Coruña, Spain
 ignacio.couto.worner@sergas.es

References

- [1] Das A, Sivak MV Jr, Chak A. Cervical esophageal perforation during EUS: a national survey. *Gastrointest Endosc* 2001; 53: 599–602
- [2] Eloubeidi MA, Tamhane A, Lopes TL et al. Cervical esophageal perforations at the time of endoscopic ultrasound: a prospective evaluation of frequency, outcomes, and patient management. *Am J Gastroenterol* 2009; 104: 53–56
- [3] Kumbhari V, Azola AA, Tieu AH et al. Iatrogenic pharyngoesophageal perforations treated with fully covered self-expandable metallic stents (with video). *Surg Endosc* 2015; 29: 987–991
- [4] Mosquera-Klinger G, Torres Rincon R. Iatrogenic pharyngoesophageal perforations treated with fully covered self-expandable metal stents: Case report. *Gastroenterol Hepatol* 2019; 42: 429–430

Bibliography

Endoscopy 2021; 53: E431–E432
DOI 10.1055/a-1328-2330
ISSN 0013-726X
published online 27.1.2021
 © 2021. Thieme. All rights reserved.
 Georg Thieme Verlag KG, Rüdigerstraße 14,
 70469 Stuttgart, Germany

ENDOSCOPY E-VIDEOS

<https://eref.thieme.de/e-videos>



Endoscopy E-Videos is a free access online section, reporting on interesting cases and new

techniques in gastroenterological endoscopy. All papers include a high quality video and all contributions are freely accessible online.

This section has its own submission website at <https://mc.manuscriptcentral.com/e-videos>