## A novel technique in the management of refractory variceal bleeding

Acute esophageal variceal bleeding is a complication with high morbidity and mortality, causing 70% of upper gastrointestinal bleeding in patients with liver disease [1]. The first-line treatment of bleeding combines the use of vasoactive drug therapy, endoscopic band ligation, and prophylactic antibiotic administration, following initial hemodynamic resuscitation efforts [2]. Around 10%–20% of cases are refractory to conventional therapy, necessitating alternative therapies for hemorrhagic control [1]. Among the rescue therapies for variceal hemorrhage are the traditional use of balloon tamponade and transjugular intrahepatic portosystemic shunt (TIPS). The current use of a self-expanding metal stent (SEMS) has also been utilized as a new option for refractory bleeding [3].

We describe the case of a 52-year-old man with cirrhosis secondary to primary biliary cholangitis, who was admitted because of an episode of upper gastrointestinal hemorrhage 5 days after an elective variceal ligation session (► **Video 1**). On endoscopic evaluation, massive bleeding was diagnosed (► **Fig. 1 a**) and a Sengstaken–Blakemore balloon was placed. At review 12 hours later, a further endoscopy was performed for bal-



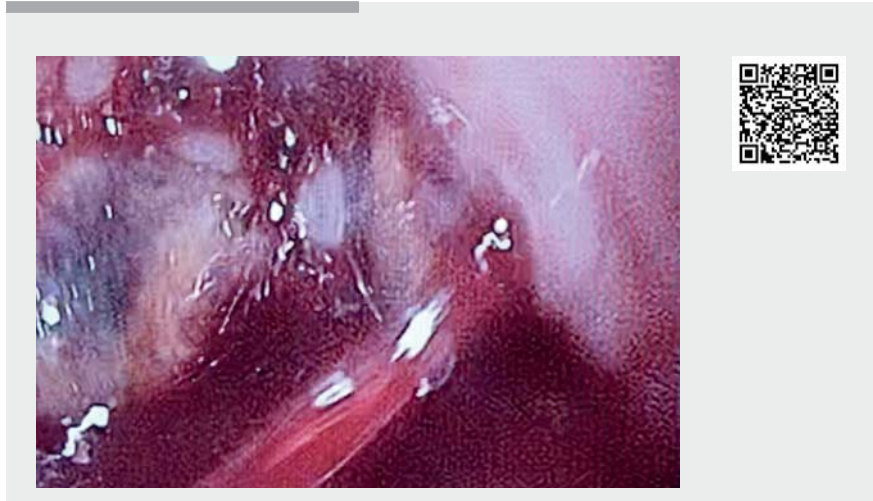

► **Video 1** Video showing a patient with extensive bleeding after elective ligation of esophageal varices, who underwent placement of a Sengstaken–Blakemore balloon to control bleeding. After removal of the balloon, the patient continued to have active bleeding and we chose to use a self-expanding metal stent (SX-ELLA Danis) to stop the bleeding. After 5 days of this stent being in place, the patient underwent transjugular intrahepatic portosystemic shunt (TIPS) with no further evidence of bleeding. After 10 days of hospitalization, the patient died because of kidney damage.

loon removal. During balloon removal, active bleeding was observed (► **Fig. 1 b**) and a covered esophageal SEMS (SX-ELLA Danis, Czech Republic) was placed. After stent placement, successful hemostasis was achieved (► **Fig. 1 c**). After 5 days of

stent placement, the patient underwent TIPS (► **Fig. 2**), and no new episodes of bleeding were observed (► **Fig. 3**). With a substantial patient population who fail to respond to conventional medical therapy and band ligation, a variety of



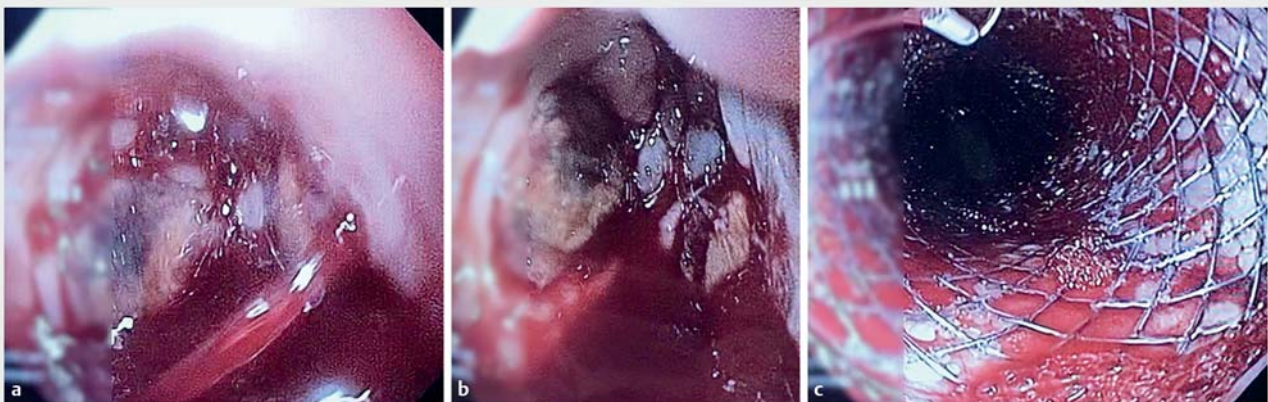

► **Fig. 1** Endoscopic views showing: **a** massive variceal bleeding in the esophagus; **b** active bleeding after removal of the Sengstaken–Blakemore balloon; **c** no further evidence of bleeding after use of a self-expanding covered esophageal metal stent.



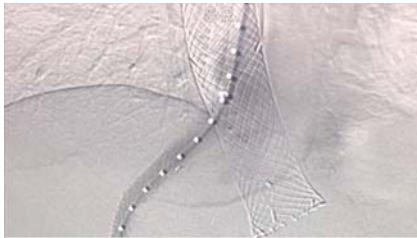

► **Fig. 2** Radiographic image showing the transjugular intrahepatic portosystemic shunt and the previously placed esophageal stent.



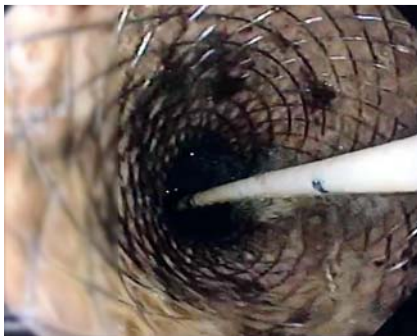

► **Fig. 3** Endoscopic evaluation 5 days after stent placement showing no evidence of bleeding.

potential alternative therapies have been established. The stent used in our patient is specifically produced for controlling variceal bleeding and has a mean withdrawal time of 14 days. On this occasion, after 10 days of hospitalization, our patient died of kidney injury with the stent in place. The technical success rate of deploying this stent in patients with acute variceal bleeding is 96.7% [4], and it should be considered for use in patients with refractory bleeding. Stent placement is relatively safe with fewer complications than balloon tamponade, with both suitable as bridging therapy [5].

Endoscopy\_UCTN\_Code\_TTT\_1AO\_2AD

## Competing interests

E. de Moura is a consultant for Boston Scientific and Olympus.

## The authors

**Gustavo Oliveira Luz, Sérgio Eiji Matuguma, Antonio Coutinho Madruga Neto, Igor Braga Ribeiro, Fernanda Dal Bello, Diogo Turiani Hourneaux de Moura, Eduardo Guimarães Hourneaux de Moura**

Gastrointestinal Endoscopy Unit, Hospital das Clínicas da Faculdade de Medicina da Universidade de São Paulo, São Paulo, Brazil

## Corresponding author

**Eduardo Guimarães Hourneaux de Moura, MD, PhD**

Gastrointestinal Endoscopy Unit, University of São Paulo Medical School, Oscar Freire 2250 conj. 316, Bairro Cerqueira César, São Paulo, 05409-012, Brazil  
 eduardoghdemoura@gmail.com

## References

- [1] Escorsell À, Pavel O, Cárdenas A et al. Esophageal balloon tamponade versus esophageal stent in controlling acute refractory variceal bleeding: A multicenter randomized, controlled trial. *Hepatology* 2016; 63: 1957–1967
- [2] Ribeiro IB, Rezende DT, Madruga Neto AC et al. Endoscopic dual therapy for giant peptic ulcer hemorrhage. *Endoscopy* 2018; 50: E316–E317
- [3] Lôbo MRA, Chaves DM, de Moura DTH et al. Safety and efficacy of EUS-guided coil plus cyanoacrylate versus conventional cyanoacrylate technique in the treatment of gastric varices: a randomized controlled trial. *Arq Gastroenterol* 2019. doi:10.1590/S0004-2803.201900000-08
- [4] Shao X-D, Qi X-S, Guo X-Z. Esophageal stent for refractory variceal bleeding: a systemic review and meta-analysis. *Biomed Res Int* 2016; 2016: 4054513

- [5] Maiwall R, Jamwal KD, Bhardwaj A et al. SX-Ella Stent Danis effectively controls refractory variceal bleed in patients with acute-on-chronic liver failure. *Dig Dis Sci* 2018; 63: 493–501

## Bibliography

DOI <https://doi.org/10.1055/a-1027-6241>  
 Published online: 15.11.2019  
*Endoscopy* 2020; 52: 310–311  
 © Georg Thieme Verlag KG  
 Stuttgart · New York  
 ISSN 0013-726X

## ENDOSCOPY E-VIDEOS

<https://eref.thieme.de/e-videos>



*Endoscopy E-Videos* is a free access online section, reporting on interesting cases and new

techniques in gastroenterological endoscopy. All papers include a high quality video and all contributions are freely accessible online.

This section has its own submission website at

<https://mc.manuscriptcentral.com/e-videos>