## Underwater endoscopic mucosal resection of residual duodenal tumor

A 51-year-old man underwent screening esophagogastroduodenoscopy (EGD) and was found to have a 15-mm duodenal adenoma opposite the ampulla of Vater. Endoscopic submucosal dissection (ESD) was attempted but was discontinued because of a perforation that was managed by clip closure. He was followed up periodically by EGD and a biopsy taken 2 years later revealed a possible adenocarcinoma. He was therefore referred to our hospital.

EGD revealed a superficial 20-mm elevated lesion (► **Fig. 1 a**). Conventional endoscopic mucosal resection (EMR) of the residual tumor with submucosal saline injection would have been difficult because of submucosal fibrosis. Furthermore, ESD for duodenal tumors carries a high risk of perforation [1], and performing ESD on residual lesions demands highly advanced skills. Underwater EMR (UEMR) was developed and described by Binmoeller et al. in 2012 [2]. We previously reported the usefulness of this technique for superficial non-ampullary duodenal adenomas [3]. As for colonic recurrent or residual lesions, UEMR is reportedly effective with a higher en bloc resection rate and lower recurrence rate than conventional EMR [4]. We therefore performed UEMR on this residual duodenal lesion.

We used a pediatric colonoscope (EVIS PCF-H290TI; Olympus Medical Systems, Tokyo, Japan) because it is preferable for duodenal lesions owing to its long length and wide down-angle. We evacuated air from the affected segment of lumen and infused water until the lumen was completely full (► **Fig. 1 b**), after which we performed hot snare polypectomy without submucosal injection using a Captivator (Boston Scientific, Tokyo, Japan). We resected the lesion en bloc in 4 minutes and completely closed the mucosal defect with clips (► **Fig. 1 c, d**; ► **Video 1**).

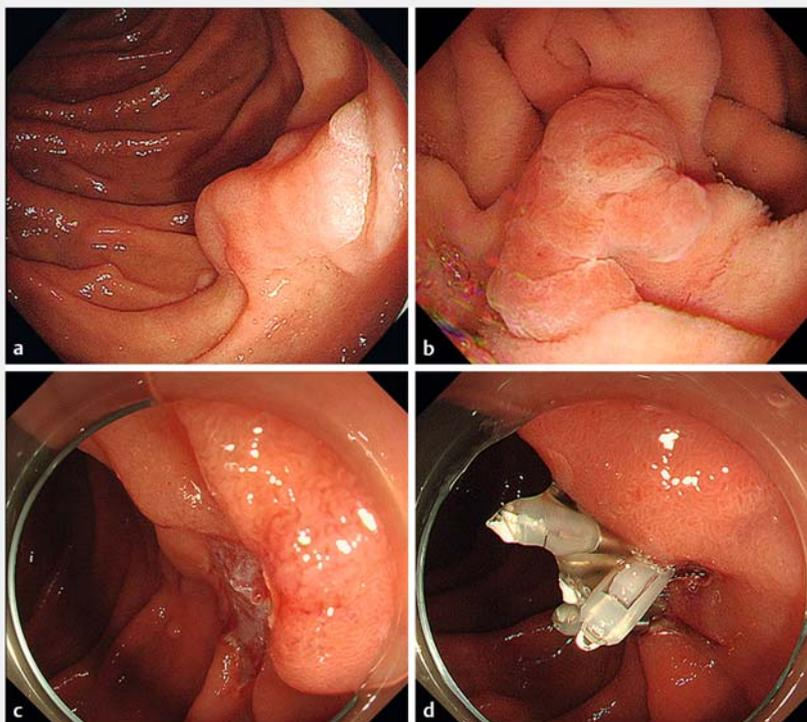

► **Fig. 1** Endoscopic images showing: **a** a tumor in the duodenum opposite the ampulla of Vater; **b** the polyp underwater; **c** the mucosal defect after underwater endoscopic mucosal resection had been performed, with a vessel visible in the defect; **d** complete closure of the defect using clips.



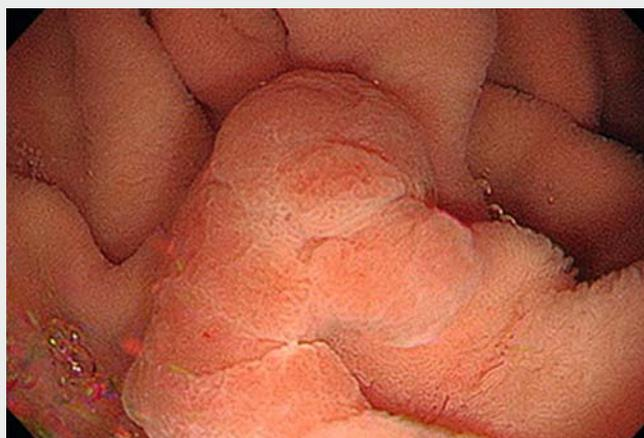

► **Video 1** Underwater endoscopic mucosal resection of residual duodenal tumor.





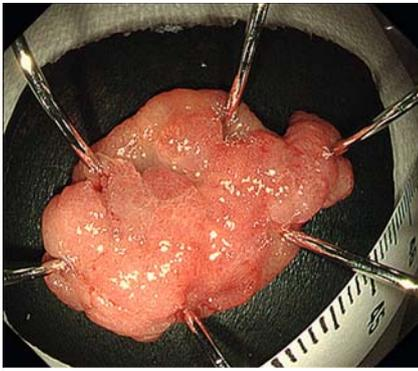

► **Fig. 2** Photograph of the resected en bloc specimen.

The patient commenced oral feeding on day 2 postoperatively and was discharged on day 5. Pathologically, the lesion was an intramucosal adenocarcinoma (► **Fig. 2**). Neither endoscopic nor histologic residue was observed at the follow-up EGD 2 months later.

Endoscopy\_UCTN\_Code\_TTT\_1AQ\_2AD

### Competing interests

None

### The authors

**Satoki Shichijo, Noriya Uedo, Yoji Takeuchi, Hiroyoshi Iwagami, Masayasu Ohmori, Shuntaro Inoue, Ryu Ishihara**

Department of Gastrointestinal Oncology, Osaka International Cancer Institute, Osaka, Japan

### Corresponding author

**Satoki Shichijo, MD, PhD**

Department of Gastrointestinal Oncology, Osaka International Cancer Institute, 3-1-69 Otemae, Cyuo-ku, Osaka 541-8567, Japan  
Fax: +81-6-69814067  
shichijyou-tky@umin.ac.jp

### References

- [1] Yahagi N, Kato M, Ochiai Y et al. Outcomes of endoscopic resection for superficial duodenal epithelial neoplasia. *Gastrointest Endosc* 2018; 88: 676–682
- [2] Binmoeller KF, Weilert F, Shah J et al. “Underwater” EMR without submucosal injection for large sessile colorectal polyps (with video). *Gastrointest Endosc* 2012; 75: 1086–1091
- [3] Yamasaki Y, Uedo N, Takeuchi Y et al. Underwater endoscopic mucosal resection for superficial nonampullary duodenal adenomas. *Endoscopy* 2018; 50: 154–158
- [4] Kim HG, Thosani N, Banerjee S et al. Underwater endoscopic mucosal resection for recurrences after previous piecemeal resection of colorectal polyps (with video). *Gastrointest Endosc* 2014; 80: 1094–1102

### Bibliography

DOI <https://doi.org/10.1055/a-0919-4357>

Published online: 4.6.2019

Endoscopy 2019; 51: E329–E330

© Georg Thieme Verlag KG

Stuttgart · New York

ISSN 0013-726X

### ENDOSCOPY E-VIDEOS

<https://eref.thieme.de/e-videos>



*Endoscopy E-Videos* is a free access online section, reporting on interesting cases and new

techniques in gastroenterological endoscopy. All papers include a high quality video and all contributions are freely accessible online.

This section has its own submission website at

<https://mc.manuscriptcentral.com/e-videos>